

Lincoln University Digital Thesis

Copyright Statement

The digital copy of this thesis is protected by the Copyright Act 1994 (New Zealand).

This thesis may be consulted by you, provided you comply with the provisions of the Act and the following conditions of use:

- you will use the copy only for the purposes of research or private study
- you will recognise the author's right to be identified as the author of the thesis and due acknowledgement will be made to the author where appropriate
- you will obtain the author's permission before publishing any material from the thesis.

Longitudinal *in vivo* monitoring of the neuropathology in ovine neuronal ceroid lipofuscinoses

A thesis
submitted in partial fulfilment
of the requirements for the Degree of
Doctor of Philosophy

at
Lincoln University
by
Katharina Natalie Russell

Lincoln University

2017

Abstract of a thesis submitted in partial fulfilment of the
requirements for the Degree of Doctor of Philosophy.

**Longitudinal *in vivo* monitoring of the neuropathology in ovine
neuronal ceroid lipofuscinoses**

by

Katharina Natalie Russell

Batten disease or neuronal ceroid lipofuscinoses (NCLs) is one of the most common reasons for childhood dementia, characterized by brain atrophy, blindness, mental decline and premature death. Although animal model neurological research is traditionally conducted using small rodents, large animal models are becoming more popular for several reasons. Longitudinal monitoring of disease progression and individual variations are essential in the development of translational medicine and whereas small rodents have relatively short life spans and different brain structures compared with humans, sheep provide an excellent model for long-term studies of diseases and their treatment. Three naturally occurring ovine models are currently being utilised to increase knowledge about different types of NCL and to aid in development of treatment strategies for translation to humans. These sheep models include a CLN5 Borderdale, a CLN6 South Hampshire and a CLN6 Merino model. This thesis contains investigations of techniques for longitudinal *in vivo* monitoring that can be correlated with the progression of neuropathological events in all three ovine NCL models, both in the natural progression of the diseases and in trials of potential therapeutic regimes.

Previous studies have described the neuropathological development of disease in the CLN5 Borderdale and the CLN6 South Hampshire models. In the present study similar investigations were conducted with the CLN6 Merino model, and the three ovine models compared. The general development of neuropathology in CLN6 Merino sheep follows that of the other two models. Common themes are neuronal loss from the cerebral cortex that proceeds in a regional pattern, with neuroinflammation, neurogenesis and ubiquitous accumulation of storage material within the cells. Immunohistochemistry indicated possible cross-regulation between the CLN5 and CLN6 proteins.

In vivo techniques are essential in the monitoring of progressive diseases such as the NCLs. Neuroimaging through computed tomography (CT) and magnetic resonance imaging (MRI) are

suitable tools to describe neuropathological changes without the need to sacrifice animals. Here, current techniques and protocols for CT scanning in ovine NCL research were reviewed and improved. The congruence of brain size and intracranial volume (ICV) in ovine NCL was established and techniques for the monitoring of brain size in therapeutic trials were validated and correlated with neuropathological changes. Furthermore, 3-dimensional reconstruction was used to monitor regionality of the cortical changes and this could be correlated with findings from *post* examination. CT based surgery planning was used to improve accuracy of intracerebroventricular gene therapy delivery and reduce duration of the surgical procedure.

Pilot studies on the use of MRI as a longitudinal *in vivo* monitoring modality in ovine NCL research were conducted and these indicated that MRI will yield enhanced detail compared with CT and that MRI measurements can be closely correlated with the neuropathological changes observed at *post mortem* examination. However, some specific technical issues were identified and will need to be addressed in the future. These include image quality, fit of templates and an important need to establish ovine-specific image acquisition protocols.

Blindness in ovine NCL results from atrophy of photoreceptor cells in the retina as well as changes in the central visual pathways. Treatment should aim not only to treat the atrophy of the brain, but also to prevent or halt the development of blindness. Previous trials have indicated the need for ocular delivery of therapy to achieve this. As for neurodegeneration, *in vivo* monitoring of retinal pathology is essential for the longitudinal assessment of treatment efficacy. Here, protocols were established for the use of repeated electroretinography (ERG) to monitor the development of blindness in the CLN5 Borderdale and the CLN6 South Hampshire models. The results show that ERG is an invaluable tool for monitoring the progression of retinal degeneration in ovine NCL. Furthermore, it was established that the course of development of retinal changes differs between the two ovine models that were investigated. The measurements enabled some degree of differentiation between the retinal and central components of the blindness in ovine NCL.

Finally, it was shown that the *in vivo* monitoring tools established throughout the studies described in this thesis are invaluable for the assessment of treatment efficacy in gene therapy trials for ovine NCL. The measures evaluated here were shown to correspond with other clinical measures of treatment efficacy, such as behavioural observations, maze-testing and neuropathology.

Key words: Neuronal ceroid lipofuscinosis, Batten disease, lysosomal storage disease, large animal models, sheep, neuroimaging, neurodegeneration, neuroinflammation, gene therapy, computed tomography, magnetic resonance imaging, electroretinography, *in vivo* monitoring.

DECLARATION

PRESENTATIONS FROM THIS THESIS

- Russell KN, Mitchell NL, Wellby MP, Melzer TR, Barrell GK & Palmer DN (2017). Longitudinal in vivo monitoring of disease progression and viral mediated gene therapy in ovine Batten disease. 21st ESGLD Workshop 14-17 September 2017, Ecully (Lyon), France. p 33.
- Russell KN, Mitchell NL, Barrell GK & Palmer DN (2017). Longitudinal monitoring of brain development in ovine NCL. Proceedings of the Scientific Meetings of the Health Research Society of Canterbury. p 130 (1459) 80.
- Russell KN, Mitchell NL, Wellby MP, Barrell GK & Palmer DN (2016). In vivo monitoring of viral mediated gene injection therapy in ovine Batten disease. Proceedings of the 34th International Australasian Winter Conference on Brain Research. p 48.
- Russell KN, Anderson NG & Palmer DN (2015). Improving longitudinal biomarkers of ovine Batten disease: Neuroimaging and ventricular enlargement in sheep. Proceedings of the 33rd International Australasian Winter Conference on Brain Research. p 74.

STATEMENT OF CANDIDATE CONTRIBUTION

The data presented in this thesis are original work of the author and do not incorporate material that has been submitted for another degree at any University, except where specifically stated. Nevertheless, as the work described in this thesis is part of the ovine NCL research project at Lincoln University and/or BARN (Batten Animal Research Network), there are collaborative aspects. Merino sheep brains and MRI data were supplied by Assoc. Prof Imke Tammen from the Sydney University, Sydney, AUS. MRI analysis was performed in close collaboration with Dr Tracy Melzer at the New Zealand Brain Research Institute and University of Otago, Christchurch, NZ. The gene therapy trials were led by Dr Nadia Mitchell, University of Otago, at Lincoln University. The data of behavioural observations were provided by Martin Wellby and Dr Nadia Mitchell.

ACKNOWLEDGEMENTS

First and foremost I would like to wholeheartedly thank my two supervisors, Professor David Palmer and Associate Professor Graham Barrell. Dave, thank you for taking me on in the first place, I imagine not many PhD positions are being offered in the staff club, and thank you for believing in me all the way through. Your wealth of knowledge and passion for this research is always been an inspiration. Thank you for a good mix of encouragement, friendship and critical comments every time I would try to go the easy way, I would not have gotten to this point without you. Graham, thank you for always being there, even if I had been slack at keeping you up to date with my work. Thank you for your critical eye and your trust in my abilities, and for teaching me surgeries, words I did not know before and how to be a better researcher.

Nadia (or Dr Nadia Mitchell to be precise), a million thanks to you for all the little things and all the big ones, for your friendship, for teaching me all the lab-stuff and for helping me with all sorts from trouble shooting my immunohistochemistry to chasing sheep. It has always been a pleasure and inspiration to work with you, and your encouragement has made this journey a lot more fun.

Martin Wellby, thank you so much for always being there with a good idea, advice or a helping hand, a lot of things would not be possible around this place if it was not for you.

Thank you to all the people at Lincoln University that have helped me throughout the years. Thanks to the staff at JML for looking after my sheep and for helping me with all the work that comes with them and thanks for the numerous people who have helped me with the CT scanning, ERG and image analysis. Also thanks to all the people in RFH that have been supportive and encouraging all the way through and always have supplied good tearoom banter.

I would like to thank all the collaborators and advisors I have collected outside of Lincoln University though the last four years. Dr Tracy Melzer, thank you for all your time and effort, for your enthusiasm when it comes to sneaking sheep into the MRI scanner on a Saturday afternoon and thank you for your help with all the MRI things I did not understand. Associate Professor Imke Tammen, thank you for hosting me in Sydney and for letting me take your brains and thank you for your friendship and advice, a big part of this thesis could not have happened without you. Dr Nigel Anderson, thank you for opening the doors into the radiology and med-tech world for me, a lot of good things have come from that already, and who knows what will happen next?

I am grateful for the support from the MARS bioimaging group, who have funded my studentship through most of this PhD. Furthermore I would like to acknowledged the travel grants from the

Neurological Foundation that have enabled me to attend the Australasian Winter Conference on Brain Research twice and the funding from the European Study Group of Lysosomal Storage Diseases who supported my travel to the meeting in Lyon.

To my friends, thank you to have shared some of the way or all of this crazy journey with me, you have all done your part to get me to this point. Thank you to all of my flatmates that had to put up with all my ups and downs. Kathryn (again, Dr Kathryn Wigley to be precise), thank you for being my 'stable and lasting relationship' through the entire time, thank you for coffees, chocolate, lunches, gin, short runs, long runs, and all the hours of solving the problems of the world. Thank you to Signe Clasen, Maria Gohr and Stine Daetz for putting up with me being so far away and still sending me your love and support, it means the world to me. Thank you to my two sets of 'New Zealand parents', Colin and Lorraine Pettigrew and Kerry and Carol O'Connell, and my 'New Zealand siblings' David Williams and Line Ulrich Ferriman, who have taken me on, looked after me and given me the feeling of belonging in a place so far away from home.

Last but anything else but least, I would like to thank my family. Your love and support is incredible, not only though the last four years but through anything I have come up with so far. There is no way I would be at this point today if it had not been for you. Thank you for all your very valid input and different perspectives on whatever thing needs to be discussed and thank you for always believing in me. You have done very well.

TABLE OF CONTENTS

Abstract.....	i
Declaration.....	iii
Presentations from this thesis	iii
Statement of candidate contribution	iii
Acknowledgements.....	iv
Table of contents	vi
List of figures.....	x
List of tables	xi
List of abbreviations.....	xii
1 Introduction	1
1.1 Large animal models for translational research of genetic and neurodegenerative diseases..	1
1.2 General features of the neuronal ceroid lipofuscinoses	3
1.2.1 Overview	3
1.2.2 Classification.....	4
1.2.3 Accumulation of storage material.....	6
1.2.4 Selective neuronal loss.....	6
1.2.5 Neuroinflammation.....	7
1.2.6 Neurogenesis.....	8
1.2.7 Blindness	8
1.3 CLN5 disease	10
1.3.1 Human CLN5 disease.....	10
1.3.2 Animal models of CLN5 disease	10
1.3.3 CLN5 gene, mutations and gene product	12
1.4 CLN6 disease	12
1.4.1 Human CLN6 disease.....	12
1.4.2 Animal models of CLN6 disease	12
1.4.3 CLN6 gene, mutations and gene product.....	15
1.5 Current strategies of therapy for the NCLs.....	16
1.5.1 Enzyme replacement therapies	16
1.5.2 Gene therapies.....	17
1.6 Experimental rationale	18
1.6.1 Research aims and objectives	19
2 General methods	20
2.1 Animals.....	20

2.1.1	Breeding regimes	20
2.1.2	Genotyping	20
2.2	Statistics	21
3	Neuropathology in CLN6 affected Merino sheep	22
3.1	Introduction	22
3.2	Aims and objectives	23
3.3	Materials and methods	23
3.3.1	Tissue collection	23
3.3.2	Histology	27
3.3.3	Immunohistochemistry	27
3.3.4	Microscopy	29
3.3.5	Brain weight data	29
3.3.6	Statistical analyses	30
3.4	Results	31
3.4.1	Brain weights and general development	31
3.4.2	Cortical thinning	31
3.4.3	White matter changes	34
3.4.4	Glial activation	34
3.4.5	Neurogenesis	37
3.4.6	CLN5 and CLN6 expression	41
3.4.7	Fluorescent storage material	42
3.5	Discussion	43
3.6	Conclusion	47
4	CT Scanning in NCL sheep models	48
4.1	Introduction	48
4.1.1	Brain and intracranial volume changes	48
4.1.2	Tissue density and its translation to radiodensity	49
4.2	Aim and Objectives	49
4.3	Materials and methods	50
4.3.1	Identifying Hounsfield units of sheep brain tissue and CSF on historical data	50
4.3.2	Comparing CT-based ICV and water displacement volume of brains and measuring bone thickness on CT scans	51
4.3.4	Quantitative longitudinal monitoring of changes of ICV and cerebroventricular volume in NCL affected sheep and control animals	54
4.3.5	Statistical analyses	55
4.4	Results	56
4.4.1	Radiodensity of brain tissue and CSF spaces	56
4.4.2	Volumetric measurement by CT and water displacement	56

4.4.3	ICV and ventricular volume measurements.....	57
4.5	Discussion	61
4.6	Conclusion.....	63
5	Electroretinography and fundus photography in ovine NCL	64
5.1	Introduction	64
5.2	Aim and objective	66
5.3	Materials and methods.....	66
5.3.1	Animals.....	66
5.3.2	Electroretinography	67
5.3.3	Data processing and statistical analysis	68
5.4	Results.....	68
5.4.1	Fundus photography	68
5.4.2	Electroretinography	68
5.5	Discussion	75
5.6	Conclusion.....	79
6	Pilot study for longitudinal magnetic resonance imaging in ovine NCL	80
6.1	Introduction	80
6.2	Aims and Objectives.....	81
6.3	Materials and methods.....	81
6.3.1	MRI studies conducted at the University of Sydney	81
6.3.2	MRI study conducted at the New Zealand Brain Research Institute	82
6.3.3	Image analysis	82
6.3.4	Statistical analysis	83
6.4	Results.....	84
6.4.1	Sydney study	84
6.4.2	NZBRI study	87
6.5	Discussion	89
6.6	Conclusion.....	91
7	Applied methods for longitudinal <i>in vivo</i> monitoring of gene therapy trials	92
7.1	Introduction	92
7.2	Aim and objectives.....	93
7.3	Materials and Methods.....	93
7.3.1	Animals and viral vectors	93
7.3.2	Surgical procedures and CT guided trajectory planning	93
7.3.3	Longitudinal monitoring of intracranial volume	95
7.3.4	Electroretinography	95
7.3.5	Statistical analysis	96
7.4	Results.....	96

7.4.1	Extension of lifespan	96
7.4.2	CT guided trajectory planning	96
7.4.3	Intracranial volume in treated animals compared with untreated controls	97
7.4.4	Electroretinography	100
7.5	Discussion	101
7.6	Conclusion.....	103
8	General discussion	104
8.1	Summary of findings	104
8.1.1	Correlation of neuropathology, longitudinal observations and clinical signs in three forms of ovine NCL.....	106
8.1.2	Longitudinal monitoring and treatment trials	111
8.1.3	Statistical consideration	112
8.2	Future direction	113
8.2.1	Imaging.....	113
8.2.2	Vision.....	113
8.3	Large animal models in translational research	114
8.4	Conclusion.....	115
	References	116

LIST OF FIGURES

Figure 3.1 Anatomy of the normal sheep brain	26
Figure 3.2 Quantitative assessment of cortical thinning in CLN6 Merino sheep	32
Figure 3.3 Cortical atrophy in <i>CLN6</i> ^{-/-} Merino sheep	33
Figure 3.4 GFAP expression in <i>CLN6</i> ^{-/-} Merino sheep	35
Figure 3.5 Astrocytic activation in brains of CLN6 affected Merino sheep and unaffected control animals	36
Figure 3.6 Activation of microglia in brains of CLN6 affected Merino sheep and unaffected control animals	38
Figure 3.7 GSB4 expression in <i>CLN6</i> ^{-/-} Merino sheep	39
Figure 3.8 PSA-NCAM expression in CLN6 affected animals	40
Figure 3.9 CLN5 and CLN6 expression in CLN6 sheep	41
Figure 3.10 Quantitative assessment of fluorescent storage material accumulation	42
Figure 4.1 Representative brain CT image of a 12-month-old Coopworth sheep	51
Figure 4.2 Skull thickness measurements on computed tomography (CT) images	53
Figure 4.3 Growth of frontal and parietal bones	57
Figure 4.4: ICV development of CLN5 sheep	59
Figure 4.5: ICV development of CLN6 sheep	59
Figure 4.6: Cerebroventricular volumes of CLN5 and CLN6 sheep	60
Figure 5.1 The components of the electroretinogram (ERG)	65
Figure 5.2 Fundus photography in ovine NCL	70
Figure 5.3 Mean amplitudes of electroretinography (ERG) a- and b-waves in CLN5 sheep	71
Figure 5.4 Mean amplitudes of electroretinography (ERG) a- and b-waves in CLN6 sheep	72
Figure 5.5 Individual electroretinography (ERG) traces from CLN5 animals at different ages	73
Figure 5.6 Individual electroretinography (ERG) traces from CLN6 animals at different ages	74
Figure 5.7 Timeline of changes of cognition and vision in <i>CLN5</i> ^{-/-} and <i>CLN6</i> ^{-/-} sheep	77
Figure 6.1 Summary of sheep enrolled in the MRI study at the University of Sydney at different ages	81
Figure 6.2 Volume changes of segmented brain tissues in CLN6 Merino sheep	85
Figure 6.3 Regional volume changes in CLN6 Merino sheep	86
Figure 6.4 Example of segmentation and regional volume measures	87
Figure 6.5 Examples of MRI segmentation from CLN5 affected and control sheep	88
Figure 6.6 Comparison of images acquired on different MRI scanners	91
Figure 7.1 CT guided planning of injection sites for gene therapy in the ovine brain	94
Figure 7.2 CT guided planning of intra-cerebroventricular gene therapy injections	97
Figure 7.3 The effect of gene therapy on the mean accumulative ICV gain and loss	98
Figure 7.4 Representative 3-D models of cranial volumes of treated sheep and controls	99
Figure 7.5 Mean amplitudes of a- and b-waves in treated sheep and controls	100

LIST OF TABLES

Table 1.1 Classification of the NCLs	5
Table 3.1 Summary of brains available at each age for histology and immunohistochemistry	24
Table 3.2 Regions of interest in the brain and sagittal levels on which the regions can be found	25
Table 3.3: Primary and secondary antibodies and standard DAB incubation times	28
Table 3.4 Mean brain weights of affected and control sheep at different ages	31
Table 3.5 Mean brain weight of affected sheep from the three ovine NCL models	43
Table 4.1 Radiodensity of different body materials	50
Table 4.2 Summary of numbers of animals used	55
Table 4.3 Radiodensity of sheep brain tissue and CSF filled spaces	56
Table 4.4 Brain and intracranial volume comparisons	56
Table 5.1 Summary of numbers of animals used	67
Table 6.1 Effect of disease status on segmented brain tissue volumes of CLN6 merino sheep	84
Table 8.1 Correlation of neuropathological and <i>in vivo</i> measures of disease in CLN6 affected Merino sheep	108
Table 8.2 Correlation of neuropathological and <i>in vivo</i> measures of disease in CLN6 affected South Hampshire sheep	109
Table 8.3 Correlation of neuropathological and <i>in vivo</i> measures of disease in CLN5 affected Borderdale sheep	110

LIST OF ABBREVIATIONS

Only abbreviations that appear more than once and within the body of the text are shown.

Abbreviations within figures or tables are explained in the corresponding legends.

3-D	3-dimensional
AAV	Adeno-associated viruses
ANOVA	Analysis of variance
BBB	Blood brain barrier
bp	Basepair
cd/m ²	Candela per square metre
CLN/CLN	NCL causing gene/protein
CN	Caudate nucleus
CNS	Central nervous system
CSF	Cerebrospinal fluid
CT	Computed tomography
DAB	3, 3'-diaminobenzadine
DNA	Deoxyribonucleic acid
DPX	P-xylene-bis(pyridinium bromide)
ER	Endoplasmic reticulum
ERG	Electroretinography
fMRI	Functional MRI
FOV	Fields of view
GABA	Γ-aminobutyric acid
gDNA	Genomic DNA
GFAP	Glial fibrillary acidic protein
GM	Grey matter
GSB4	A-D-galactose specific isolectin IB4 from <i>Griffonia simplicifolia</i>
HU	Hounsfield unit
ICV	Intracranial volume
IV	Intravenous
LFB	Luxol fast blue
LGN	Lateral geniculate nucleus

LSD	Lysosomal storage disease
LW	Life weight
MND	Motor neuron disease
MRI	Magnetic resonance imaging
mRNA	Messenger ribonucleic acid
NCL	Neuronal ceroid lipofuscinosis
NCLs	Neuronal ceroid lipofuscinoses
NGS	Normal goat serum
NZBRI	New Zealand brain research institute
OCT	Optical coherence tomography
PBS	Phosphate buffered saline solution
PBST	PBS containing 0.3% Triton-X
PCR	Polymerase chain reaction
POC	Parieto-occipital
PSA-NCAM	Polysialylated-neural cell adhesion molecule
scAAV9- <i>CLN5</i>	Self-complementary AAV9 expressing the ovine <i>CLN5</i>
SEM	Standard errors of the mean
SGZ	Subgranular zone
SPM8	Statistical Parametric Mapping, Wellcome Department of Imaging Neuroscience Group, UCL, UK; www.fil.ion.ucl.ac.uk/spm
SVZ	Subventricular zone
T	Tesla
TMP	Tissue probability maps
<i>TPP1</i>	Tripeptidyl peptidase 1
V1	Primary visual cortex
VEP	Visual evoked potentials
vLINCL	Variant late infantile NCL
WM	White matter

1 INTRODUCTION

1.1 LARGE ANIMAL MODELS FOR TRANSLATIONAL RESEARCH OF GENETIC AND NEURODEGENERATIVE DISEASES

The use of animals to increase our knowledge about how the human body functions, in both physiological and pathological terms, and for medical research is well established in human culture (Ericsson et al., 2013). Biomedical research has traditionally been based on mouse models that are developed from readily available, well-established and genetically homogenous strains.

Furthermore, genetically engineered knock-in and knock-out mouse models of disease are relatively common (Ericsson et al., 2013). Advantageous attributes of mouse models include their genetic homogeneity, short generation interval, large litter size, short life span, and thus short experimental length, as well as their availability in large numbers, ensuring statistical power through large sample sizes. However, some of these attributes have been viewed as disadvantages, and it could be argued that their genetic homogeneity, small body size, and short life span largely fail to mimic human physiology and pathology, leaving a gap between mouse models and their translation to human disease. Examples of this include the failure to show disease phenotype despite of the presence of the genetic lesion in mouse models of neuronal ceroid lipofuscinosis (NCL) type 5 (CLN5), Tay-Sachs disease or cystic fibrosis (Phaneuf et al., 1996; Grubb & Boucher, 1999; Kopra et al., 2004).

Furthermore, for neuropathological investigations, the small size and lissencephalic structure of the murine brain does not mimic the gyrencephalic, more complex, and much larger human brain well. The short life span and genetic homogeneity of mice used for translational research largely eliminates the possibility of longitudinal, repeated monitoring of disease development or therapeutic efficacy and limits the extent of individual variation. However, the human population is genetically diverse and individual differences in treatment response need to be anticipated. A traditional alternative to small rodents for translational research has been non-human primates, such as rhesus macaque monkeys, but this introduces a range of practical and ethical issues associated with their use. In 2013 it was estimated that one rhesus macaque monkey for research purpose would cost US \$5000-\$10,000 to buy, not including housing costs (Morton & Howland, 2013). Ethical concerns arise when non-human primates are used in the research of neurodegenerative diseases, as they develop depression and behavioural issues similar to humans (Morton & Howland, 2013). Larger animals could provide the translational bridge between small rodents and human disease and the most widely used large animal models are dogs and pigs (Casal & Haskins, 2006; Holm et al., 2016; Eaton & Wishart, 2017). Research pigs, such as the Göttingen

minipig, have been bred to provide genetically homogenous cohorts with little individual variation, leading to some of the same concerns as the use of mouse models (Holm et al., 2016). A canine model for Alzheimer disease exists (Martin et al., 2011) and studies of naturally occurring NCLs in dogs have contributed greatly to the understanding of these diseases. The first detailed description of a naturally occurring NCL in large animals was in English Setter dogs in Norway (Koppang, 1962, 1966) and, since then, a range of NCL cases has been described in several dog breeds (Jolly et al., 1994; Palmer et al., 2011). Regardless of the relatively common occurrence of canine NCLs, currently only one active canine NCL research colony exists, which comprises Dachshunds with CLN2 disease (Katz et al., 2008). Translational results from investigations into enzyme replacement therapy in these dogs has led to clinical trials for enzyme replacement therapy in children with CLN2 disease (Katz et al., 2014; Schulz et al., 2016). The interest in other large animal models to study genetic diseases and for the development of translational therapies has recently increased (Morton & Howland, 2013; Palmer et al., 2015; Pinnapureddy et al., 2015; Roth & Tuggle, 2015; Eaton & Wishart, 2017). Concerns about the social acceptance of using companion animals in research have been raised and need to be considered (Eaton & Wishart, 2017). Initiatives have been established to promote the use of large animal models discovered in farm animal populations such as ‘Sharing Advances on Large Animal Models’ (SALAAM) from the European Cooperation in Science & Technology (<http://www.salaam.genzentrum.lmu.de/>) and the ‘Online Mendelian Inheritance in Animals’ (OMIA) catalogue from the University of Sydney (<http://omia.angis.org.au/home/>, Nicholas, 2003). A range of naturally occurring and transgenic large animal models has been established for neurodegenerative diseases (reviewed by Eaton & Wishart, 2017). Advantages of farm animals for translational research are the well-established systems for their breeding, housing, handling and transport as well as their similarities to humans in terms of physiology and size (Scheerlinck et al., 2008; Roth & Tuggle, 2015). Sheep in particular have been increasingly utilised as model animals for genetic and neurodegenerative disease research (Morton & Howland, 2013; Palmer et al., 2015; Pinnapureddy et al., 2015) and a fully annotated sequence of the sheep genome is now publicly available (<https://genome.ucsc.edu/cgi-bin/hgGateway>; Jiang et al., 2014). Sheep are docile and easy to handle. They have a similar body size to humans, new-born lambs weighing between 3 and 4 kg and adult ewes between 50 and 100 kg, and a similar physiology with exception of the gastrointestinal tract (Scheerlinck et al., 2008). Sheep are relatively long-lived (10 – 15 years) and can be kept in simple outdoor grazing conditions. The sheep brain is ideal for the investigation of neurodegenerative disorders, being approximately one tenth of the size of the human brain, gyrencephalic, and similar in structure and organisation (Palmer et al., 2015). All this enables more realistic approximations for human treatment and the up-scaling from sheep to human for both

treatment dosages and surgical procedures is less extreme than between mice and human. Resources like the Michigan brain atlas (<https://msu.edu/~brains/brains/sheep/index.html>) and a recently developed magnetic resonance imaging (MRI) atlas of the sheep brain (Ella & Keller, 2015; Ella et al., 2017) increase the applicability of sheep as models for human neurodegenerative disease. Furthermore, sheep are suitable for investigations of cognitive functions, as they possess good facial and emotional recognition and memory skills, display executive decision-making ability, and can learn novel tasks (Tate et al., 2006; Morton & Avanzo, 2011; Nowak et al., 2011; Knolle et al., 2017). Currently a range of naturally occurring and induced neurodegenerative diseases in sheep are being utilised as models for human conditions, including the ovine CLN5 and CLN6 NCL models described in this thesis (see sections 1.3.2.2, 1.4.2.2 and 1.4.2.3), and models for Gaucher disease type 1, Tay-Sachs disease and Huntington disease (Jolly & West, 1976; Cook et al., 2002; Jacobsen et al., 2010; Torres et al., 2010; Karageorgos et al., 2011). In the light of the recent and ongoing advances in gene editing techniques, the development of a range of engineered sheep models of other human diseases should be anticipated (Tu et al., 2015; Whitelaw et al., 2016).

1.2 GENERAL FEATURES OF THE NEURONAL CEROID LIPOFUSCINOSES

1.2.1 Overview

The neuronal ceroid lipofuscinoses (NCLs or Batten disease) are a group of mainly autosomal recessively inherited lysosomal storage diseases (LSDs) leading to degenerative and fatal encephalopathies in children (Haltia, 2006). The estimated incidence of NCL worldwide is 1:12,500 live births (Rider & Rider, 1988). The genetic background of the NCLs is heterogeneous, currently including mutations in 13 different genes, leading to the different forms of NCL (<http://www.ucl.ac.uk/ncl/SummaryTableMay2015.htm>). Despite this genetic diversity, the NCLs are characterised by a range of common features. Affected children develop normally at first but then develop blindness combined with progressive motor degeneration, epilepsy and dementia, eventually reaching total dependency and premature death (Mole et al., 2005, 2011; Kousi et al., 2012). Pathologically the NCLs are unified through severe cerebral neurodegeneration, neuroinflammation and the nearly ubiquitous intracellular accumulation of storage bodies containing specific proteins (Mole et al., 2005; Kousi et al., 2012; Palmer, 2015). Despite these characterising similarities, large individual variations in disease onset, course and severity are observed (Mole et al., 2005; Anderson et al., 2013).

1.2.2 Classification

Traditionally the NCLs were classified based on the age of onset, namely infantile, late-infantile, juvenile and adult (Haltia, 2003). The discovery of more forms, a growing understanding of the genetic background, and the observation of large individual variation, even within the same disease type, has led to a revised nomenclature based on the defective gene (**Table 1.1**) (Williams & Mole, 2012; Kousi et al., 2012; Warriar et al., 2013). With the ongoing discovery of new NCL forms, such as the more recently described *CLN4* and *CLN11 – CLN14* (Smith et al., 2012, 2013; Bras et al., 2012; Staropoli et al., 2012), there has been ongoing discussion about which criteria should be fulfilled for a disease to be identified as an NCL (Palmer et al., 2013).

Table 1.1 Classification of the NCLs(modified from <http://www.ucl.ac.uk/ncl/>, Williams et al., 2011; Palmer et al., 2013; Cotman et al., 2013; Kollmann et al., 2013; Warrier et al., 2013)

NCL gene (alternative name)	Gene product	Type of protein	Cellular localisation	NCL types	Storage material
<i>CLN1 (PPT1)</i>	PPT1	Soluble	Lysosomal matrix	Classic Infantile , late-infantile, juvenile	SAP A and D
<i>CLN2 (TPP1)</i>	TTP1	Soluble	Lysosomal matrix	Classic late-infantile , juvenile	Subunit c
<i>CLN3</i>	CLN3	Trans- membrane	Endosomal/lysosomal membrane	Classic juvenile	Subunit c
<i>CLN4 (DNAJC5)</i>	CSP α , DNAJC5	Soluble	Cytosolic, vesicular membrane associated	Perry disease (juvenile to adult onset)	SAP A and D
<i>CLN5</i>	CLN5	Soluble	Lysosomal matrix	Variant late-infantile , juvenile, adult	Subunit c
<i>CLN6</i>	CLN6	Trans- membrane	ER membrane	Variant late-infantile , Kufs A (adult-onset)	Subunit c
<i>CLN7 (MFSD8)</i>	MFSD8	Trans- membrane	Lysosomal membrane	Variant late-infantile , juvenile, adult	Subunit c
<i>CLN8</i>	CLN8	Trans- membrane	ER/ER-Golgi membrane	Late-infantile , Northern epilepsy	Subunit c
<i>CLN10 (CTSD)</i>	Cathepsin D	Soluble	Lysosomal matrix, extracellular	Congenital , late-infantile, adult	SAP A and D
<i>CLN11 (GRN)</i>	Progranulin	Soluble	Extracellular	Adult	Not confirmed
<i>CLN12 (ATP13A2)</i>	ATPase 13A2	Trans- membrane	Lysosomal membrane	Juvenile	Not confirmed
<i>CLN13 (CTSF)</i>	Cathepsin F	Soluble	Lysosomal matrix	Kufs B (adult-onset)	Not confirmed
<i>CLN14 (KCTD7)</i>	KCTD7	Soluble	Cytosolic, membrane associated	Infantile	Subunit c

Abbreviations: **CLN1** etc. ceroid lipofuscinosis, neuronal 1 etc.; **CSP α** cysteine string protein alpha; **CTSD** cathepsin D; **CTSF** cathepsin F; **DNAJC5** DnaJ (Hsp40) homolog, subfamily C, member 5; **ER** endoplasmic reticulum; **KCTD7** potassium channel tetramerization domain-containing protein 7; **MFSD8** major facilitator superfamily domain containing 8; **PPT1** palmitoyl protein thioesterase 1; **SAP** sphingolipid activator protein; **subunit c** of the mitochondrial ATP synthase; **TPP1** tripeptidyl peptidase 1

1.2.3 Accumulation of storage material

The accumulation of storage material in the lysosomes of neurons and most other visceral cells is one of the defining features of the NCLs. The material is positive for Sudan black and Luxol fast blue, fluorescent and electron dense and has traditionally been described as resembling the aging pigments lipofuscin and ceroid, giving rise to the name of these diseases (Rider & Rider, 1988). Investigations into the nature of the storage material in the ovine CLN6 South Hampshire sheep model revealed that it did not comprise aging pigments but that at least 50% was made up from the subunit c of the mitochondrial ATP synthase (Palmer et al., 1989; Fearnley et al., 1990). Initial investigations confirmed the same storage material in the human CLN2 and CLN3 diseases (Fearnley et al., 1990; Palmer et al., 1992) and subsequently in the human CLN5, CLN6, CLN7, CLN8, and CLN14 diseases (Hall et al., 1991; Tyynelä et al., 1997; Haltia, 2006; Elleder et al., 2011; Staropoli et al., 2012) as well as in several animal models (Faust et al., 1994; Pardo et al., 1994; Koike et al., 2000; Cook et al., 2002; Jolly et al., 2002). In the CLN1, CLN4 and CLN10 diseases, the storage material mainly consists of the sphingolipid activator proteins A and D (Tyynelä et al., 1993; Nijssen et al., 2003; Siintola et al., 2006; Nosková et al., 2011). No analyses of the material in the remaining newly discovered NCLs (CLN11, CLN12 and CLN13) have been published so far.

The reason for the accumulation of storage material still remains elusive. Traditionally it was assumed that a direct connection between storage accumulation and neuronal death existed, however this paradigm has recently been challenged by Palmer and his co-authors (Palmer et al., 2013; Palmer, 2015). Studies have shown independence of neuronal pathology and storage accumulation (Oswald et al., 2005; Kay et al., 2006) and despite the accumulation of storage material in most visceral cells, no consistent pathology is seen in any organs other than the brain (Palmer et al., 2013, 2015). Furthermore, gene therapy trials in a CLN1 mouse model that resulted in successful clearance of storage accumulation in the brain, showed no improvement in clinical disease signs (Griffey et al., 2006). It is, therefore, now assumed that storage accumulation and neuronal pathology are two independent manifestations of the NCLs rather than one being caused by the other (Palmer et al., 2013).

1.2.4 Selective neuronal loss

A key characteristic of the NCLs is the progressive neuronal loss that leads to remarkable atrophy of the brain, which in human subjects is obvious at *post mortem* examination or from imaging studies (Autti et al., 1992; Haltia, 2003, 2006; Jadav et al., 2014). Already these basic observations reveal a heterogeneous pattern of atrophy with regional differences and differences between the disease types. For example, is there a varying incidence of cerebellar atrophy depending on disease type that

is obvious on macroscopic examination (Tyynelä et al., 1997; Jadav et al., 2014) and it has been shown that the cortical atrophy is more pronounced in areas of the brain with primary sensory function compared with those involved in motor function (Mitchison et al., 2004; Oswald et al., 2005). Initial investigations using autopsy tissue from human subjects indicated the selective loss of inhibitory interneurons that use γ -aminobutyric acid (GABA) as a neurotransmitter (i.e. GABAergic neurons) and this has since been confirmed in a variety of animal models (Williams et al., 1977; Cooper et al., 1999; Oswald et al., 2001; Mitchison et al., 2004; Bible et al., 2004; Tyynelä et al., 2004; Kielar et al., 2007). Investigations of several mouse models, such as CLN1 (*PPT1*^{-/-}), CLN10 (*CTSD*^{-/-}), CLN8 (*mnd/mnd*) and others, have shown that initial pathology occurs in the thalamus with loss of mainly sensory relay neurons and is only subsequently followed by cortical neuron loss (Cooper et al., 2006; Kielar et al., 2007; Partanen et al., 2008; Kuronen et al., 2012). However, studies in CLN5 mutant mice have shown a contrasting trend to these findings, as here the neuron loss begins in the cortex and only subsequently reached the thalamic relay nuclei (von Schantz et al., 2009). Similar findings were made from the CLN6 South Hampshire sheep model, where thalamic changes such as the loss of GABAergic interneurons and generalised atrophy were not seen until late-stage disease (Oswald et al., 2005, 2008; Sawiak et al., 2015).

1.2.5 Neuroinflammation

Over the last two decades the perception about the NCLs being a mainly neuronal disease has changed. Studies of the well characterised CLN6 South Hampshire sheep model have shown that neuroinflammation plays a major role in the development of the disease. Activated astrocytes, positive when immunostained for glial fibrillary acidic protein (GFAP), were present in the developing cerebral white matter of sheep embryos at 40 days, and in the grey matter at 20 days, before birth, and activated perivascular cells were found in the white matter at 40 days before birth (Kay et al., 2006). These changes were most pronounced in the somatosensory and occipital cortices and no activation of neuroinflammatory markers was detected in the cerebellum.

Neuroinflammation clearly precedes the neurodegeneration as it has been shown that the brain volumes and cortical thicknesses of affected sheep were similar to those of normal animals at birth and cortical thinning did not commence until 4 months of age (Oswald et al., 2005, 2008; Kay et al., 2006; Mitchell, 2016). Similar findings have been reported for a range of NCL mouse models (Pontikis et al., 2004; Kielar et al., 2007; Partanen et al., 2008; von Schantz et al., 2009; Kuronen et al., 2012; Schmiedt et al., 2012). Neuroinflammation has also been found in other lysosomal storage diseases, Tay-Sachs disease, mucopolysaccharidosis IIIB and Sandhoff disease (Wada et al., 2000; Ohmi et al., 2003; Jeyakumar et al., 2003). The role of neuroinflammation in neurodegenerative diseases remain controversial because astrocytes and other glial cells can have both neuroprotective

and neurotoxic properties (Sofroniew, 2005; Sofroniew & Vinters, 2010), and therefore the role of these events, especially in relation to the neuropathological cascade, also remains elusive in the NCLs (Palmer et al., 2013; Cooper et al., 2015; Chen, 2016).

1.2.6 Neurogenesis

The traditional view that neurogenesis in mammals occurs only in the developing brain has been challenged over the last few decades and it is now generally accepted that some degree of neurogenesis also occurs in the adult brain, specifically in the subventricular zone (SVZ) of the lateral ventricles and in the subgranular zone (SGZ) of the dentate gyrus of the hippocampus (reviewed by Ming & Song, 2011). Different pathological states have different effects on adult neurogenesis and self-repair is seen after brain insults, however some functions of neurogenesis remain elusive. For example, the effect of seizure activity on adult neurogenesis has been questioned in mice (Jessberger & Parent, 2015). Also there is some discussion about neurogenesis being a positive mechanism, for example enabling self-repair in epileptic disease, or a negative mechanism, inasmuch as seizure-induced alteration of neurogenesis might contribute further to epileptic disease (Jessberger & Parent, 2015). Signs of self-repair were seen after induced stroke in rats (Arvidsson et al., 2002). Here it was shown that stroke lead to marked increases of cell proliferation in the SVZ and that the cells migrated to, and proliferated into, the area and cell type that was lost during the stroke (Arvidsson et al., 2002). The effect of neurodegeneration on adult neurogenesis is also complex, and different factors in diseases such as Alzheimer, Parkinson and Huntington can have either stimulating or inhibiting effects on adult neurogenesis (reviewed by Winner et al., 2011). Studies in normal sheep have shown that these animals also exhibit adult neurogenesis in the SVZ and SGZ and that the migrating cells follow the rostral migration stream to the olfactory bulbs in a similar way to that seen in humans (Brus et al., 2010, 2013; Low et al., 2013). Increased neurogenesis occurs in the CLN6 South Hampshire and CLN5 Borderdale sheep as well as in the *CLN3*^{-/-} and *PPT1*^{-/-} mouse models (Dihanich et al., 2009, 2012; Mitchell, 2016).

1.2.7 Blindness

Loss of vision occurs in most forms of the NCLs and is often one of the first presenting signs of disease (Haltia, 2003; Anderson et al., 2013). The adult-onset forms are exceptions from this generalisation (Berkovic et al., 1988; Arsov et al., 2011). Autopsy findings from eyes of human NCL patients are generally characterized by substantial loss of photoreceptors and their cell bodies from the outer nuclear layer, storage accumulation and infiltration of inflammatory cells such as macrophages, astrocytes and microglia (Goebel et al., 1974; Schochet et al., 1980). *In vivo* findings from human patients are based on ocular examinations, funduscopy and electroretinography (ERG).

The rate of retinal degeneration and thus loss of ERG responses varies between the different disease forms, but ultimately an extinct ERG response is observed in most NCL types (Weleber, 1998). A range of differing fundusoscopic findings have been reported for the different NCL types, including atrophy of the pigment epithelium, peripheral bone spicules, bull's eye maculopathy and variable disk pallor (Hainsworth et al., 2009). Detailed investigations of the pathological changes of the retina have been conducted in various animal models of the NCLs. For instance, retinal degeneration was measured in the *CLN6*^{-/-} South Hampshire sheep through ERG and this was correlated to histopathological changes (Graydon & Jolly, 1984; Mayhew et al., 1985). The results showed a progressive loss of photoreceptor cells and nuclei from the outer nuclear layer that coincided with a progressive reduction of ERG responses (Graydon & Jolly, 1984; Mayhew et al., 1985).

Ultrastructural investigations showed loss of rod receptor outer segments and inclusion of storage material throughout most retinal cells, and ingested outer segments and melanin granules in the pigment epithelium (Graydon & Jolly, 1984; Mayhew et al., 1985; Goebel, 1992). In contrast to findings from human patients, *CLN6*^{-/-} South Hampshire sheep did not show atrophy of the optic disc, vascular attenuation or abnormal pigmentation of the fundus. Both in *CLN6*^{-/-} and *CLN5*^{-/-} sheep initial visual impairment was seen at 5 – 8 months of age and severely affected vision by 12 – 14 months (Mitchell, 2016). Similar findings were recorded in a dog model of CLN2 (tripeptidyl peptidase 1; *TPP1*) disease. Here loss of menace response was noticed at 7 months of age and the dogs appeared to be clinically blind by 10 months (Katz et al., 2008). Funduscopy revealed increased granularity and generalised vascular attenuation (Katz et al., 2008). At 7 months the dogs also had a reduced ERG response which declined progressively and was abolished by 10 months of age. Storage material was abundant throughout most retinal cells and the photoreceptors had irregularly shaped outer segments and were reduced in number (Katz et al., 2008). A mouse model of CLN5 disease provided similar findings, including progressively declining and eventually diminished ERG recordings, damaged and apoptotic photoreceptors, accumulation of storage bodies in most retinal cells and infiltration by inflammatory cells such as microglia and astrocytes (Leinonen et al., 2017). A different mouse model of CLN3 disease showed less typical phenotype, with late loss of photoreceptors, no change of the fundus or the ERGs, but accumulation of storage bodies was observed (Seigel et al., 2002).

The loss of vision in the NCLs also has a central component. The primary visual cortex was found to be the region showing the most severe and earliest signs of both neurodegeneration and inflammation, leading to signs of functional blindness even before the loss of photoreceptors was evident in the CLN6 South Hampshire sheep model (Oswald et al., 2005; Mitchell, 2016).

Observations of pathology in other parts of the visual pathway have also been made, such as loss of

large projection neurons within the lateral geniculate nucleus (Weimer et al., 2006). Whether this is a causative change or a downstream result of atrophy of the retina and the primary visual cortex remains to be determined.

1.3 CLN5 DISEASE

1.3.1 Human CLN5 disease

CLN5 disease in humans was first identified in Finland as a variant of the late infantile NCL (Finnish vLINCL) (Santavuori et al., 1982, 1993; Savukoski et al., 1998). The initial clinical signs of CLN5 disease are mental impairment, visual failure and epilepsy and are typically seen in children at around 5 years of age. The patients die in their teenage years or as young adults (Santavuori et al., 1982). Neurodegeneration spans the entire brain and is characterised by neuronal loss in the cerebrum, destruction of Purkinje cells in the cerebellum, and myelin loss and gliosis in the white matter (Autti et al., 1992; Tyynelä et al., 1997). Imaging studies of CLN5 patients have also found dilation of all cerebral ventricles and hyperintense zones in the white matter on MRI (Autti et al., 1992; Holmberg et al., 2000). Accumulation of subunit c of the mitochondrial ATP synthase and sphingolipid activator protein A and D is present in most visceral cells and is increased in the brain. Retinal degeneration accompanies the degeneration of the brain (Tyynelä et al., 1997).

1.3.2 Animal models of CLN5 disease

1.3.2.1 *Cln5 mouse*

An exon 3 knock-out CLN5 mouse model has been created (Kopra et al., 2004). The mice show loss of vision, accumulation of storage material and loss of GABAergic neurons from the cortical grey matter, however most of the other disease phenotypes, such as progressive motor dysfunction and seizures that are evident in humans, are not seen in this mouse model.

1.3.2.2 *CLN5 Borderdale sheep*

NCL in Borderdale sheep was first described in 2002 after commercially bred Borderdale sheep were observed to show clinical signs consistent with NCL and a research flock was established (Jolly et al., 2002). The causative mutation was located to the ovine equivalent of the *CLN5* gene (Frugier et al., 2008). The initial characterisation of this model revealed that blindness in these sheep is seen at around 10 – 11 months, and the pathological changes are severe atrophy of the cerebral cortex, accumulation of fluorescent storage bodies that contain the subunit c of the mitochondrial ATP synthase, neuronal loss and astrogliosis (Jolly et al., 2002; Frugier et al., 2008). Subsequently the ovine CLN5 disease has been described in more detail (Mitchell, 2016). Initial disease signs seen from

approximately 6 months of age include low head carriage and baulking, especially when passing through gates, laneways, shadows or negotiating steps. From around 11 months of age the sheep become functionally blind, which manifests as reduced or lost visual reflexes such as menace response, pupillary light reflex and dazzle response. At the same age the CLN5 affected Borderdale sheep develop a reduced herding instinct and increased self-segregation. As the disease progresses so does the severity of the clinical signs. Reduced mentation, increased somnolence, and repetitive behaviour such as sham eating and circling can be observed from around 14 months of age. The motor functions of affected sheep also become impaired at this stage, which manifests as proprioceptive dysfunction and intermitted episodes of facial tremors. Towards end-stage disease, after 15 months of age, the sheep show reduced awareness of their surroundings, extended periods of somnolence, low mentation, and lack of responsiveness and loss of body condition. Whole-body tremors can be induced in some sheep from 13 months of age, however there is large individual variation in the severity of disease progression. The humane endpoint for the disease is reached at 18 – 22 months of age (Mitchell, 2016).

The neuropathological changes in CLN5 affected Borderdale sheep are largely common to the NCLs (Mitchell, 2016). The brain weight of affected animals is close to that of normal sheep at birth but is already reduced to 89% at 4 months. Thereafter the cerebral atrophy continues, reaching 81% of normal brain volume at 12 months, 73% at 18 months and declining to 58% at end-stage disease. Disruption of the laminar architecture of the cerebral grey matter is already mildly evident in the primary visual cortex at birth, obvious in the parieto-occipital and the somatosensory cortices at 4 months and reaches the entire cortical mantle by 6 – 9 months. At end-stage disease, by 24 months, cellular aggregates are present at the lamina I/II boundary and loss of neurons is evident throughout the entire cortical grey matter. Grey matter thinning observable in the visual, parieto-occipital and somatosensory cortices from birth, reaches the frontal association cortex at 9 months and the remaining cortical areas at 15 months of age. Neuroinflammation characterised by activation of microglia and astrocytes largely follows the same pattern as the grey matter thinning, starting in the visual, parieto-occipital and somatosensory cortices and then spreading to the remaining cortical regions. Initial activation is seen in the upper cortical laminae (II/III) and subsequently reaches the lower layers (IV-VI). Ongoing neurogenesis is evident throughout the entire disease progression with newly generated neurons travelling from the SVZ to the affected cortical areas. The subcortical regions, the cerebellum and the brain stem are largely spared of pathological changes besides of the progressive accumulation of fluorescent storage material ubiquitous in the entire brain and most other cells of the body (Mitchell, 2016).

1.3.3 CLN5 gene, mutations and gene product

The human *CLN5* gene is located on chromosome region 13q21.1-q32, consists of four exons and has several potential methionine start sites (Savukoski et al., 1994, 1998; Åberg et al., 2011). Alignment with other species has shown that only the third possible human initiation site is evolutionary conserved, making it most likely to be the true start codon, leading to a protein of 358 amino acids that is soluble and localised to the lysosome but whose function remains elusive (Isosomppi et al., 2002; Holmberg et al., 2004; Kopra et al., 2004; Houweling et al., 2006; Frugier et al., 2008; Schmiedt et al., 2010). A CLN5 gene product consistent with these findings has been identified (Sleat et al., 2007, 2009). Interaction of the *CLN5* gene with a range of other NCL genes, namely *CLN1/PPT1*, *CLN2/TPP1*, *CLN3*, *CLN6* and *CLN8*, has been suggested (Vesa et al., 2002; Lyly et al., 2009). To date 36 disease-causing mutations are known in humans (<http://www.ucl.ac.uk/ncl/CLN5mutationtable.htm>), all leading to a similar disease phenotype (Holmberg et al., 2000; Mole et al., 2005). The most common mutation in human patients is a 2 basepair (bp) deletion in exon 4 (c.1175delAT), which results in a truncated protein (Savukoski et al., 1998). The mutation in the Borderdale sheep is a nucleotide substitution (c.571+1G>A) leading to the splicing out of exon 3 and a shortened protein (Frugier et al., 2008).

1.4 CLN6 DISEASE

1.4.1 Human CLN6 disease

A variant late infantile NCL (vLINCL), Kufs disease, and other adult-onset forms of NCL were all assigned to mutations in the *CLN6* gene (Lake & Cavanagh, 1978; Sharp et al., 1997; Arsov et al., 2011). The clinical signs of CLN6 deficiency are largely general to the NCLs. The age of onset of the vLINCL lies between 18 months and 5 years and although the course of disease may vary, the first signs are usually seizures and motor disabilities, followed by loss of vision and speech, cognitive impairment and premature death before the third decade of life (Teixeira et al., 2003; Mole et al., 2005). CLN6 disease is found in all ethnic groups (Alroy et al., 2011). Besides the vLINCL form, type A Kufs disease, an adult-onset NCL, and teenage-onset progressive myoclonus epilepsy have also been attributed to CLN6 deficiencies (Arsov et al., 2011; Andrade et al., 2012). No loss of vision is observed in the teenage onset and adult forms.

1.4.2 Animal models of CLN6 disease

1.4.2.1 *nclf* mouse

There are three naturally occurring animal models of the human CLN6 deficiency disease. *Nclf* mice have some clinical and pathological similarities with the human disease, such as progressive motor

neuron disease, loss of vision and accumulation of fluorescent storage material and it was shown that the *nclf* gene is located on a region that is homologous for the location of the human *CLN6* gene (Bronson et al., 1993, 1998).

1.4.2.2 *CLN6 South Hampshire sheep*

Ovine CLN6 disease was discovered in South Hampshire sheep in the 1970s and the biochemical and pathological features of this model are well characterized (Jolly & West, 1976; Jolly et al., 1980, 1989). The disease progression and neuropathological changes parallel those of human CLN6 disease. Initial studies established that CLN6 affected sheep are born without clinical signs but disease symptoms develop between 10 and 14 months of age (Mayhew et al., 1985; Jolly et al., 1989). These are progressive atrophy of the cerebral cortex leading to psychomotor decline and loss of retinal photoreceptor cells leading to blindness (Mayhew et al., 1985; Jolly et al., 1989). More in-depth observations of the development of the clinical status have revealed that initial signs can be detected from 7 months of age, including low head carriage, especially when passing through gateways, races and shadows (Mitchell, 2016). From 9 months visual deficits can be observed and visual reflexes such as the menace response, pupillary light reflex and dazzle response are reduced. Most CLN6 affected South Hampshire sheep are functionally blind from approximately 12.5 months of age. Loss of condition is observed from 10 to 12 months of age and reduced mentation, spontaneous episodes of head nodding and facial twitches become evident from approximately 15.5 months of age. Affected sheep die prematurely at approximately two years of age, but large individual variation in both disease severity and progression should be expected (Mayhew et al., 1985; Jolly et al., 1989; Mitchell, 2016).

The accumulation of periodic acid-Schiff-positive, fluorescent material that stained with Sudan Black in CLN6 affected South Hampshire sheep was initially described when the disease in these animals was discovered (Jolly & West, 1976). Since then this model has been used to identify the specific storage of subunit c of the mitochondrial ATP synthase which is a common feature for most of the NCLs (section 1.2.3) (Palmer et al., 1989, 1992; Fearnley et al., 1990; Palmer, 2015). The neuropathological changes are well described in the CLN6 South Hampshire sheep. Although prenatal neuroinflammatory changes can be observed, the sheep are born without clinical signs and no macroscopic changes of the brain are seen in the first 4 months of their lives (Oswald et al., 2005; Kay et al., 2006; Mitchell, 2016). At this point however, the brain weights of affected sheep are already reduced to 81% of those of unaffected controls. From then on progressive loss of brain volume is evident; brain weights of affected sheep being reduced to 69% of those of normal sheep at 12 months, and to 54% when the humane endpoint of the disease is reached at 24 months. Although no macroscopic changes are observed early in life, disruption of the cellular architecture of the

cortical layers of the cerebrum becomes apparent as early as 2 months of age in the primary visual and parieto-occipital cortices, at 6 months in the somatosensory cortex, at 12 months in the primary motor cortex and affects the entire cortical mantle at 18 months. Cortical thinning follows this disruption of cellular architecture. The visual and parieto-occipital cortices show thinning at 2 months of age, then the somatosensory cortex at 9 months, the entorhinal and frontal association cortices at 12 months and the primary motor cortex at 18 months of age (Oswald et al., 2005; Mitchell, 2016).

Another hallmark of the NCLs initially described in the South Hampshire CLN6 model are the neuroinflammatory changes that occur in the course of the disease. Astrocytosis and glial activation precede neurodegeneration and cortical atrophy. Activated astrocytes can be detected 40 – 20 days before gestation and activated microglia can be found shortly after birth (Kay et al., 2006). Clusters of activated microglia can be seen in the cortical regions most vulnerable to neurodegeneration in pre-symptomatic animals, e.g. the visual and the parieto-occipital cortices (Oswald et al., 2005; Kay et al., 2006; Mitchell, 2016). Astrocytosis and activation of microglia starts in the outer cortical laminae (II and III), and subsequently the infiltration spreads to the lower laminae (IV-VI) until finally the cellular architecture is lost and replaced by a diffuse mesh of activated astrocytes, spanning the entire cortical mantle and also including subcortical regions (Oswald et al., 2005; Mitchell, 2016). Accompanying the neuroinflammation and degeneration is an ongoing neurogenesis where newly formed neurons travel from the SVZ along the white matter tracts towards the cortical regions that are most severely affected by neurodegeneration (Dihanich et al., 2009; Mitchell, 2016). The cerebellum and brain stem are relatively spared from neuropathological changes (Oswald, 2004; Mitchell, 2016).

1.4.2.3 CLN6 Merino sheep

The CLN6 disease in Merino sheep was first identified in a commercial Merino flock in 1997 and a research flock was established at the University of Sydney, Australia (Tammen et al., 2001; Cook et al., 2002). The overall clinical and pathological development of CLN6 disease in Merino sheep resembles that of South Hampshire sheep. Clinical signs can be detected between 7 and 12 months of age and include mild behavioural changes, decreased but still measurable visual function, reduced herding instinct and low head carriage that is exaggerated when passing through gates and laneways or over steps (Cook et al., 2002). After the age of 12 months and as the disease progresses, the clinical signs worsen. The sheep show increasing behavioural changes such as poor response to auditory stimuli, reduced awareness of surroundings, somnolence, repetitive behaviour and disturbances of feeding behaviour such as sham eating and drinking which ultimately lead to anorexia and loss of condition. In the later disease course the motor deficits worsen and the sheep

show proprioceptive issues, episodes of head shaking and tremors of the face and forelimbs. Inducible tremors can be seen when the sheep are kept alive to late-stage disease at a maximum age of 27 months (Cook et al., 2002).

Brain atrophy is also a defining feature of CLN6 disease in Merino sheep. The mean brain weights of a group of CLN6 affected Merino sheep aged 10 to 27 months were reduced to 54% of normal, ranging from a low of 38% to 70%, and there was visible loss of the cerebral grey matter on sectioning at *post mortem* examination (Cook et al., 2002). Accumulation of subunit c of the mitochondrial ATP synthase is evident throughout most cell types of the body and precedes the manifestation of any clinical signs (Cook et al., 2002). Neuropathological changes include loss of cellular architecture, neuronal loss and neuroinflammation. There is a progressive loss of photoreceptor cells in the retina (Cook et al., 2002).

1.4.3 CLN6 gene, mutations and gene product

The human *CLN6* gene located on chromosome 15q23 contains 7 exons and encodes a 311-amino acid membrane protein (Sharp et al., 1997, 2003; Gao et al., 2002; Wheeler et al., 2002). To date, 71 different disease-causing mutations of the *CLN6* gene are known in humans (www.ucl.ac.uk/ncl/CLN6mutationtable.htm). The ovine *CLN6* gene located on sheep chromosome 7q13-15 and the *nclf* mouse gene located on murine chromosome 9 are both syntenic with the human chromosomal location (Bronson et al., 1998; Broom et al., 1998). The disease-causing mutation in South Hampshire sheep is a 402 bp deletion and 1 bp insertion (g.-251_+150del and g.+150_151insC) leading to the deletion of some 5'UTR, the ATG start codon and the whole of exon 1 (Tammen et al., 2006; Mohd Ismail, 2014). In the affected Merino sheep, CLN6 disease is caused by a missense mutation (c.184C>T) leading to a single amino acid change (p.Arg62Cys) (Tammen et al., 2006). The mutation in *nclf* mice is a 1 bp insertion in exon 4 (c.307insC) leading to a frameshift and a premature stop codon (Gao et al., 2002; Wheeler et al., 2002). The CLN6 protein is a transmembrane endoplasmic reticulum (ER) resident protein of 27 kDa, modelled to have an N-terminal cytoplasmic domain, seven transmembrane domains and a luminal C-terminus (Heine et al., 2004, 2007; Mole et al., 2004). The function of the CLN6 protein remains unknown, but involvement in lysosomal endocytosis of exogenous protein has been suggested (Heine et al., 2004; Mole et al., 2004). Because the protein is unknown, the effects that the different mutations have on the gene products in humans and the animal models are not resolved.

1.5 CURRENT STRATEGIES OF THERAPY FOR THE NCLs

Because only limited information is available about the downstream effects of the mutations in the different NCLs, most currently investigated treatment strategies are based on replacing either the mutated gene or supplying the affected protein. Because the NCLs appear to affect the entire brain, therapies most likely need to be delivered in a manner that reaches the entire brain (Chang et al., 2011). The blood brain barrier (BBB) limits the possibilities of systemic administration of therapies to the brain. Therefore, the current treatment trials for NCLs are focusing on protein or gene delivery directly to the brain, either through intraparenchymal injections or through delivery via the cerebrospinal fluid by intracerebroventricular or intrathecal injections.

Lysosomal proteins are synthesised and glycosylated in the rough endoplasmic reticulum and transported through vesicular trafficking to the Golgi apparatus where they undergo post-translational modification and sorting processes (Kornfeld, 1987). During these processes soluble lysosomal enzymes receive a mannose or mannose-6-phosphate and bind to a mannose-6-phosphate receptor which allows trafficking towards the lysosome. However, approximately 5-20% of the lysosomal enzymes do not reach the lysosome but are secreted from the plasma membrane of the cell and therefore available for endocytosis by other cells (Kornfeld, 1987). After endocytosis these enzymes can be correctly sorted and trafficked to the lysosome. This enables the phenomenon called 'cross-correction' whereby a cell with a lysosomal enzyme deficiency can be phenotypically corrected through uptake and utilisation of lysosomal enzymes from other cells which are functioning normally (Fratantoni et al., 1968). Cross-correction has, since its discovery, been seen as a promising strategy for treatment of LSDs in general (Sands & Davidson, 2006). However, it is likely that different treatment strategies are needed for the different types of NCLs, depending on whether the involved gene codes for a soluble or membrane bound protein (Chang et al., 2011).

1.5.1 Enzyme replacement therapies

Current trials are exploring the efficacy of enzyme replacement in the NCLs. It has to be kept in mind that enzyme replacement is likely to have an effect only in the NCLs involving soluble proteins (e.g. CLN1, 2, 5, 11, 10 and 13). CLN2 disease is currently the only NCL for which experimental enzyme replacement therapy in mouse and dog models has led to clinical trials in children, which yielded encouraging results (Vuilleminot et al., 2011; Katz et al., 2014; Schulz et al., 2016). Recombinant CLN2 (*TPP1*) enzyme is now commercially available for CLN2 patients. Nevertheless, challenges are still to be overcome to improve the long-term feasibility for life-long enzyme replacement therapy in neuropathic LSDs, such as the NCLs. In non-neuropathic LSDs, like Fabry, Gaucher and Pompe diseases, it is possible to deliver the enzyme systemically, either by injection or orally, because it

does not need to cross the BBB to reach its target (see review by Ortolano et al., 2014). However in NCLs and other neuropathic LSDs, the target is the central nervous system (CNS) and the enzyme replacement trials mentioned above are based on biweekly delivery of the exogenous enzyme directly to the cerebrospinal fluid (CSF) through either intracerebroventricular or intrathecal (lumbar) catheters (Katz et al., 2014; Schulz et al., 2016). One of the dogs in the described study developed asymmetrical hydrocephalus and 46% of the children experienced pyrexia, both of which could be attributed to the implanted catheter (Katz et al., 2014; Schulz et al., 2016). Other studies encountered adverse effects of longitudinal intrathecal catheterisation such as meningeal infiltrates, catheter track inflammation, spinal cord compression, fibrosis and gliosis, and nerve fibre degeneration (Butt, 2011).

1.5.2 Gene therapies

An alternative option for the treatment of the NCLs and other LSDs is viral mediated gene therapy. Using a recombinant viral vector, a functional copy of the mutated or missing gene can be introduced to diseased cell populations, leading to endogenous expression of the missing gene product, and also enabling cross-correction. This is an advantage in tissues that are hard to access, like the CNS, because not all cells need to be transduced if sufficient amounts of the gene product are secreted from those that are. Viral vectors commonly used for gene therapy are the adeno-associated viruses (AAV) (reviewed by Naso et al., 2017). Recombinant episomal DNA delivered with the AAV does not integrate into the host DNA and can therefore not be transferred from one cell to another. The effect of gene therapy is likely to decline over time as transduced cells die through either natural turnover or pathological events. The first successful gene therapy trial for an NCL was performed in a CLN1 mouse model and led to reduced storage accumulation and increased brain weight and cortical thickness (Griffey et al., 2004). Since then, gene therapy has been performed in several animal models of NCLs, including CLN2 mice, CLN3 mice, CLN2 dogs, and CLN5 and CLN6 sheep yielding promising results (Haskell et al., 2003; Sondhi et al., 2014; Katz et al., 2015; Palmer et al., 2015; Mitchell, 2016; Mitchell et al., 2017). These have led to initial clinical trials in humans for CLN2 disease (Worgall et al., 2008), and more are currently underway (www.clinicaltrials.gov; NCT01161576, NCT01414985). The current gene therapy research programmes in ovine CLN5 and CLN6 models have also yielded promising results and a human trial for AAV mediated CLN6 gene therapy was initiated in 2016 (NCT02725580). An important advantage of gene therapy over enzyme replacement therapy is the reduced need for repetition of the therapy. However, there are questions about possible immune responses, especially in the case of repeated treatment, as well as vector safety and possible risks of overexpression of the exogenous gene that need to be addressed (reviewed by Sands & Davidson, 2006).

1.6 EXPERIMENTAL RATIONALE

The well-established ovine models of NCL have contributed greatly to NCL research over recent decades and current gene therapy trials are yielding promising results (Palmer et al., 2015; Mitchell, 2016; Mitchell et al., 2017). An advantage of large animal models for translational research is the capacity for longitudinal *in vivo* monitoring of disease progression in individual animals, reducing the numbers of animals required and providing insight into individual variation that needs to be anticipated in the human population (section 1.1). Longitudinal monitoring has been fairly limited in ovine NCL research, especially in the descriptions of neuropathological progression of the animals, which has been based largely on time point observations requiring sacrifice of animals. Although *in vivo* imaging through computed tomography (CT) has been utilised in ovine NCL research for over a decade, the focus has been mainly on time point averages of animal groups instead of individual longitudinal observations (Woods et al., 1993; Bell et al., 2005; Prof. David Palmer, personal communication). Other imaging techniques for the longitudinal *in vivo* monitoring of neuropathology in ovine NCL have had little investigation so far. One MRI study performed on CLN6 affected South Hampshire sheep (Sawiak et al., 2015) indicated the usefulness of this technique for observing the development of neuropathological events in individual sheep. However, the study was performed entirely on late-stage diseased animals, from 16 to 22 months of age, at which point the neuropathological changes are already well established (Oswald et al., 2005, 2008).

Recently, advances have been made within the longitudinal descriptions of behavioural changes, cognition and neurological status in ovine NCL (Mitchell, 2016). Some of these tests rely partly on the ability of animals to see but do not test vision alone. Some observations have been conducted on the development of retinal pathology (section 1.2.7), however currently no techniques for the longitudinal *in vivo* monitoring of retinal pathology in ovine NCL are established. Recent gene therapy trials that yielded promising results for the treatment of brain atrophy in the sheep NCL models, did not halt the retinal pathology (Mitchell, 2016; Mitchell et al., 2017).

To date, three active ovine models of NCL exist (sections 1.3.2.2; 1.4.2.2; 1.4.2.3). The CLN5 Borderdale and CLN6 South Hampshire models are well described in terms of neuropathology and behavioural changes (Oswald et al., 2005, 2008; Mitchell, 2016). Behavioural changes in the CLN6 Merino model are also well described, however the neuropathological cascade in this model is described in less detail than that it is in the two other models (Cook et al., 2002). To be able to utilise all three models fully and to compare their relative disease progression, neuropathology and treatment efficacy, all three models should be described to a similar level of intensity and the techniques for neuropathological assessment and longitudinal *in vivo* monitoring should be aligned.

1.6.1 Research aims and objectives

The aim of this study was to establish techniques for longitudinal *in vivo* monitoring that can be correlated with the progression of neuropathological events in all three ovine NCL models, both in the natural progression of the diseases and in trials of potential therapeutic regimes.

Initially there was a need to describe the neuropathology of the CLN6 Merino model using histology and immunohistochemistry, to provide a background of information similar to that which has been developed for the CLN6 South Hampshire and the CLN5 Borderdale models (Oswald et al., 2005, 2008; Mitchell, 2016). This enabled all three sheep models to have a standard base for comparison.

Secondly, longitudinal *in vivo* neuroimaging, using both CT and MRI, was employed to determine its utility as a monitoring tool in the different models. Standardised techniques for CT scanning were established for the CLN6 South Hampshire and the CLN5 Borderdale models and MRI scanning was explored in pilot studies involving all three sheep models. To monitor the progression of blindness, ERG was used for the longitudinal *in vivo* monitoring of retinal pathology in the CLN6 South Hampshire and CLN5 Borderdale models.

Finally, the usefulness of these monitoring techniques for assessing the efficacy of experimental therapeutic protocols was explored in the CLN5 Borderdale model.

2 GENERAL METHODS

2.1 ANIMALS

2.1.1 Breeding regimes

The sheep described in this study are part of the ovine NCL research flocks that are maintained at Lincoln University and the University of Sydney. The first CLN6 flock was established after the description of the disease in South Hampshire sheep in 1976 (Jolly & West, 1976), and the second one was discovered in 1997 in Merino sheep (Tammen et al., 2001). The CLN5 flock was established after the discovery of NCL in a group of Borderdale sheep in 2002 (Jolly et al., 2002). The South Hampshire and the Borderdale flocks are maintained through mating of heterozygous ewes with homozygous affected rams, which results in a 1:1 ratio of heterozygous and affected offspring born each year. Throughout the maintenance of the two flocks, cross breeding of affected rams with wildtype ewes of other breeds (Friesian, Finn and Coopworth) has been conducted to introduce new genetic material and thereby guarantee genetic diversity and improve sheep characteristics such as fertility, mothering ability and handling behaviour. This has resulted in obligate heterozygous offspring from which the ewes have been included in the subsequent breeding program. The CLN6 Merino research flock is maintained by mating of heterozygous parent animals which results in a 2:1:1 ratio of heterozygous, normal, and affected offspring.

2.1.2 Genotyping

Causative mutations for all the ovine NCL models have been identified (sections 1.3.3 and 1.4.3). For the CLN6 South Hampshire and CLN5 Borderdale genotyping, genomic DNA (gDNA) was extracted from Whatman FTA cards (Whatman, Brentford, Middlessex, UK) or from EDTA blood samples using Quick-gDNA Miniprep extraction kits (Zymo Research Corp., Irvine, CA, USA). The CLN6 South Hampshire genotyping is based on a gene polymorphism (c.822G>A) used as an indirect disease marker, which is located on the ovine *CLN6* gene, 111 bp downstream from the 5' end of exon 7 (Tammen et al., 2006). This leads to a change in the restriction site for the enzyme *Hae*II, depending on whether the third base of a triplet coding for alanine is either A or G. The South Hampshire research flock is configured so that all affected animals are AA, all normal animals are GG and all carriers are AG. Based on this, all offspring produced in the South Hampshire flock were genotyped by polymerase chain reaction (PCR) amplification from gDNA, enzyme cleavage and agarose gel separation (Tammen et al., 2006). This method has produced reliable results over 15 years with over 900 sheep. However, when crossbreeding is carried out to introduce new genetic material into the

research flock, it has to be borne in mind that screening of other breeds has shown that the A allele is not uncommon in wildtype animals (Tammen et al., 2006).

The disease causing mutation in the CLN5 Borderdale flock is a single nucleotide substitution at a consensus splice site (c.571+1G>A), which leads to excision of exon 3 (Frugier et al., 2008). gDNA was extracted as described above and amplified through PCR with primers in exon 3 and intron 3 resulting in a 538 bp product. This was then sequenced at the Lincoln University Sequencing Facility on an Applied Biosystems 3130cl Gene Analyser (Applied Biosystems, Foster City, CA, USA).

The method for genotyping of CLN6 Merino sheep is based on an alteration of the cleavage site for the restriction enzyme *HaeIII* enabled by the disease causing single nucleotide substitution (c.184C>T) and is described in detail (Tammen et al., 2006). In brief, gDNA is extracted from EDTA blood samples using Qiagen DNeasy blood and tissue kit (Qiagen, Hilden, Germany) and amplified through PCR with primers in exon 2. The resulting 151 bp products are digested with *HaeIII* (New England Biolabs, Ipswich, MA, USA) and separated on agarose gels. The normal PCR amplicon is cleaved to produce a 50 bp fragment and a 101 bp fragment, but the 151 bp affected gene product remains un-cleaved. Heterozygous carriers have all three products (Tammen et al., 2006).

2.2 STATISTICS

All statistical analyses were performed in Microsoft Excel 2013 (Microsoft Corp., Seattle, WA, USA) and GenStat for Windows 16th Edition (VSN International 2011, Hemel Hempstead, UK). For the neuropathological studies, means and standard errors of the mean (SEM) were calculated for each set of measurements for each animal. The means were used to compare affected, normal and treated sheep. Depending on study design, the appropriate type of analysis of variance (ANOVA) was used, i.e. one way, two way or repeated measure ANOVA. Where sample sizes were too small or repeats were too inconsistent to allow for the use of ANOVAs, results were grouped across all ages and Student's *t*-tests were performed to compare groups. Results were regarded as significant where $P \leq 0.05$. The magnitude of effects were expressed either as percentage of normal or by using Cohen's *d* as measure of effect size. These were regarded as follows: 0.2 = small; 0.5 = medium, 0.8 = large; 1.3 = very large.

Cohen's *d* was calculated as:

$$Cohen's\ d = \frac{(\bar{x}_1 - \bar{x}_2)}{S_{pooled}}$$

Where the pooled standard deviation was calculated as:

$$S_{pooled} = \sqrt{\frac{(n_1 - 1)s_1^2 + (n_2 - 1)s_2^2}{n_1 + n_2 - 2}}$$

3 NEUROPATHOLOGY IN CLN6 AFFECTED MERINO SHEEP

3.1 INTRODUCTION

Neuropathological studies of human NCLs are limited and mainly based on biopsy and *post mortem* findings, therefore do not describe the entire brain or development of neuropathology systematically. Main findings from these samples include autofluorescent storage bodies, progressive neuronal loss, astrocytosis and macrophage infiltration (Haltia, 2003; Jadav et al., 2014). Using the sheep models to investigate neuropathology at different time points will increase the understanding of the pathologic cascade and help identifying time windows and possible starting points for therapies.

Detailed studies regarding the natural history of ovine NCL have been carried out in the CLN6 South Hampshire model and the CLN5 Borderdale model. The general sequence of clinical and neuropathological events in the two models is strikingly similar, with only a slight difference in the time of onset, where CLN5 affected animals show more pronounced neuropathological changes earlier than CLN6 affected South Hampshire sheep (Oswald et al., 2005; Kay et al., 2006; Mitchell, 2016).

Another form of ovine CLN6 deficiency disease has been described in Merino sheep (Tammen et al., 2001, 2006; Cook et al., 2002). The genetic cause for the CLN6 disease in these is remarkably different to that of the CLN6 South Hampshire sheep, as the disease causing mutation in the Merino sheep is a (c.184C>T) missense mutation leading to a single amino acid change (p.Arg62Cys) whereas the one in South Hampshire sheep is a 402 bp deletion and 1 bp insertion (g.-251_+150del and g.+150_151insC) leading to the deletion of some 5'UTR, the ATG start codon and the whole of exon 1 (Tammen et al., 2006; Mohd Ismail, 2014). However, preliminary natural history descriptions have shown that initial clinical signs in CLN6 Merino sheep can be detected from between 7 and 12 months of age and that the macroscopic and microscopic changes resemble those of both the CLN5 Borderdale sheep and the CLN6 South Hampshire sheep at end-stage disease (Cook et al., 2002).

To date, 71 disease causing mutations of the *CLN6* gene are known in humans (<http://www.ucl.ac.uk/ncl/CLN6mutationtable.htm>) and 47 of these result in variant late infantile NCL (vLINCL). The remainder cause type A and B forms of Kufs disease, as well as other forms of adult NCL, a teenage NCL and a cerebellar ataxia without blindness (<http://www.ucl.ac.uk/ncl/CLN6mutationtable.htm>). Both known forms of ovine CLN6 disease (Merino and South Hampshire) have been classified as models for vLINCL (Tammen et al., 2001; Cook

et al., 2002). Nevertheless, in the light of the wide range of mutations leading to human vLINCL it is important to investigate similarities and differences between these two ovine forms of CLN6 deficiency disease.

3.2 AIMS AND OBJECTIVES

The primary aim of this study was to describe the neuropathology of ovine CLN6 disease in Merino sheep so this form of ovine NCL could be compared to the two other known forms. To achieve this, the investigations on brains of CLN6 affected Merino sheep and unaffected controls reflected the work that had been carried out previously with CLN5 Borderdale sheep and CLN6 South Hampshire sheep. The following themes were investigated:

- gross pathological changes and brain atrophy
- cortical thinning and changes in cellular architecture
- white matter changes
- neuroinflammation
- neurogenesis
- expression of the endogenous CLN5 and CLN6 proteins
- accumulation of fluorescent storage material

3.3 MATERIALS AND METHODS

3.3.1 Tissue collection

Brains from 8 CLN6 affected (*CLN6*^{-/-}) Merino sheep, both male and female, and from 5 unaffected controls (both *CLN6*^{+/-} and *CLN6*^{+/+}) were included in the study (**Table 3.1**). The brains were collected at Sydney University and at Lincoln University between the years 2008 to 2015. For euthanasia, sheep were either anaesthetised by intravenous (IV) injection of a mixture of 0.5 mg/kg life weight (LW) diazepam and 5 mg/kg LW ketamine, combined in the same syringe, or stunned using a captive bolt device between vertebrae C1 and C2. Anaesthesia or stunning was followed by immediate exsanguination and formalin fixation of the brain. While most brains were fixed by perfusion and removed from the head afterwards, several brains were removed immediately after exsanguination and fixed by immersion in 10% formalin in 0.9% saline solution at pH 7.4. Perfusion fixation and tissue preparation was performed using the method described by Oswald et al. (2005). Using a gravity flow system, blood was flushed from the head through one of the carotid arteries using 0.9% saline solution at 37 °C. Once all blood was removed, the heads were perfused using approximately 500 ml 10% formalin in 0.9% saline solution at pH 7.4, 37° C. Following perfusion fixation, the skulls

were opened and the brains removed intact. The medulla oblongata were severed transversely at a point perpendicular to the caudal margin of the cerebellum and the brains were weighed. The brains were bisected along the sagittal midline and kept in 10% formalin in 0.9% saline solution for one week after collection. Thereafter, the cerebral hemispheres were placed in an equilibration solution consisting of 10% ethylene glycol and 20% sucrose in phosphate buffered saline solution (PBS) at 4 °C for up to one week and then stored at -80 °C until sectioning. Cryosectioning was performed on a freezing sliding microtome (MICROM International, Walldorf, Germany). Consecutive sagittal 50 µm sections were cut through the mediolateral extent of the hemispheres. The sections were individually placed into the wells of a 96-well plate containing cryoprotectant (30% ethylene glycol, 15% sucrose and 0.05% sodium azide in PBS, pH 7.4) and stored at -20 °C until further processing. Following the definitions provided by Oswald et al. (2005), sagittal levels 1 – 5 were defined during cryosectioning (**Figure 3.1**). Different brain regions of interest can be identified on different levels (**Figure 3.1** and **Table 3.2**).

Table 3.1 Summary of brains available at each age for histology and immunohistochemistry

The experiments were: Nissl staining for cortical thickness measurements **Nissl**; Luxol fast blue staining for measurements of the corpus callosum **LFB**, glial fibrillary acidic protein to detect astrocytes **GFAP**; α-D-galactose specific isolectin IB4 from *Griffonia simplicifolia* to detect microglia **GSB4**; Polysialylated-neural cell adhesion molecule to detect neurogenesis **PSA-NCAM**; and detection of autofluorescent storage bodies **SB**. Controls were both unaffected heterozygous (*CLN6^{+/-}*) and other normal (*CLN6^{+/+}*) sheep.

Age	Genotype	Staining							
		Nissl	LFB	GFAP	GSB4	PSA-NCAM	SB	CLN5	CLN6
≤2	Affected	-	-	-	-	-	-	1	1
	Control	-	-	-	-	-	-	1	1
7	Affected	2	2	2	2	2	1	2	2
	Control	2	1	1	1	1	1	2	2
13	Affected	2	2	2	2	2	2	2	2
	Control	2	2	2	2	2	2	2	2
16	Affected	2	2	2	1	2	2	2	2
	Control	1	1	1	1	1	1	3	3
19	Affected	2	2	2	2	2	2	2	2
	Control	1	1	1	1	2	1	-	-

Table 3.2 Regions of interest in the brain and sagittal levels on which the regions can be found

Parieto-occipital cortex **POC**, lateral geniculate nucleus **LGN**, entorhinal cortex **Ent**, somatosensory cortex **S1**, hippocampal formation **HP**, frontal association cortex **FC**, occipital white matter **Occ WM**, primary visual cortex **V1**, primary motor cortex **M1**, caudate nucleus **CN**, corpus callosum **Cc**, cerebellum **Cer**.

	POC	LGN	ENT	S1	HP	FC	Occ WM	V1	M1	CN	Cc	Cer
Level 2	*	*	*									
Level 3				*								
Level 4					*	*	*					*
Level 5								*	*	*	*	*

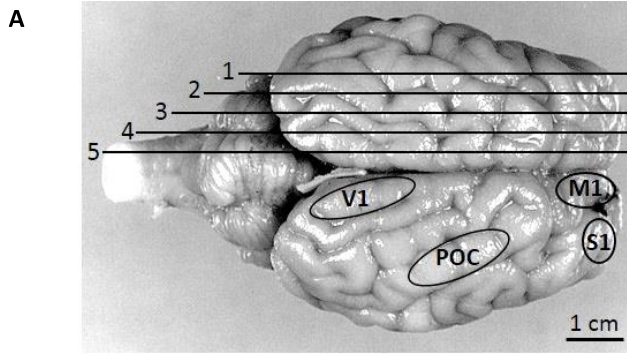

Figure 3.1 Anatomy of the normal sheep brain

(adapted from Oswald et al., 2005)

A) Dorsal view of a brain from a one year-old sheep. Lines representing location of sagittal levels 1-5.

B) Representative images of sagittal levels 2-5 with regions of interest indicated.



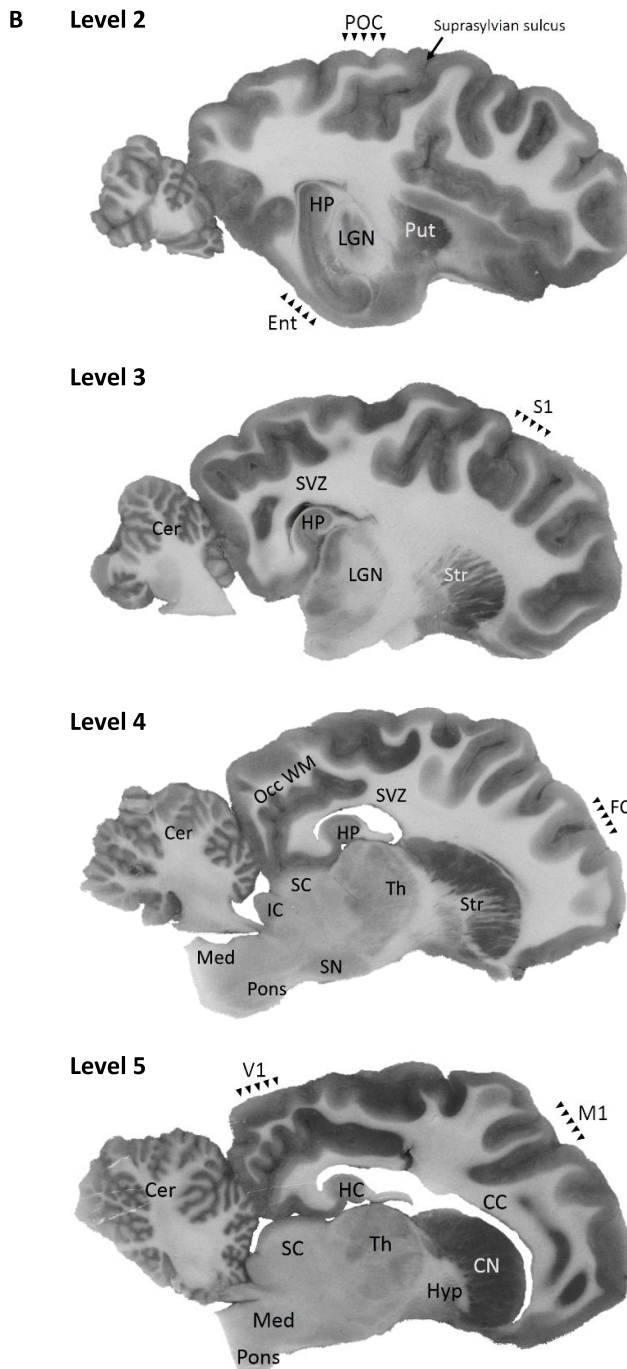

Abbreviations: **Cc** corpus callosum; **Cer** cerebellum; **CN** caudate nucleus; **Ent** entorhinal cortex; **FC** frontal association cortex; **HP** hippocampal formation; **Hyp** hypothalamus; **IC** inferior colliculus; **LGN** lateral geniculate nucleus; **M1** primary motor cortex; **Med** medulla oblongata; **Occ WM** occipital white matter; **POC** parieto-occipital cortex; **Put** putamen; **S1** somatosensory cortex; **SC** superior colliculus; **SN** substantia nigra; **Str** striatum; **SVZ** subventricular zone; **Th** thalamus; **V1** primary visual cortex.

3.3.2 Histology

3.3.2.1 *Nissl staining*

Sections from sagittal levels 2-5 were mounted on glass slides using a chrome alum mounting solution (0.5% gelatine, 0.05% chrome potassium sulphate ($\text{CrK}(\text{SO}_4)_2 \cdot 12\text{H}_2\text{O}$) and 0.05% sodium azide (NaN_3) in water) and air-dried overnight. Sections were dehydrated through a series of increasing ethanol concentrations and cleared with xylene. The sections were then rehydrated through a series of decreasing ethanol concentrations, washed in water and incubated in pre-warmed Nissl solution (0.05% cresyl violet acetate, Sigma C5042, Sigma-Aldrich, St. Louis, MO, USA; 0.05% acetic acid in water) at 37 °C for 10 min. Thereafter sections were washed in water, dehydrated through the ethanol gradient, cleared with xylene and coverslipped in p-xylene-bis(pyridinium bromide) (DPX, BDH, Poole, England).

3.3.2.2 *Luxol fast blue*

Sections from sagittal levels 4 and 5 were kept in individual wells of 6-well plates, were washed in water, dehydrated through an increasing ethanol gradient and incubated in Luxol fast blue (LFB) solution (0.1% Solvent Blue 38, Sigma-Aldrich, St. Louis, MO, USA; in 95% ethanol) at 40 °C overnight. Sections were then rinsed in 95% ethanol, rehydrated through a series of decreasing ethanol concentrations and finally rinsed in water. Sections were de-stained in 0.05% lithium carbonate (LiCO_3) for 3 min, rinsed twice with 70% ethanol and flooded with water. Finally, sections were mounted in 1:1 glycerol in water, air-dried briefly, coverslipped with glycerol, pressed for up to 7 days and sealed with nitrocellulose (nail polish).

For detection of auto-fluorescent storage bodies, level 5 sections were mounted on glass slides in chrome-alum solution, air-dried, coverslipped in glycerol, pressed and sealed as above.

3.3.3 Immunohistochemistry

All immunohistochemistry was based on an avidin-biotin amplification system and 0.05% (0.5 mg/ml) 3, 3'-diaminobenzidine (DAB; D5637; Sigma-Aldrich) and 0.01% H_2O_2 in PBS was used to visualize staining. The following primary antibodies were used (**Table 3.3**): rabbit anti-cow glial fibrillary acidic protein (GFAP, 1:5000, Z0334, polyclonal; Dako, Ely, England) to detect astrocytes; rabbit anti-sheep CLN5 and CLN6 (1:500, polyclonal; Dr Stephanie Hughes, University of Otago, Dunedin, New Zealand) to detect the endogenous proteins; α -D-galactose specific isolectin IB4 from *Griffonia simplicifolia* (GSB4, biotinylated, 1:500; B-1205; Vector Laboratories, Burlingame, CA, USA) to detect microglia and mouse anti-polysialylated-neural cell adhesion molecule (PSA-NCAM, 1:1000; MAB5324, monoclonal; Chemicon, Temecula, CA, USA) to indicate neurogenesis and migrating

neurons. Secondary antibodies used were (**Table 3.3**): biotinylated goat anti-rabbit IgG (1:1000; B7389; Sigma-Aldrich) for GFAP, CLN5 and CLN6 and affinity purified biotin-conjugated IgM (1:500; AP500B; Chemicon) for PSA-NCAM. All antibodies were diluted in 10% normal goat serum (NGS, Life Technologies NZ Ltd, Auckland, NZ) in PBS containing 0.3% Triton-X (PBST).

All immunohistochemistry was carried out on free-floating cryosections in 6-well plates on a rocking platform, with a volume of 3 ml of each solution in each well. All sections belonging to the same experiment were processed simultaneously. Sagittal levels used for each experiment were: GFAP and GSB4: levels 2, 4, and 5; CLN5 and CLN6: level 4 and PSA-NCAM: level 5. Sections were washed in PBS prior to the experiment to remove all residual cryoprotectant and each step was followed by three PBS washes. Endogenous peroxidase activity was quenched with either 1% H₂O₂ in PBS (CLN5, CLN6, GFAP, PSA-NCAM) or with 1% H₂O₂ in 50% MeOH in PBS (GSB4) for 30 min at room temperature. Thereafter the sections were blocked in 15% NGS in PBST for at least 60 min prior to incubation with the appropriate primary antibody overnight at 4 °C. After this, sections were incubated with the corresponding secondary antibody for 2 h, and then with ExtrAvidin horseradish peroxidase (HRP, 1:1000, E-2886, Sigma-Aldrich) in PBST for 2 h. Staining was visualized through incubation with DAB for a standardized length of time (**Table 3.3**). The DAB reaction was stopped by applying ice-cold PBS to the wells. After the final set of washes, the sections were mounted on glass slides using the same chrome alum mounting solution as used for histology, air-dried overnight, dehydrated in 100% ethanol, cleared in xylene and coverslipped with DPX.

Table 3.3: Primary and secondary antibodies and standard DAB incubation times

	Primary antibodies			Secondary antibodies, biotinylated			DAB incubation time
	Supplier	Dilution	Host (1°)	Host (2°)	Supplier	Dilution	
CLN5	University of Otago	1:500	Rabbit	Goat	Sigma	1:1000	7 min
CLN6	University of Otago	1:500	Rabbit	Goat	Sigma	1:1000	7 min
GFAP	Dako	1:5000	Rabbit	Goat	Sigma	1:1000	7 min
GSB4	Vector	1:500					5 min
PSA-NCAM	Chemicon	1:1000	Mouse	Rabbit	Chemicon	1:500	3 min

3.3.4 Microscopy

All microscopy and imaging was carried out on a Nikon Eclipse 50i microscope with a Nikon Digital Sight DSFi1 camera using NIS-Elements Software (Nikon Instruments Inc., Tokyo, Japan). Cortical thicknesses of the following regions were measured perpendicular to the surface from the pia to the boundary between grey and white matter on Nissl stained sections using the x4 microscope lens: primary visual cortex, primary motor cortex, frontal association cortex, somatosensory cortex, parieto-occipital cortex, entorhinal cortex and cerebellum. The thickness of the corpus callosum was measured in the same manner on LFB stained sections. At least 25 measurements were obtained for each region.

GFAP and GSB4 stained sections were evaluated for staining intensity of the different cortical layers in the primary visual cortex, motor cortex and parieto-occipital cortex as well as in the lateral geniculate nucleus, the hippocampus, the caudate nucleus and the occipital white matter. All images were taken through the x20 lens at fixed microscope settings for each experiment. From each cortical layer five images were taken containing cortical levels I-III and another five images were taken containing levels IV-VI. Five images were also obtained from each non-cortical region. The images were then analysed in ImageJ 1.51a (National Institutes of Health, Bethesda, MD, USA), using the colour thresholding function to determine the percentage of DAB staining in each image.

PSA-NCAM sections were analysed in a descriptive manner.

Cell counts were performed in the hilus of the hippocampus on CLN5 and CLN6 stained sections using the x20 lens. Stained cells were counted in 5 fields of view (FOV) for each animal. Cell counts were compared between *CLN6^{-/-}*, *CLN6^{+/-}* and *CLN6^{+/+}* animals.

Fluorescent microscopy of storage material was performed on unstained sections using a 450-490 nm excitation/510 nm emission filter. Digital photographs were obtained from 5 FOV of the cerebellum, caudate nucleus, primary motor cortex and primary visual cortex from each animal. The images were then analysed in ImageJ 1.51a (National Institutes of Health, Bethesda, MD, USA), using the colour thresholding function to determine the percentage of fluorescence in each image.

3.3.5 Brain weight data

Brain weights were recorded when the brains were collected for neuropathological analysis. Additional recordings of brain weights of *CLN6^{-/-}* Merino sheep and unaffected control animals at *post mortem* examination are included (courtesy Assoc. Prof Imke Tammen and Dr Nadia Mitchell). These brains were collected in a similar matter as for neuropathology.

3.3.6 Statistical analyses

Means and SEM were calculated from each set of measurements for each animal (% area stained, cortical and corpus callosum measures, number of stained cells). Student's *t*-tests were performed to test each region separately for the effect of genotype. Two-way ANOVA were performed to test for the effects of genotype, brain region and upper and lower cortical layers where appropriate. $P \leq 0.05$ was regarded as significant.

3.4 RESULTS

3.4.1 Brain weights and general development

Brains of normal control sheep grew steadily from birth, reaching a mature weight of $121 \pm 3 \text{ g}$ ($n = 17$) at 18 to 20 months of age. The earliest age when brain weights were available was 3 – 4 months. Already at this age, the brain weight of affected animals was reduced compared with unaffected control animals (Table 3.4). The loss of brain mass in these animals continued, and at 12 months the brain weight of affected animals was reduced to 68% of that of controls. At end-stage disease, around 18 – 20 months of age, it was only 52% of that of controls. Only one brain weight of an animal over 20 months was recorded, and its brain mass was less than half of that of controls (Table 3.4).

Table 3.4 Mean brain weights of affected and control sheep at different ages

Mean formalin fixed brain weight \pm SEM of *CLN6*^{-/-} sheep and controls (*CLN6*^{+/-} and *CLN6*^{+/+}) grouped by age. No brains were available to be analysed at those ages where values are missing. Percentages are the ratio of affected to control weights.

Age group (months)	Control (g)	Affected (g)	Affected/Control
3 – 4	90 ± 2 ($n = 4$)	73 ± 4 ($n = 3$)	82%
7 – 9	101 ± 4 ($n = 5$)	84 ± 10 ($n = 3$)	84%
10 – 12	102 ($n = 1$)	69 ± 3 ($n = 4$)	68%
13 – 14	113 ± 4 ($n = 2$)	70 ± 4 ($n = 5$)	62%
16 – 17	-	72 ± 6 ($n = 4$)	-
18 – 20	121 ± 3 ($n = 17$)	62 ± 2 ($n = 8$)	52%
Over 20	-	57 ± 4 ($n = 7$)	-

3.4.2 Cortical thinning

Cortical thicknesses were measured on Nissl stained sections. No cortical thinning was seen in control animals and the development of cortical thickness largely followed the increase in brain weight, whereas in affected animals cortical thinning was apparent in all regions except the cerebellum compared with controls (Figure 3.2) ($P < 0.05$). Most severe thinning was seen in the parieto-occipital and primary visual cortices, which were reduced to 35% and 41% respectively of those of normal brains at 19 months of age. Least affected were the somatosensory and primary motor cortices, which were reduced to 61% and 76% respectively compared with normal cortices at 19 months. Cortical thinning was obvious on macroscopic examination of sagittal sections (Figure 3.3) and microscopic examination revealed that the atrophy could be observed in most cortices by 7 months, and loss of cytoarchitecture and layer definition was observable in the primary visual cortex at 13 months of age and reached the motor cortex by end-stage disease at 19 months (Figure 3.3). However, layer V pyramidal cells could still be identified at end-stage disease. Accumulation of cellular aggregates at the layer I/II boundary in the primary visual cortex was evident early, at 7

months of age, when a few aggregates could be found. From this age on the abundance of aggregates increased and was substantial in the primary visual cortex at 19 months of age (**Figure 3.3, B**). Cellular aggregates were also present in the parieto-occipital cortex at 13 months, in the frontal association cortex at 16 months and in all cortices that were investigated besides the entorhinal cortex at 19 months.

There was no evidence of atrophy in subcortical structures and cerebellum.



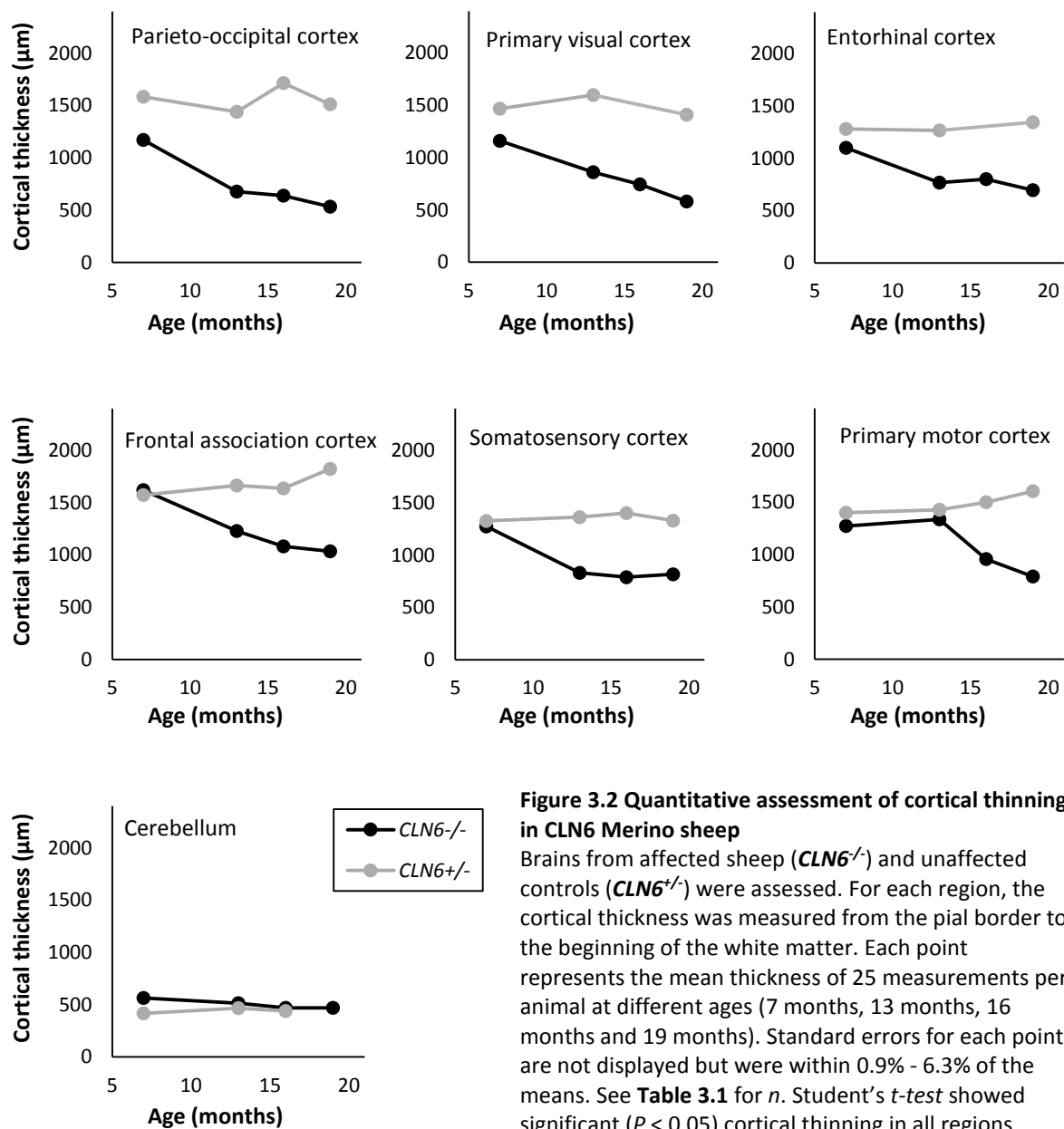

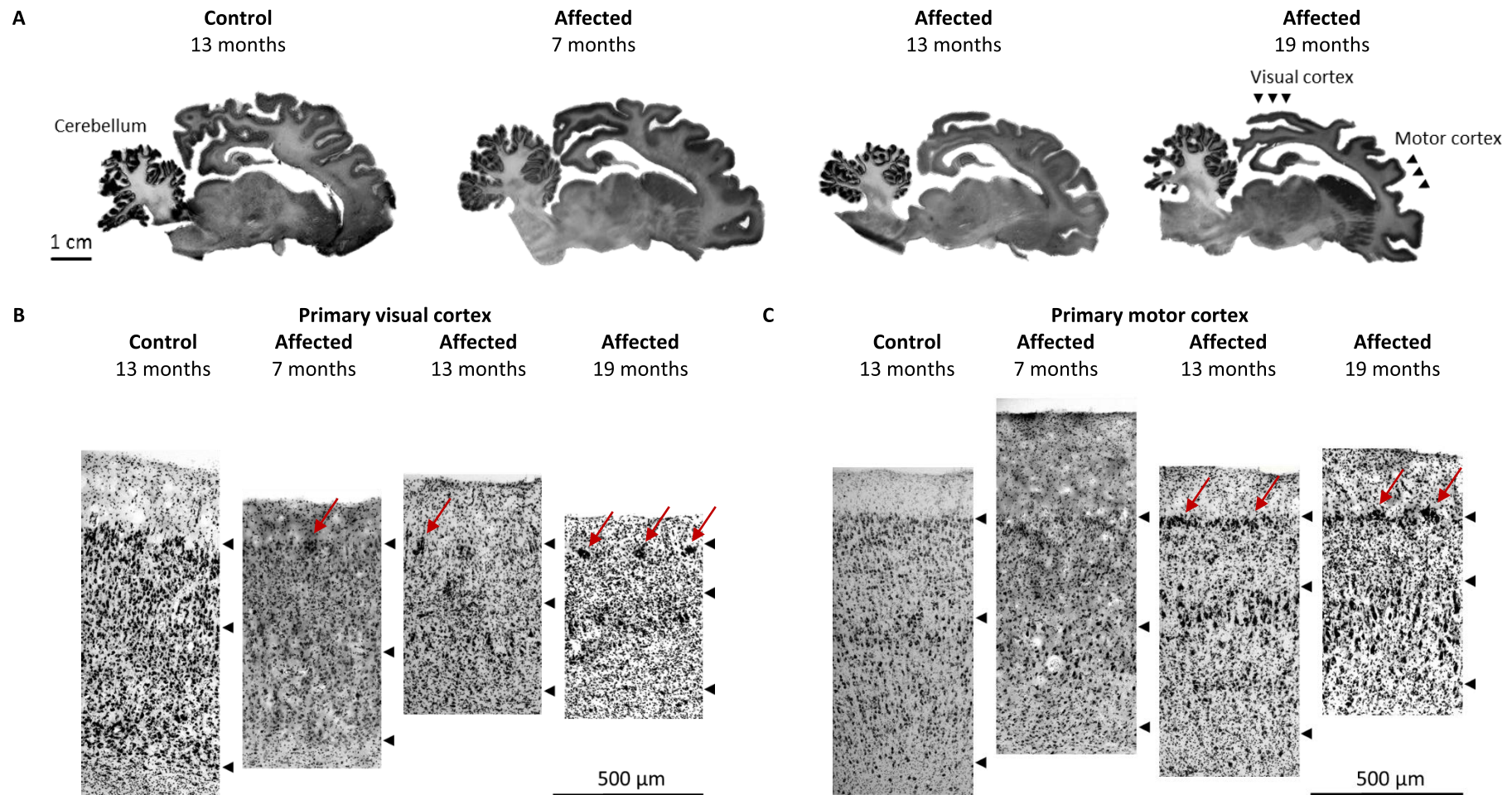

Figure 3.3 Cortical atrophy in *CLN6*^{-/-} Merino sheep

A) Nissl stained sagittal sections (Level 5) of *CLN6*^{-/-} sheep, showing gross atrophy of the cerebral cortex, which is already visible at 13 months and pronounced at 19 months compared with control animals. The primary visual cortex is especially affected, and the primary motor cortex is also atrophied at the end-stage of the disease. The cerebellum is relatively spared of atrophy. **B)** and **C)** Microscopic comparison of the primary visual and motor cortices of *CLN6*^{-/-} animals and of a heterozygous control. Both the thickness and the organisation of the primary visual cortex is affected earlier and to greater extent compared with the primary motor cortex. Formation of cellular aggregates (red arrows) is already evident in the primary visual cortex at 7 months and is pronounced at 19 months in both cortices. Black arrows: upper arrows mark the layer I/II boundary, the middle arrows indicate layer IV and the lower arrows mark the later VI/white matter boundary.

3.4.3 White matter changes

To investigate the effects of disease on white matter, measurements of the thickness of the corpus callosum were performed on LFB stained sections. The thicknesses of the corpus callosum of normal animals increased steadily reaching their maximum ($1077 \mu\text{m} \pm 30 \mu\text{m}$) between 15 and 18 months of age. Those of affected animals were normal at 7 months of age, but were reduced to approximately 60% of normal at 13 months of age and remained relatively stable ($658 \mu\text{m} \pm 66 \mu\text{m}$) throughout the consecutive ages. This difference was significant when compared across all ages after the thinning was observed ($P < 0.01$). See **Table 3.1** for n .

3.4.4 Glial activation

3.4.4.1 Activated astrocytes

GFAP is a marker for activated astrocytes which are a defining feature of neuroinflammation. After immunohistochemical staining for GFAP, thresholding analysis was performed to quantify the astrocytic activation in CLN6 affected animals and controls. A low amount of GFAP staining was seen along the pial surface in control animals of all ages as well as throughout the grey matter and to a greater degree in the white matter, with quiescent astrocytes showing stellate morphology (**Figure 3.4**). When compared across all ages, brains from affected animals had increased astrogliosis in all regions except the caudate nucleus compared with controls ($P < 0.05$) (**Figure 3.5**). The astrocytes present in the affected animals were hypertrophic and formed a dense network in the cortical layers, spreading from the outer layers (I-III) to the lower layers (IV-VI) with disease progression (**Figure 3.4**). When comparing the stained area in the different regions across all ages in affected animals only, the parieto-occipital (POC) and primary visual (V1) cortices had the highest amount of staining (POC: $25.2\% \pm 3.7\%$; V1: $24.5\% \pm 5.2\%$), followed in frequency by the primary motor cortex (M1: $17.4\% \pm 5.7\%$) (**Figure 3.5**). The areas stained in the subcortical regions such as the caudate nucleus (CN) and the lateral geniculate nucleus (LGN) were significantly smaller ($P < 0.001$) than in the cortical regions (CN: $4.0\% \pm 2.3\%$; LGN: $5.2\% \pm 2.2\%$) (**Figure 3.5**). The areas stained in the hippocampus and occipital white matter were $14.3\% \pm 3\%$ and $14.8\% \pm 3.5\%$. For the areas stained in the cortical layers I-III and IV-VI, the only region in which a difference was found was the parieto-occipital cortex, where the area stained in the upper layers (I-III: $30.6\% \pm 3.6\%$) was significantly greater than in the lower layers (IV-VI: $19.8\% \pm 4.2\%$) ($P < 0.05$) (**Figure 3.5**).

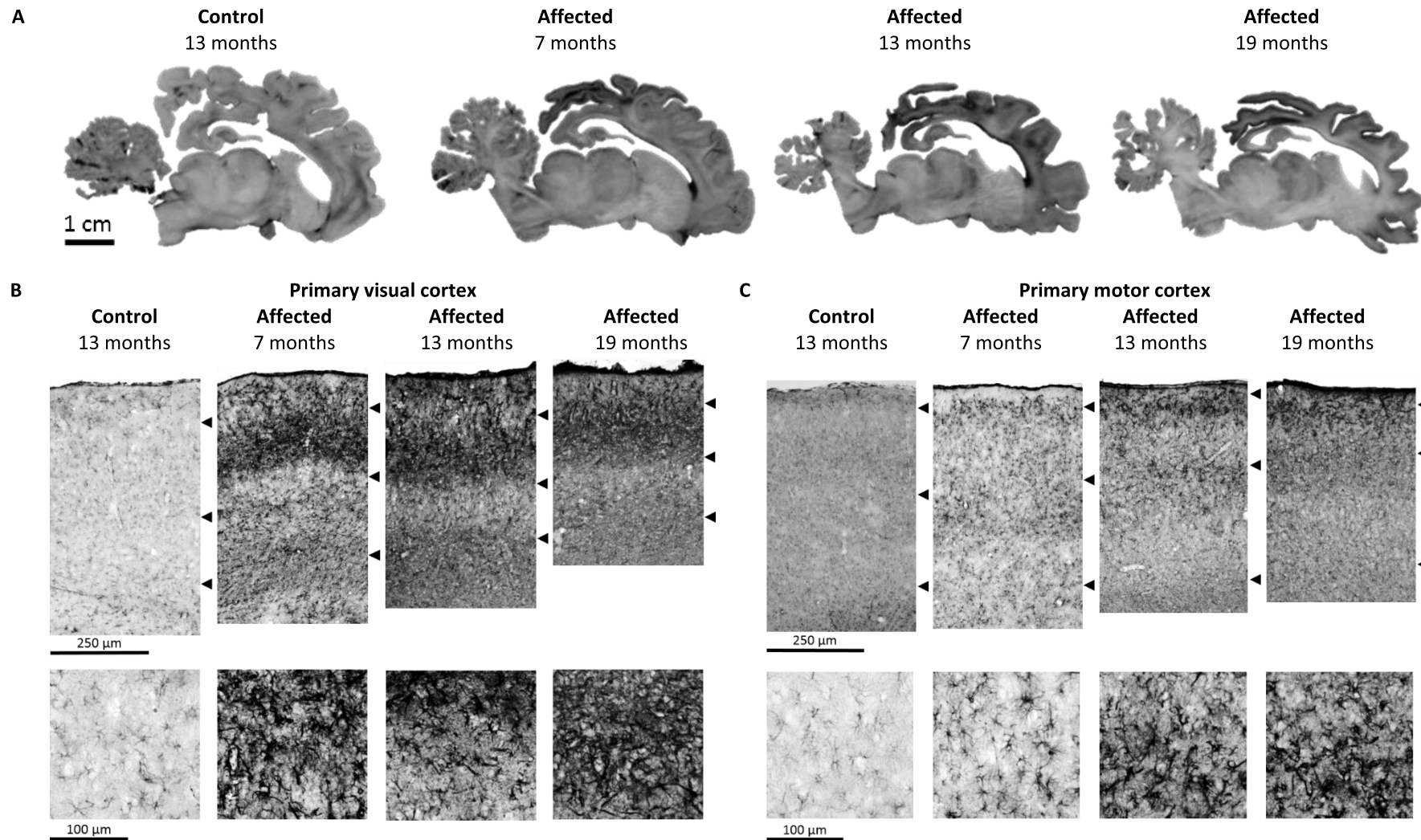

Figure 3.4 GFAP expression in *CLN6*^{-/-} Merino sheep

A) GFAP stained sagittal brain sections (level 5) of *CLN6* affected animals at different ages and an unaffected control. Note the increased activation of astrocytes at 7 months compared with the 13 month-old control. Subcortical regions of affected brains were relatively spared at all ages. **B)** and **C)** GFAP expression in the *CLN6* affected primary visual and motor cortices at 7, 13 and 19 months and an unaffected control at 13 months. Marked astrocytosis is present in the affected primary visual cortex at 7 months, and the affected primary motor cortex by 13 months. The upper arrows mark the layer I/II boundary, the middle arrows indicate layer IV and the lower arrows mark the later VI/WM boundary. Bottom row shows x20 magnification of layer II.

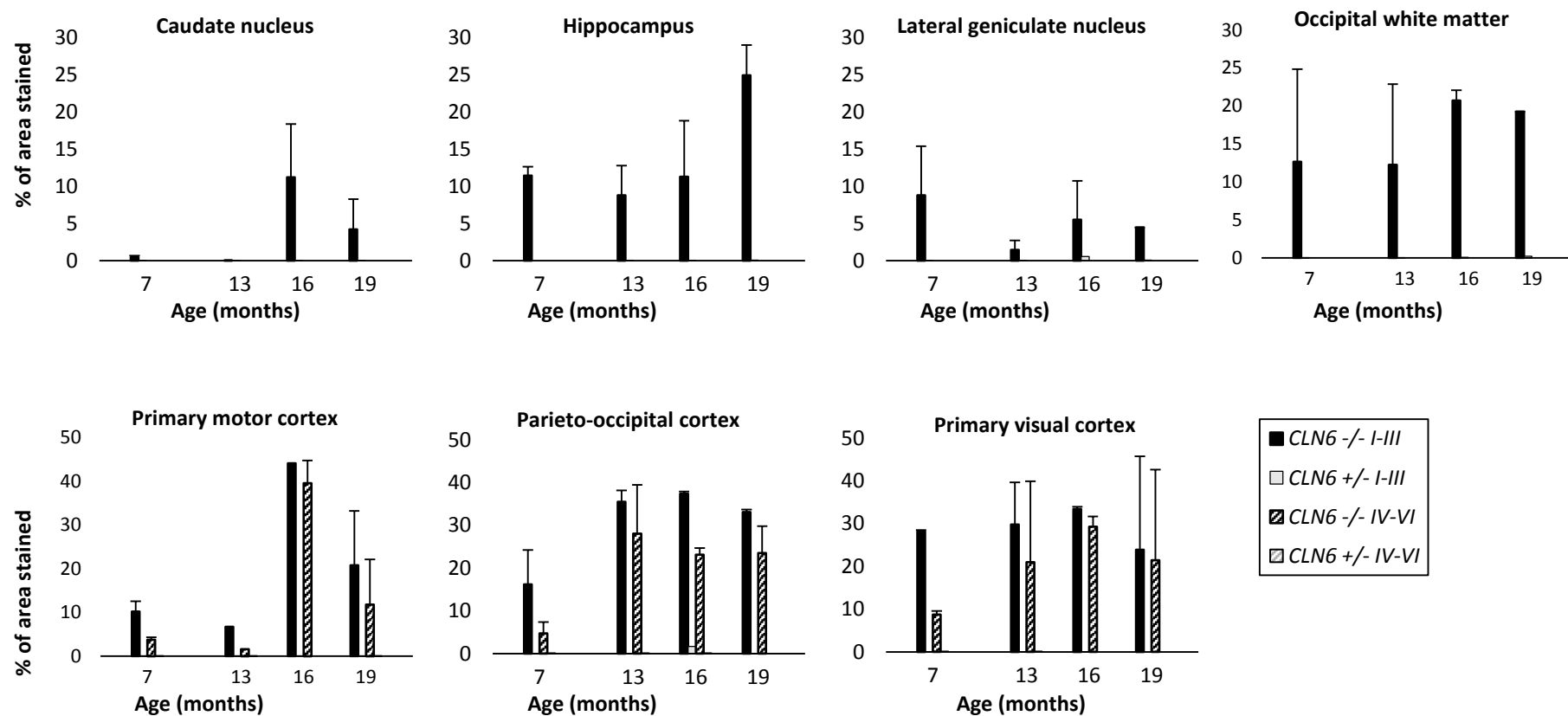

Figure 3.5 Astrocytic activation in brains of CLN6 affected Merino sheep and unaffected control animals

Quantitative thresholding of percentage of area stained after GFAP immunostaining of sagittal sections of brains at different ages expressed as mean percentage of areas stained in 5 fields of view for each animal for each region. Error bars represent standard error of the mean where $n \geq 2$. See **Table 3.1** for n . Results of the primary motor cortex, parieto-occipital cortex and primary visual cortex were analysed separately for both upper (I-III) and lower (IV-VI) laminae.

3.4.4.2 Microglia

GSB4 is a marker for activated microglia and thus for neuroinflammation. Thresholding analysis was performed to quantify microglial activation that was revealed by immunohistochemical staining with GSB4 of sagittal brain sections from CLN6 affected animals and unaffected controls at different ages. No activation of microglia was seen in the control animals at any of the ages (**Figure 3.6**). At all ages, brains from affected animals had increased microglial activation in all cortical regions, the occipital white matter and the lateral geniculate nucleus, but not in the caudate nucleus and hippocampus compared with controls ($P < 0.05$). The microglia present in the affected animals at 7 months of age were confined to hypertrophic clusters, mainly located in the outer cortical laminae (I-III) (**Figure 3.7**). By 13 months of age two distinct bands of activated cells were obvious, spanning most of the cortical mantle though layers II-III and V-VI (**Figure 3.7**). These bands became denser and less distinguishable as the disease progressed and the loss of layer definition described earlier occurred. No difference were observed in the staining density in upper and lower cortical layers in any of the regions ($P > 0.05$).

3.4.5 Neurogenesis

The extent of neurogenesis was investigated through immunohistochemical staining with PSA-NCAM, which is a marker for developing and migrating neurons. Some degree of neurogenesis was observed in the 7 month-old control but this was reduced in older control sheep. In contrast, the affected animals showed increased staining with PSA-NCAM over time, indicating ongoing neurogenesis and migration. The staining was largely increased in the rostral end of the SVZ of affected animals of all ages, showing a dense mesh of fibres in this area. Bands of migrating cells extending rostral and dorsal from the SVZ through the white matter tracts were observed in affected animals of all ages. Aggregates of densely stained cells were observed in increasing amounts at the layer I-II boundary of most cortical regions (**Figure 3.8**).

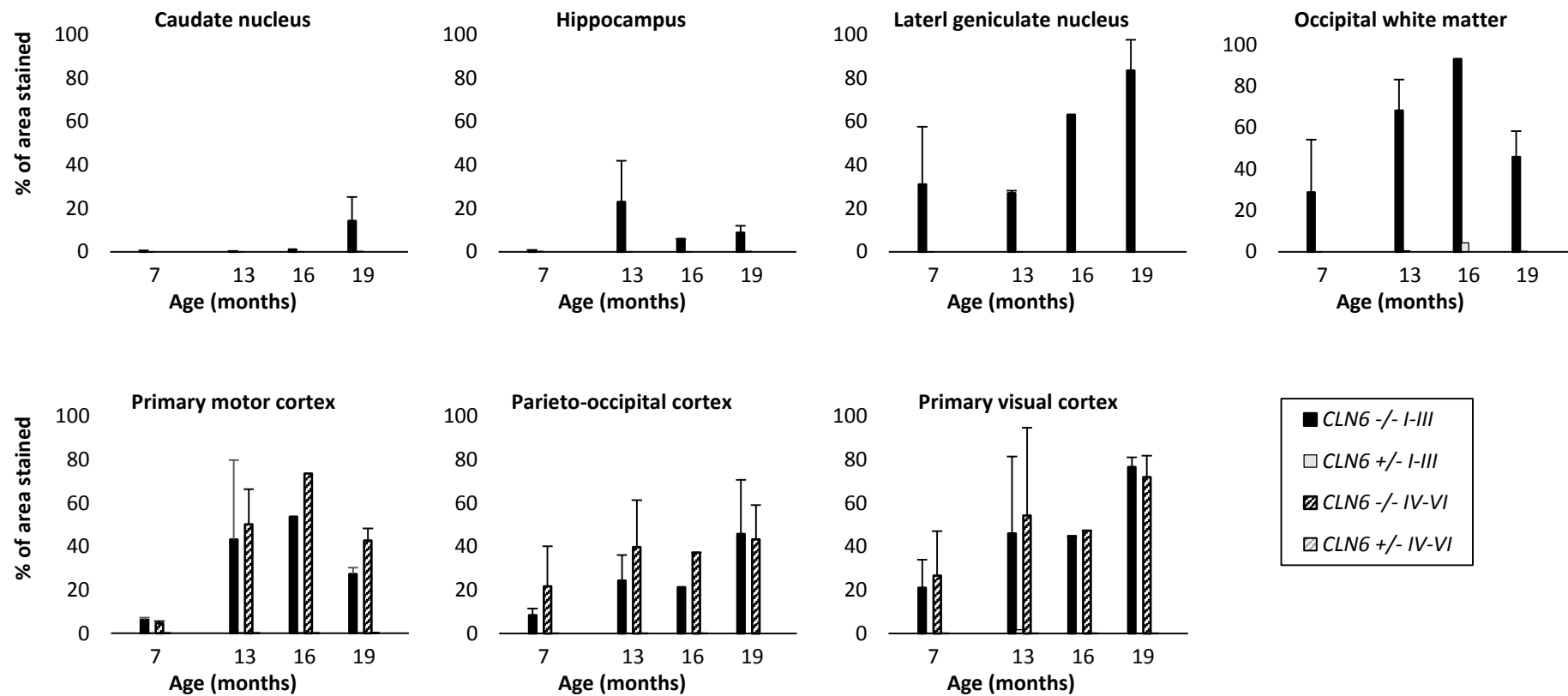

Figure 3.6 Activation of microglia in brains of CLN6 affected Merino sheep and unaffected control animals

Quantitative thresholding of percentage of area stained after GSB4 immunostaining of sagittal sections of brains at different ages expressed as mean percentage of areas stained in 5 fields of view for each region. Error bars represent standard error of the mean where $n \geq 2$. See **Table 3.1** for n . Results of the primary motor cortex, parieto-occipital cortex and primary visual cortex were analysed separately for both upper (I-III) and lower (IV-VI) laminae.

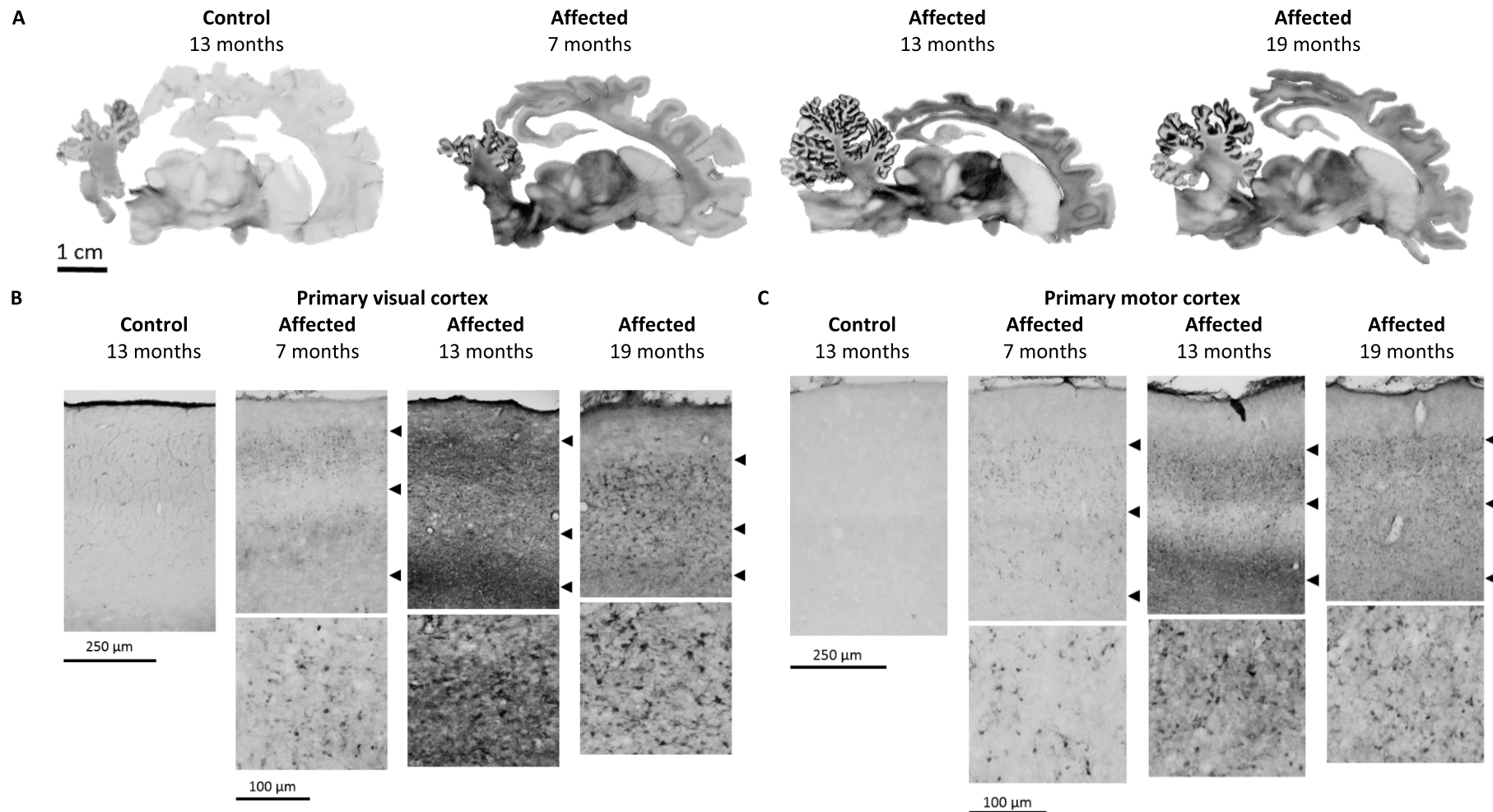

Figure 3.7 GSB4 expression in *CLN6*^{-/-} Merino sheep

A) GSB4 stained sagittal brain sections (level 5) of *CLN6* affected animals at 7, 13 and 19 months and an unaffected control. Activated microglia could be observed in the affected animals at 7 months of age. The caudate nucleus was relatively spared throughout the entire trial period, but involvement of the lateral geniculate nucleus was obvious by 7 months of age. **B)** and **C)** GSB4 expression in the *CLN6* affected primary visual and motor cortices at different ages and in an unaffected control at 13 months. The upper arrows mark the layer I/II boundary, the middle arrows indicate layer IV and the lower arrows mark the layer VI/WM boundary. Bottom row shows x20 magnification of layer II.

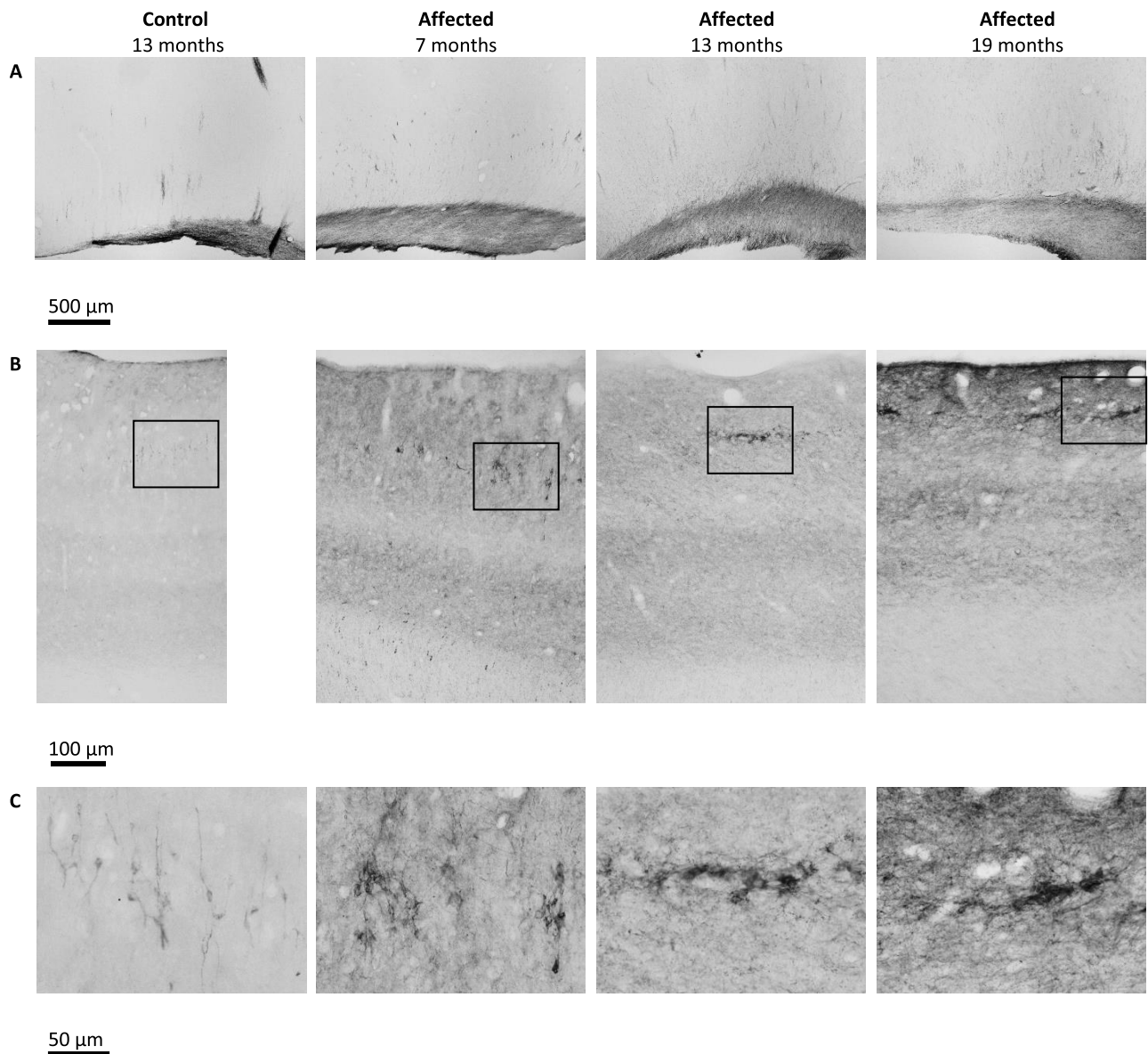

Figure 3.8 PSA-NCAM expression in CLN6 affected animals

A) PSA-NCAM staining showed neurogenesis in the subventricular zone (SVZ) and clusters of migrating cells leaving the SVZ and travelling along the white matter tracts. **B)** and **C)** Increasing staining of clusters of PSA-NCAM positive cells in the primary visual cortex of affected animals.

3.4.6 CLN5 and CLN6 expression

The expression of the endogenous CLN6 and CLN5 proteins was analysed through immunohistochemistry, followed by a count of the protein expressing pyramidal cells in the hilus of the hippocampus. The overall detection of CLN6 appeared to be lower than that of CLN5 across all genotypes (Figure 3.9). The amount of CLN6 expression tended to be highest in *CLN6^{+/+}* animals ($n = 4$; cells per FOV = 21.9 ± 2.8), followed by 68% of normal in *CLN6^{+/-}* animals ($n = 4$; cells per FOV = 14.9 ± 0.3) and was reduced to 49% in *CLN6^{-/-}* sheep ($n = 9$; cells per FOV = 10.7 ± 1.5). However, this trend was not significant ($P = 0.15$). A high degree of CLN5 expression was seen in the *CLN6^{+/+}* animals ($n = 4$; cells per FOV = 111.3 ± 6.6) (Figure 3.9). This was reduced to 78% in *CLN6^{+/-}* animals ($n = 4$) with 86.4 ± 7.8 cells per FOV and further reduced to 28% of normal in *CLN6^{-/-}* animals ($n = 4$; cells per FOV = 31.4 ± 5.4) (Figure 3.9).

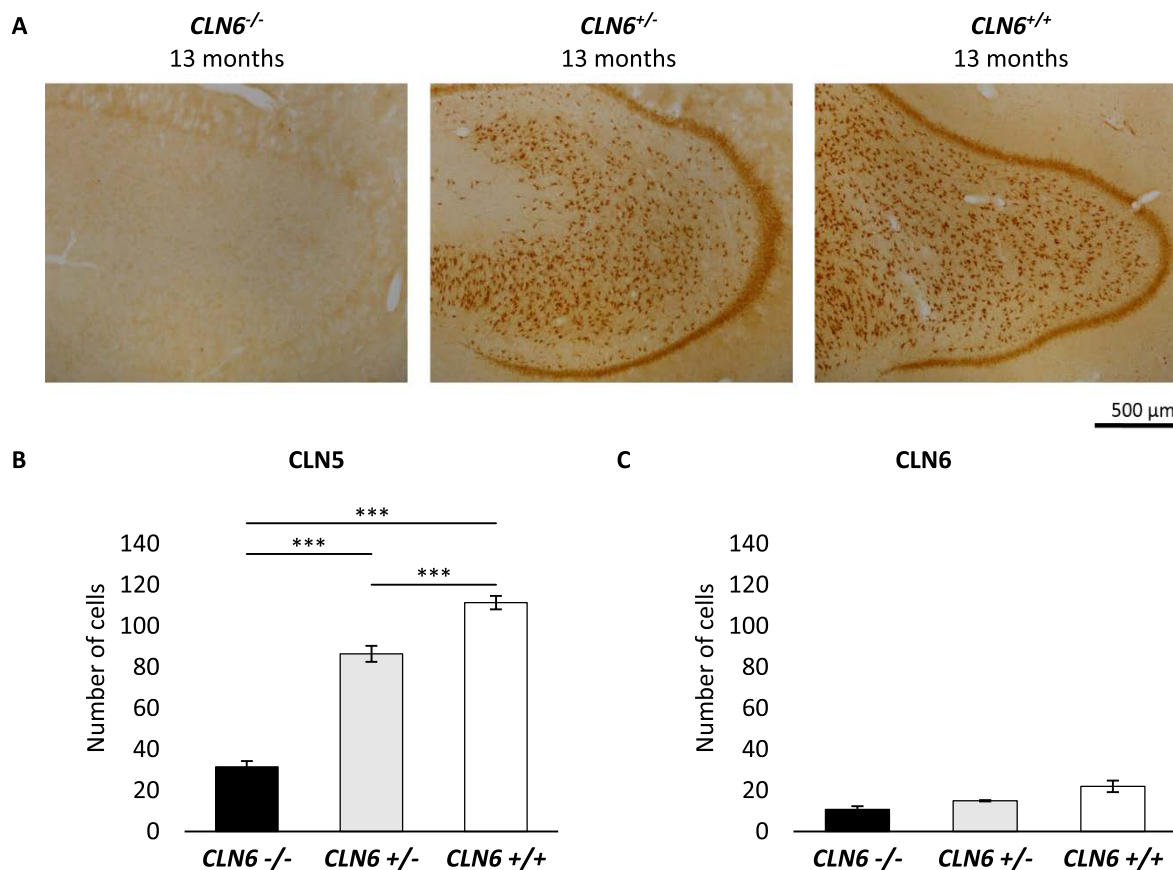

Figure 3.9 CLN5 and CLN6 expression in CLN6 sheep

Expression of CLN5 and CLN6 protein in CLN6 affected (*CLN6^{-/-}*) and heterozygous (*CLN6^{+/-}*) sheep compared with *CLN6^{+/+}* control animals. **A)** Representative microscope images showing CLN5 expression in the hilus of the hippocampus of the three different genotypes. **B)** and **C)** Mean cell count (\pm SEM) expressing CLN5 and CLN6 respectively from 5 fields of view in the hilus of the hippocampus of CLN6 affected ($n = 9$), heterozygous ($n = 4$) and *CLN6^{+/+}* controls ($n = 4$) across different ages (0 – 19 months). Significant differences ($P < 0.001^*$) in CLN5 expression were found between all three genotypes whereas there were no differences in CLN6 expression ($P > 0.05$).

3.4.7 Fluorescent storage material

The presence of intracellular accumulation of fluorescent storage material is a hallmark of NCL. Thresholding analysis was performed to quantify fluorescence in *CLN6*^{-/-} animals and controls. Minimal amounts of fluorescence were observed in control animals. Fluorescence was increased in affected animals compared with controls in all four regions that were assessed when compared across all ages ($P < 0.05$) (Figure 3.10), and fluorescent storage material was already present at 7 months of age. The amount of fluorescent material was lower in the cerebellum compared with the caudate nucleus and the two cortical regions that were assessed ($P < 0.001$) and a trend of increase in fluorescence with age could be observed but was not significant.

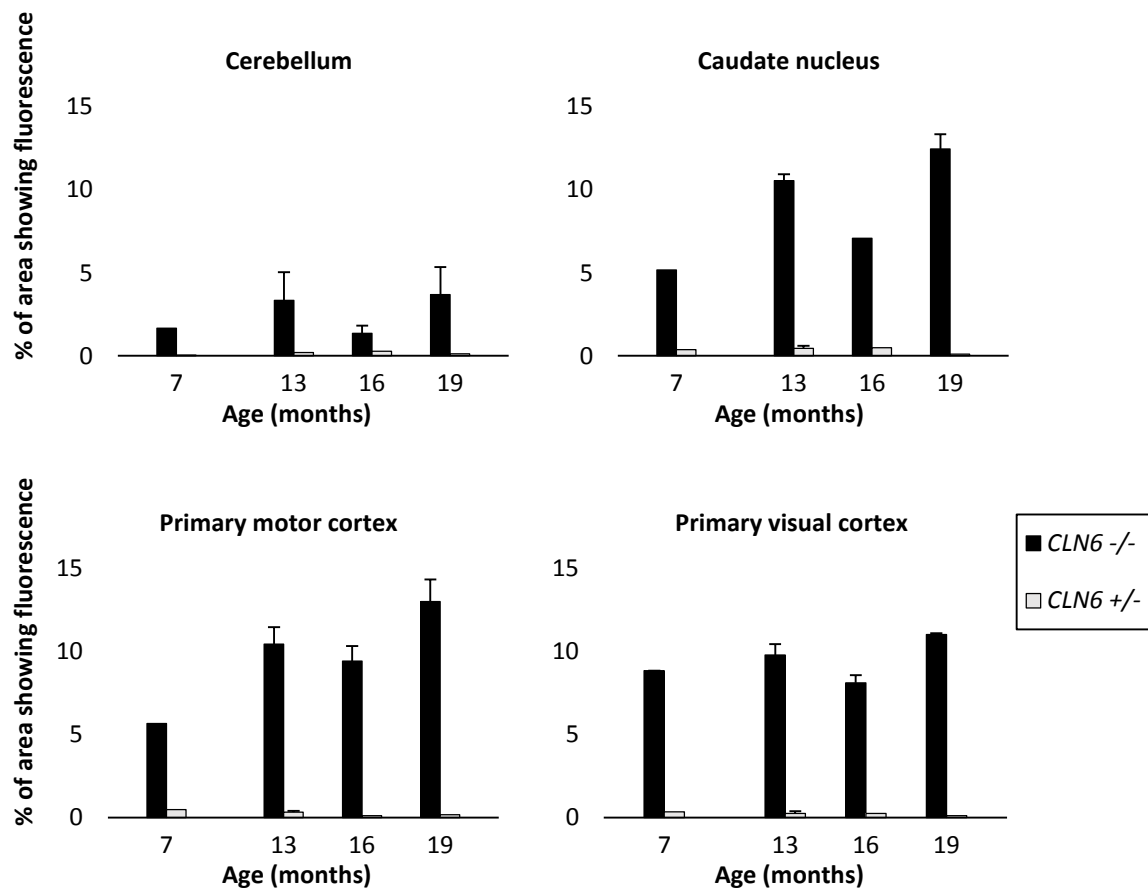

Figure 3.10 Quantitative assessment of fluorescent storage material accumulation

Quantitative thresholding analysis of percentage of area fluorescing on level 5 sections of brains at different ages. Results are expressed as mean percentage of area that is fluorescent in 5 fields of view for each region. Error bars represent standard error of the mean where $n \geq 2$. For n see Table 3.1. Increased amounts of fluorescent material were visible across all ages and in all four regions assessed compared with controls ($P < 0.05$).

3.5 DISCUSSION

The present study provides the first detailed description of the progressive neuropathology of ovine CLN6 disease in Merino sheep and allows the neuropathology of this type of ovine NCL to be compared to the CLN6 disease in South Hampshire sheep and the CLN5 disease in Borderdale sheep.

The brain weights and deviation from normal measured in the present study of *CLN6*^{-/-} Merino sheep plus the results from previous studies on *CLN6*^{-/-} South Hampshire (Oswald, 2004; Mitchell, 2016) and *CLN5*^{-/-} Borderdale sheep (Mitchell, 2016) are summarized in **Table 3.5**. The comparison shows that the brain weights from *CLN6*^{-/-} Merino sheep are similar to those from *CLN6*^{-/-} South Hampshire sheep at 4, 12 and 18 month of age and overall approximately 10 g lighter than those of *CLN5*^{-/-} Borderdale sheep. Based on the generally larger head and body frame size of the Borderdale sheep compared with both Merino and South Hampshire sheep, this difference would be expected. A comparison of the percentage of normal brain weights between the studies reveals a discrepancy between the three different studies which is likely based on the composition of the control groups. The control animals in the present study and the study by Oswald (2004) were of the same breed as the respective affected sheep, however the control group in the study by Mitchell (2016) included both South Hampshire and Borderdale animals. This could have led to an over-estimation of normal brain size in the South Hampshires and an under-estimation of normal brain size in the Borderdales.

Table 3.5 Mean brain weight of affected sheep from the three ovine NCL models

Weights are in grams and % of normal. The information is compiled from the present study and Oswald (2004) and Mitchell (2016).

Age group (months)	<i>CLN6</i> ^{-/-} Merino (% of normal)	<i>CLN6</i> ^{-/-} South Hampshire (% of normal)		<i>CLN5</i> ^{-/-} Borderdale (% of normal)
		Oswald (2004)	Mitchell (2016)	Mitchell (2016)
3 – 4	73 (82%)	83 (79%)	75 (81%)	82 (89%)
10 – 12	69 (68%)	70 (74%)	68 (69%)	80 (81%)
18 – 20	62 (52%)	63 (59%)	66 (67%)	71 (73%)

The overall pattern of the cortical atrophy and changes of the cytoarchitecture seen in the Merino CLN6 affected sheep resembles those described in the CLN5 Borderdale and CLN6 South Hampshire sheep (**Figure 3.2** and **Figure 3.3**) (Oswald, 2004; Oswald et al., 2005; Mitchell, 2016). In all three types, the parieto-occipital and primary visual cortices were the regions affected earliest and most severely by the atrophy, and the frontal association and primary motor cortices were the last cortical regions to be affected by the disease (**Figure 3.2** and **Figure 3.3**) (Oswald, 2004; Oswald et al., 2005; Mitchell, 2016). Accumulation of cellular aggregates at the layer I/II boundary and the onset of layer definition loss has been observed as early as 2 months of age in CLN6 affected South Hampshire sheep, and at 4 months in CLN5 affected Borderdale sheep. The earliest samples taken in the

present study were at 7 months of age, and at this stage both of these manifestations were already evident. A remarkable loss of neurons from all cortical regions has been noted at end-stage disease in all three forms of ovine NCL, with only a few pyramidal neurons remaining (**Figure 3.3**) (Oswald, 2004; Oswald et al., 2005; Mitchell, 2016). The lack of cerebellar and subcortical involvement in atrophic changes is also common to all three forms (**Figure 3.2**) (Oswald, 2004; Oswald et al., 2005; Mitchell, 2016).

The present study has shown that some degree of white matter loss occurs in the *CLN6*^{-/-} Merino sheep. The development of the corpus callosum from affected animals followed that of normal sheep until 7 months and thereafter the thickness was reduced to approximately 60% of that of normal sheep. No further thinning of the corpus callosum was seen after this. Previous studies of the other two NCL sheep models have described white matter tract changes as a lack of development rather than active degeneration (Oswald, 2004; Oswald et al., 2005; Mitchell, 2016). The present results show some amount of active thinning that followed the cortical thinning and did not appear to be ongoing. This could indicate that in the *CLN6* Merino sheep, loss of white matter is also secondary to the cortical thinning rather than being a primary sign of disease.

Progressively increasing neuroinflammation is one of the defining features of the NCLs (section 1.2.5) and therefore it is not surprising that the *CLN6*^{-/-} Merino sheep exhibit this.

Immunohistochemical staining for both activated astrocytes (GFAP; **Figure 3.4** and **Figure 3.5**) and microglia (GSB4; **Figure 3.6** and **Figure 3.7**) revealed that neuroinflammation was well established at 7 months of age. The development of neuroinflammation paralleled the pattern of atrophy described, and followed that described for the other two forms of ovine NCL (**Figure 3.5**) (Oswald, 2004; Oswald et al., 2005; Mitchell, 2016); the primary visual and parieto-occipital cortices being the regions that exhibit the earliest and strongest signs of neuroinflammation in all three ovine diseases (**Figure 3.4**). Typical bands of activated astrocytes that are observed first in individual regions, and finally span almost the entire cortical mantle, are a feature common to all three ovine NCL forms (**Figure 3.4**) (Oswald, 2004; Oswald et al., 2005; Mitchell, 2016).

Ongoing neurogenesis is also a common and still largely elusive theme of the NCLs and other neurodegenerative diseases (section 1.2.6). PSA-NCAM staining revealed ongoing neurogenesis in *CLN6*^{-/-} Merino sheep (**Figure 3.8**). Similar findings have previously been reported for both *CLN6*^{-/-} South Hampshire sheep and *CLN5*^{-/-} Borderdale sheep, as well as in mouse models of NCLs and human *CLN6* patients, suggesting an attempted self-repair process that is instigated to counteract the ongoing loss of neurons in the NCLs (Dihanich et al., 2009, 2012; Mitchell, 2016). Previous investigations have shown that the cell aggregates which accumulate at the lamina I/II boundary in

the *CLN6*^{-/-} South Hampshire sheep contain newly differentiated neurons (Sybille Dihanich, unpublished data). Similar cell aggregates were seen in the present study (**Figure 3.3**), which could support the existence of an attempted self-repair process in these animals.

The present study has shown that the accumulation of fluorescent storage material is ubiquitous throughout the brain including regions with severe atrophy and neuroinflammation such as the cerebral cortex, but also in regions largely spared from atrophy and/or neuroinflammation including the subcortical structures and the cerebellum (**Figure 3.10**). The same pattern of global and increasing accumulation not limited to areas affected by other disease signs has been described in the two other ovine forms (Oswald et al., 2005; Mitchell, 2016).

The present study describes the first attempt at quantification of CLN5 and CLN6 protein expression in ovine NCL. The pattern of CLN5 and CLN6 protein expression in normal sheep recorded here resembles that described by other authors, with a neuronal distribution of expression and representative expression of the proteins in the hippocampus (Thelen et al., 2012; Mitchell, 2016). CLN6 reactivity was much less pronounced than CLN5 reactivity (**Figure 3.9**), as has been described earlier (Mitchell, 2016), and could indicate either a lower amount of CLN6 protein in tissues or a reduced specificity of the CLN6 antibody used compared with that of the CLN5 antibody. The cell count revealed a tendency of reduced but not abolished CLN6 protein expression in *CLN6*^{-/-} Merino sheep. Whether the nature of the mutation has an effect on the amount of protein detectable by immunohistochemistry remains elusive. One possibility is that the mutation in the Merino sheep, being a single nucleotide substitution, results in the production of protein that is not functional but is detectable with the antibody and that the mutation in the South Hampshire sheep, by deleting vital parts of the gene, inhibits the production of protein. The mutation in the CLN6 mutant *nclf* mice is a single base pair insertion that leads to a premature stop codon (Gao et al., 2002; Wheeler et al., 2002) and mRNA expression of *CLN6* in *nclf* mice is reduced to 60 – 70% compared with wildtype animals (Thelen et al., 2012). This supports the possibility that minor mutations could still lead to the production of some, probably faulty, gene product instead of no product at all.

The results of the immunohistochemical staining for the CLN5 protein in CLN6 affected, heterozygous, and *CLN6*^{+/+} control animals presented here indicate a possible cross-regulation of these genes. This has been suggested previously, based on spatial and temporal co-expression of the two proteins (Mitchell, 2016). A possible interaction of *CLN5* with several other NCL genes, including *CLN6* has been proposed earlier (Lyly et al., 2009). In the present study, CLN5 protein expression was significantly reduced in both heterozygous and affected CLN6 Merino sheep, following a pattern of [*CLN6*^{+/+} > *CLN6*^{+/-} > *CLN6*^{-/-}] (**Figure 3.9**) and the same trends were seen in CLN6 South Hampshire

sheep (Palmer et al., 2017). This leads to the possibility that the CLN6 protein, being an endoplasmic reticulum resident protein (Heine et al., 2004; Mole et al., 2004), might be involved in the correct processing of the CLN5 protein, leading to an induced CLN5 deficiency in CLN6 affected animals. This hypothesis has since been supported by results of a quantitative PCR study, showing increased *CLN5* mRNA expression in both *CLN6*^{+/-} and *CLN6*^{-/-} South Hampshire sheep (Palmer et al., 2017). This could be interpreted as a compensatory attempt to counteract the reduced CLN5 protein expression. Despite the large differences between the mutations in the *CLN6* gene of the Merino model (c.184C>T; p.Arg62Cys) and the South Hampshire model (g.-251_150del and g.+150insC), this phenomenon appears to be present in both breeds and might therefore be regarded as a part of the CLN6 disease rather than a breed specific issue.

Despite the large differences in the two CLN6 mutations, the Merino CLN6 model has a natural disease history similar to the South Hampshire CLN6 and the Borderdale CLN5 models. The following main themes characterise the disease in all three ovine NCL models: gross brain atrophy, mainly through cortical thinning and increasing neuroinflammation indicated by glial activation, which follows a very similar pattern of development in all models and spans the entire cortical mantle at end-stage disease; ongoing neurogenesis that could be interpreted as an attempt at self-repair to counteract an ongoing loss of neurons; and finally accumulation of fluorescent storage material in all regions of the brain, including the cerebellum which is otherwise largely spared of the pathological changes. The similarity in neuropathology within the three types of ovine NCL is also reflected in extensive similarities within the clinical development of disease. In all three models, progressive loss of vision and mild behavioural changes such as baulking and low carriage of the head are the first clinical signs to be identified between 5 and 12 months of age (Cook et al., 2002; Mitchell, 2016). Following these, affected sheep of all three breeds develop progressive loss of mentation, increased somnolence, increasing proprioceptive dysfunction, loss of body condition and they all reach premature death at 18 to 24 months of age (Cook et al., 2002; Mitchell, 2016).

Looking forward, these results are encouraging for translation to possible treatment trials in humans. Despite the large differences between genetic backgrounds of the three ovine NCL models, the neuropathological pathways that will need to be addressed in the development of therapies for humans are largely similar and thus treatment might not have to be tailored to the individual types of mutation. The same is likely to be true for a potential cross-regulation between the CLN5 and CLN6 protein expression, as it is possible that a single treatment regime could be effective for both types of NCL.

3.6 CONCLUSION

- The neuropathology of ovine CLN6 disease in Merino sheep largely follows the same progression as that of CLN6 South Hampshire sheep and CLN5 Borderdale sheep.
- Gross atrophy of the brain is slightly more pronounced in CLN6 Merino sheep compared with the other two forms of ovine NCL.
- CLN6 protein is present in CLN6 affected Merino sheep.
- The occurrence of some CLN5 protein expression in CLN6 affected Merino sheep indicates a connection between or a possible cross-regulation of the CLN5 and CLN6 proteins.

4 CT SCANNING IN NCL SHEEP MODELS

4.1 INTRODUCTION

Previous investigations have indicated that ovine NCL leads to a reduction of intracranial volume (ICV) through ongoing ossification within the skull as it adapts to the atrophying brain (Bell et al., 2005). Although CT scanning and calculations of ICV have been used previously in ovine NCL research, this theory has never been validated. The method for measuring ICV has been based on hand tracing of the inner outline of the braincase followed by integration of the area and a polynomial approach to determine start and end points of the brain (Kay et al., unpublished). This technique was used on CT images obtained through scans with a slice interval of 5 mm, however this is a relatively large slice interval and hand tracing of areas provided only a rough estimation of actual ICV, with a substantial risk of inter-observer variance. Furthermore, the assessment of ventricular spaces also can be inaccurate when calculated from image sets with a high image interval. This inaccuracy is likely to be exacerbated if the positioning of the head in the scanner is not consistent between scans, so that images cannot be registered on the same anatomical location.

4.1.1 Brain and intracranial volume changes

Many physiological factors influence the brain size of an individual. Body mass and size correlate with brain size in most species and sexual dimorphism in these measurements appears to be more pronounced in humans than in sheep (Ebinger, 1974; Gur et al., 1991; Courchesne et al., 2000; Good et al., 2001; Edland et al., 2002; Lenroot & Giedd, 2010; Nuruddin et al., 2013; Nitzsche et al., 2015). The cranial vault of humans increases rapidly in the early years of childhood while the brain is growing, reaching 70% of its maximal size at 5 years of age and its maximal size at around 16 years (Sgouros et al., 1999; Courchesne et al., 2000). Thereafter, the brain volumes of healthy human subjects slowly decline throughout normal aging (Courchesne et al., 2000). Remodelling of the skull is uncommon in human aging and dementia and it is generally assumed that the ICV reflects the maximal brain volume (Courchesne et al., 2000; Farias et al., 2012).

Brain atrophy and cerebroventricular enlargement are defining features of NCL in humans, sheep and other animals (Jolly & West, 1976; Armstrong et al., 1983; Jolly et al., 1989; Haltia, 2003; Anderson et al., 2013). *In vivo* imaging techniques, such as MRI and CT, have been used to monitor the development of brain size and intracerebroventricular volume in both human and ovine NCL (Valavanis et al., 1980; Woods et al., 1993; Lobel et al., 2013; Jadav et al., 2014; Sawiak et al., 2015; Dyke et al., 2016).

4.1.2 Tissue density and its translation to radiodensity

Different tissues have different abilities to attenuate radiation, i.e. different degrees of radiodensity. The CT number or Hounsfield unit (HU) provides quantification of the extent to which a tissue attenuates x-rays. The HU scale was introduced by, and is named after, Sir Godfrey Hounsfield who invented the CT scanner in 1972. Air is placed at the bottom of the scale with an HU value of -1000, water has an HU value of zero and most tissues are represented by HU values between 20 and 60. Dense materials such as bone have high HU values, of 500 or more (Hounsfield, 1980). The different HU values of tissues can therefore be used to identify boundaries between adjacent tissues with different radio-densities. However the apparent HU value of a tissue might vary between scanners depending on their calibration and scan settings. Human brain HU values range between 20 and 50, and those of cerebrospinal fluid (CSF) vary between -5 and 20 (Arimitsu et al., 1977; Hacker & Artmann, 1978). Neurodegeneration may influence the radiodensity of brain tissue. An increase in radiodensity of brain tissue was found in both a sheep and a dog model of NCL (Armstrong et al., 1983; Woods et al., 1993).

4.2 AIM AND OBJECTIVES

The aim of this study was to improve the resolution, discrimination and accuracy of longitudinal monitoring of ICV and cerebroventricular volumes through *in vivo* CT imaging in ovine NCL research.

To reach these goals, the methods of image analysis needed to be improved and semi-automated. Next, the relationship between ICV reduction and brain atrophy was investigated. Finally, a longitudinal study of unaffected control sheep and CLN5 and CLN6 affected sheep was undertaken using these methods.

4.3 MATERIALS AND METHODS

4.3.1 Identifying Hounsfield units of sheep brain tissue and CSF on historical data

To improve accuracy and consistency and to increase automation of ICV data analyses, the radiodensity (Hounsfield units, HU) of sheep brain tissue and CSF spaces had to be identified. The radiodensity of different human tissues is displayed in **Table 4.1**.

Table 4.1 Radiodensity of different body materials

Modified from Hounsfield (1980).

Hounsfield Units	Material
-1000	Air
-90 to -70	Adipose
0	Water
20 to 60	Tissue (other than adipose and bone)
>500	Bone

CT scans of 72 sheep were analysed to determine the HU values for brains and CSF. These included both males and females, aged between 3.6 and 68.4 months that were *CLN5* heterozygous and homozygous Borderdales, *CLN6* heterozygous and homozygous South Hampshires, and unrelated control animals of other breeds (Coopworth and Romney-crosses). All image sets were obtained on a GE Prospeed CT scanner (GE Healthcare, Hyogo, Japan) between 2007 – 2015. Images were analysed in ImageJ (Rasband, ImageJ, U. S. National Institutes of Health, Bethesda, Maryland, USA). From each image set, five images were selected to measure the HU values of CSF-filled spaces based on image quality and visibility of the lateral cerebral ventricles. On each of these images, an ellipsoid area within each of the lateral cerebral ventricles was chosen based on visibility and uniformity of tissue type within the area. The HU values of these areas were measured using the measurement tool in ImageJ (**Figure 4.1**). The same procedure was used to determine the HU of brain tissues (**Figure 4.1**), where a minimum of 2 circular areas were selected on the same five images used for the ventricular measurements. Following that, the 99.9% confidence intervals representing the range of HU values of brain tissue and CSF spaces were determined.

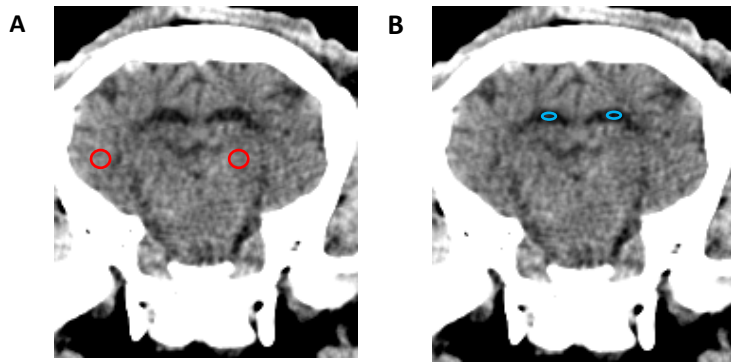

Figure 4.1 Representative brain CT image of a 12-month-old Coopworth sheep

Coronal plane. **A)** The Hounsfield unit (HU) value of brain tissue was measured in areas only containing brain tissue (red circles). **B)** HU value of cerebrospinal fluid spaces was measured within the lateral ventricles (blue circles).

4.3.2 Comparing CT-based ICV and water displacement volume of brains and measuring bone thickness on CT scans

The use of CT-based measurement of ICV is a well-established tool to measure brain size in ovine NCL research. It has been assumed that the ICV reflects the brain size in NCL affected animals and controls and that a constant ossification of the cranial vault occurs in affected animals. This theory is supported by *post mortem* findings, where the skulls of affected animals appear thicker than those of controls (Martin Wellby, personal communication). However, it has not been established whether the ongoing ossification of the cranial vault is a symptom or a cause of brain atrophy in ovine NCL.

This experiment aimed to verify the relationship between brain size and ICV in NCL affected sheep and unaffected controls. Furthermore, the occurrence and rate of ossification of the cranial vault in NCL affected sheep was investigated. Finally, the effect of disease status on the specific gravity of brain tissue was explored.

4.3.2.1 General scanning protocol and 3-dimensional reconstruction

All CT scans included in this thesis were conducted on a GE Prospeed CT scanner (GE Healthcare, Hyogo, Japan, year 1997). The scans were helical using 120 kV, 100 mA, 1 mm slice thickness and 1 mm slice interval. Image analyses were performed in 3D Slicer 4.3.1 freeware (<http://www.slicer.org>) (Fedorov et al., 2012). For 3-dimensional (3-D) modelling the 'editor' module was used to produce label maps of the regions of interest. The previously established HU thresholds (section 4.3.1) were used to identify brain tissue and CSF spaces. To measure the entire ICV (consisting of both brain tissue and CSF spaces), the 'threshold paint' tool was used with the HU threshold [-12;56], followed by manual corrections for beam hardening and other scanning artifacts. The ICV was labelled from the first image containing the olfactory bulbs to the first image containing

only spinal cord. A 3-D model of the ICV was created using the 'MakeModelEffect' tool and its volume was recorded. The volumes of the lateral and third cerebral ventricles (hereafter referred to as ventricular volume) were measured using the previously established HU threshold for CSF space [-12;23] (section 2.3.1), followed by manual correction and measurement of the 3-D model volume, as described above for the ICV. The other CSF filled spaces (the fourth cerebral ventricle, cerebellar aqueduct, and subarachnoid spaces) were not included in the CSF space measurements because the resolution of the CT scans was insufficient for accurate discrimination between brain tissue and CSF in these areas.

4.3.2.2 CT measurements and water displacement volumes

All sheep that were killed at the Sheep Research Unit at Lincoln University over a period of 6 months were included in this study. These were a heterogeneous group of 25 male and female sheep of different breeds, aged 8 to 69 months, including 11 NCL affected animals and 14 unaffected controls. Following exsanguination, the heads were CT scanned and the ICVs and cerebroventricular volumes were measured following the protocol described above (section 4.3.2.1). Following CT scanning, the dorsal parts of the skulls were removed using a hatchet. The meninges were opened, and the brains were removed, leaving the pituitary glands, olfactory bulbs, and the dura mater behind. The spinal cords were severed transversely at a point perpendicular to the caudal margin of the cerebellum, the fresh brain weights recorded, and the brains were then kept at room temperature. Within four hours of collection, brain volumes were measured using a water displacement method. For this, a horizontal line was drawn on the outside of a glass beaker, which was then filled with water at room temperature to this line. After placing each brain in the water, which caused the water level to rise as the brain sank, water was removed using a pipette, until it was back to its initial level and the removed volume was recorded. The ratios of ICV to brain volume were calculated for both affected and normal sheep. The specific gravity of each brain was calculated by dividing the fresh brain weight by the water displacement volume. The effect of disease status on ICV measures, volume displacement results, ratio of ICV to brain volume and specific gravity was investigated.

4.3.2.3 Skull growth measurements on CT images

A group of 12 animals consisting of CLN6 affected ($n = 3$) and unaffected ($n = 3$) South Hampshire sheep and CLN5 affected ($n = 3$) and unaffected ($n = 3$) Borderdale sheep, all females, were CT scanned bimonthly for 15 months to monitor changes of ICV (see section 4.3.3). Skull thicknesses were measured at age 5, 9, 13 and 17 months. Measurements were performed using 3D Slicer 4.3.1 freeware (<http://www.slicer.org>) (Fedorov et al., 2012). Initially, each set of images was manually

realigned to a standard orientation using the 'transform' module, where zero was placed at the anterior commissure and the dorsal surface of the skull was horizontal (**Figure 4.2**). Bregma (the intersection of the sagittal and coronal suture lines between the frontal and parietal bones) was located on the CT scans. Two measurements were taken of the frontal bone, 1 cm rostral to Bregma and 1 cm to either side of the mid line and two measurements were taken of the parietal bone, placed 2 cm caudal of Bregma and 1 cm either side of the mid line. Window and level were set to 80 and 40 HU for all measurements and the measurements were taken in the coronal plane perpendicular to the axial plane (**Figure 4.2**). The average frontal and parietal bone thicknesses were calculated from the two measurements for each animal along with the average growth from 5 to 17 months in NCL affected animals and controls.

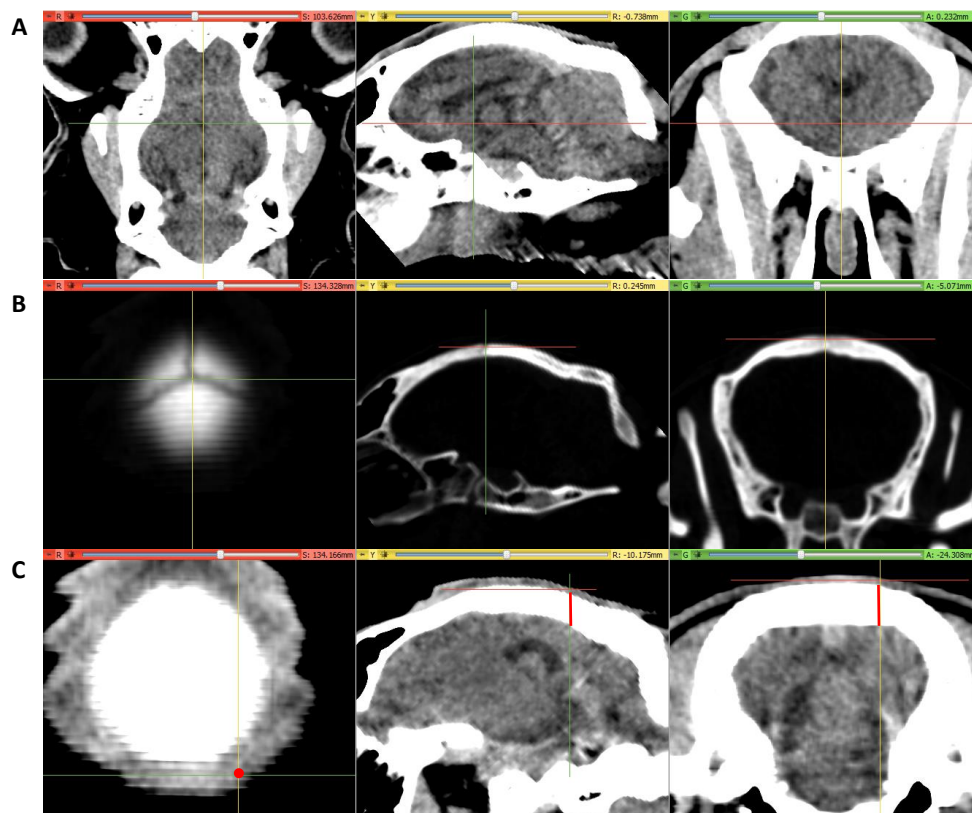

Figure 4.2 Skull thickness measurements on computed tomography (CT) images

Axial (red slices), sagittal (yellow slices) and coronal (green slices) views of sheep brain CT scan.

A) Standardised realignment of images with slice intersection in the anterior commissure (crosshair).

B) Identification of Bregma (crosshair). **C)** An example of a measurement of the thickness of the parietal bone.

4.3.4 Quantitative longitudinal monitoring of changes of ICV and cerebroventricular volume in NCL affected sheep and control animals

After the correlation between ICV and brain volume and 3-D modelling techniques were established, these were used to follow a cohort of animals through a longitudinal study to investigate the changes of ICV and ventricular volume in CLN5 and CLN6 affected animals and normal controls.

All experiments were performed in accordance with the Lincoln University Code of Ethical Conduct for the Use of Animals (CEC) and the New Zealand Animal Welfare Act 1999 and approved by the Lincoln University Animal Ethics Committee. A total of 24 animals were included, consisting of two age groups, animals born in 2014 ($n = 12$) and 2015 ($n = 12$). Each group of 12 contained $CLN6^{-/-}$ ($n = 3$) and $CLN6^{+/-}$ ($n = 3$) South Hampshire sheep and $CLN5^{-/-}$ ($n = 3$) and $CLN5^{+/-}$ ($n = 3$) Borderdale sheep. All affected sheep ($n = 6$) in the 2014 group were males whereas all unaffected sheep ($n = 6$) were females. All sheep in the 2015 group were females (**Table 5.1**). The sheep were aged between 3 and 5.8 months when first scanned and scans were performed every 8 weeks until an age of 15 to 19 months, depending on clinical condition. The sheep were kept outdoors within corresponding mobs in a pasture based system. Prior to each CT scan the sheep were fasted for 18 – 24 h and weighed. On the day of CT scanning the sheep were anaesthetised by IV injection of a mixture of 0.8 mg/kg LW diazepam (Pamlin injection, Troy Laboratories NZ Pty Ltd, Auckland, NZ) and 17 mg/kg LW of ketamine hydrochloride (Phoenix Ketamine injection, Phoenix Pharm Distributors Ltd, Auckland, NZ). The sheep were intubated and placed on a wooden stretcher in dorsal recumbency and the stretcher was placed in the CT scanner. A series of helical scans of the head were performed for each sheep following the general scanning protocol described in section 4.3.2.1. After the scanning was completed, the general anaesthesia was maintained by inhalation of isoflurane in oxygen (1.5% – 3% v/v to effect), as the sheep underwent other tests (Chapter 5). Following completion of these, the sheep were extubated and taken to a padded wake-up area where they remained under observation until they had recovered. After this the sheep were returned to their corresponding mobs. All processing of images and volumetric measurements were performed as described earlier (4.3.2.1).

Table 4.2 Summary of numbers of animals used

Genotype Breed	Disease status	Sex	Age		
			3 months	5 – 17 months	19 months
<i>CLN5</i>^{+/-} Borderdale	Unaffected	Female	3	6	3
		Male	0	0	0
		Total	3	6	3
<i>CLN5</i>^{-/-} Borderdale	Affected	Female	3	3	1
		Male	0	3	1
		Total	3	6	2
<i>CLN6</i>^{+/-} South Hampshire	Unaffected	Female	3	6	3
		Male	0	0	0
		Total	3	6	3
<i>CLN6</i>^{-/-} South Hampshire	Affected	Female	3	3	1
		Male	0	3	1
		Total	3	6	2

4.3.5 Statistical analyses

Means and corresponding SEM were calculated for all measures, either group wise or per time point. The measures of radiodensity and the measures of CT based ICV measurements and water displacement volumes of brains were compared group wise (affected vs. control) using Student's *t*-test to investigate significance and Cohen's *d* to evaluate effect size. The measures from the longitudinal investigations were grouped by breed and genotype (i.e. *CLN5*^{+/-}, *CLN5*^{-/-}, *CLN6*^{+/-}, *CLN6*^{-/-}) and the repeated measurements were allocated into age-groups (3 months, 5 months, 7 months, ..., 19 months). Means and corresponding SEM were calculated for ICV and ventricular volumes at each age of each group of animals and repeated measure ANOVAs were performed on longitudinal data. The change in ICV was calculated for each animal for each period (3-5 months, 5-7 month, ..., 17-19 months) and the mean accumulative ICV gain or loss from 3 to 17 months ± SEM was determined for each genotype and evaluated for effect size using Cohen's *d* and for significance using Student's *t*-test as described earlier (section 2.2).

4.4 RESULTS

4.4.1 Radiodensity of brain tissue and CSF spaces

The radiodensity of brain tissue in NCL affected animals was greater than that of brain tissue from unaffected control animals. There was no such difference in the density of CSF filled spaces (**Table 4.3**). The mean brain tissue radio density including both affected and unaffected animals was HU 39.5 with a standard deviation of 5.2 and thus 99.9% of the brain tissue was represented by the HU interval [24;56]. Likewise, 99.9% of CSF spaces was represented in the HU value interval of [-12;23].

Table 4.3 Radiodensity of sheep brain tissue and CSF filled spaces

Radiodensity expressed in Hounsfield Units (HU) of brain tissue and cerebrospinal fluid (CSF) filled spaces of NCL affected and unaffected control sheep. Significance was tested by two-sided Student's *t*-tests.

Tissue	Disease status	HU (mean \pm SEM)	Student's <i>t</i> -test
Brain tissue	NCL affected (<i>n</i> = 42)	40.3 \pm 0.3	<i>P</i> = 0.037
	Unaffected control (<i>n</i> = 14)	38.4 \pm 0.8	
CSF	NCL affected (<i>n</i> = 42)	5.6 \pm 0.5	<i>P</i> = 0.8
	Unaffected control (<i>n</i> = 18)	5.5 \pm 0.6	

4.4.2 Volumetric measurement by CT and water displacement

Brain volumes measured by water displacement and ICVs measured from CT scans were both lower for NCL affected animals compared with those of controls (**Table 4.4**). The measurements of ICVs and brain volumes in unaffected control animals closely matched, but the ICVs of NCL affected animals measured by CT scanning were approximately 4 ml larger than the compatible brain volumes measured by displacement. Based on this, the ratio of ICV to brain volume was larger in NCL affected animals compared with unaffected controls (**Table 4.4**). NCL affected animals showed a trend of increased growth of both the parietal and the frontal bones between the age of 5 and 17 months (**Figure 4.3**). Disease status had no effect on the specific gravity of the brain (**Table 4.4**).

Table 4.4 Brain and intracranial volume comparisons

Volumetric brain measurements of NCL affected (*n* = 11) and unaffected control (*n* = 14) sheep. Intracranial volumes (ICV) measured on CT scans and brain volumes (Volume) measured by water displacement. *P* \leq 0.05 regarded as significant.

Measurement	Affected (mean \pm SEM)	Control (mean \pm SEM)	Significance
ICV (ml)	80.5 (\pm 2.3)	99.9 (\pm 1.7)	*
Volume (ml)	76.5 (\pm 2.1)	101.1 (\pm 1.7)	*
Ratio ICV:Volume	1.06 (\pm 0.02)	0.99 (\pm 0.01)	*
Specific gravity of brain tissue (g/cm ³)	0.98 (\pm 0.2)	1.01 (\pm 0.01)	

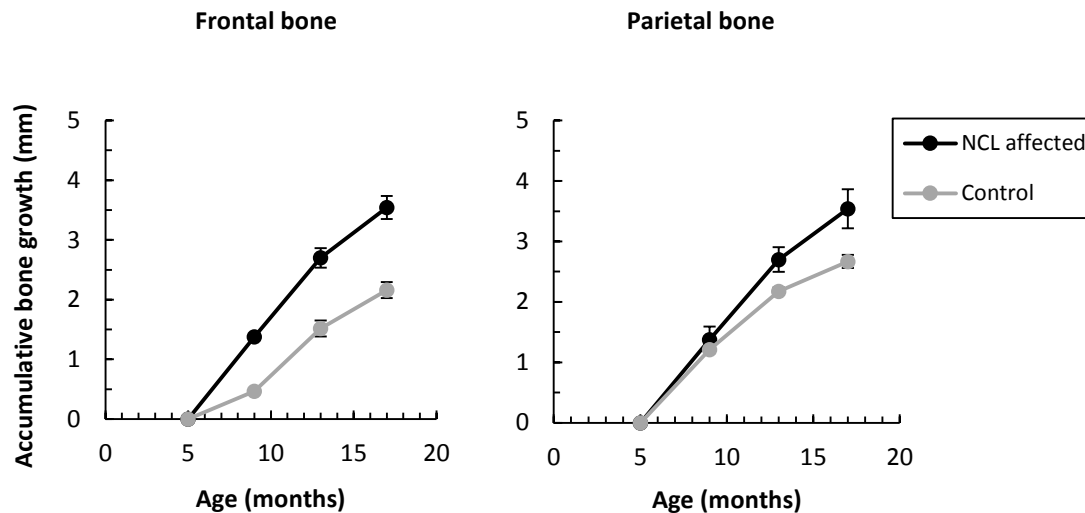

Figure 4.3 Growth of frontal and parietal bones

Accumulated growth (mean \pm SEM) in thickness of frontal and parietal bones of NCL affected animals (NCL affected, $n = 6$) and unaffected control animals (Control, $n = 6$) measured on CT scans at 5, 9, 13 and 17 months of age.

4.4.3 ICV and ventricular volume measurements

The progress of changes in ICV of Borderdale sheep is summarised in **Figure 4.4**. By 3 months, the mean ICV of NCL affected Borderdale sheep was smaller than that of unaffected age- and breed matched controls (**Figure 4.4.A**). This difference became significant at 5 months and stayed this way until the end of the trial period. The accumulative change of ICV in *CLN5*^{+/−} control animals showed an initial increase between 3 and 5 months, then a plateau until approximate nine months, followed by another growth phase, until another plateau from about 15 months of age (**Figure 4.4.B**). The accumulative ICV change of *CLN5*^{+/−} sheep followed a similar trend as that of control animals in the first few months, volume increasing between three and five months. Thereafter the volume decreased, plateaued between seven and eleven months, then decreased rapidly until the end of the trial period at 19 months (**Figure 4.4.B**). *CLN5*^{+/−} sheep lost a total of 6.7 ± 2.6 ml between 3 and 17 months, while control sheep gained 2.7 ± 1.6 ml.

Changes in the ICVs of South Hampshire sheep are summarised in **Figure 4.5**. No significant differences were found between the mean ICVs of NCL affected animals and controls, but a trend of reduction could be seen in the ICV of *CLN6*^{+/−} animals (**Figure 4.5.A**). The accumulative change of ICV in *CLN6*^{+/−} control animals showed a pattern similar to that of *CLN5*^{+/−} animals. A slow phase of ICV gain was seen until the age of approximately 10 months, followed by a short steep ICV increase until approximately 15 months, when the ICV plateaued (**Figure 4.5.B**). The accumulative change of ICV in *CLN6*^{+/−} animals followed the initial increase seen in control animals, then declined slightly between 5 and 7 months, plateaued until approximately 10 months of age and then declined rapidly until the

end of the trial period at 17 months (**Figure 4.5.B**). A total ICV loss of 5.8 ± 2.5 ml was seen in *CLN6*^{-/-} sheep between 3 and 17 months, while controls gained 3.8 ± 1.2 ml ICV over the same period.

The mean ventricular volumes of *CLN5*^{-/-} animals were significantly larger than those of controls throughout the entire trial period (**Figure 4.6.A**), and although the mean ventricular volumes of *CLN6*^{-/-} animals tended to be higher than those of controls throughout the entire trial period, this did not become significant until 17 months (**Figure 4.6.B**). There were no significant differences between any of the ventricular volumes for any single genotype at any age.

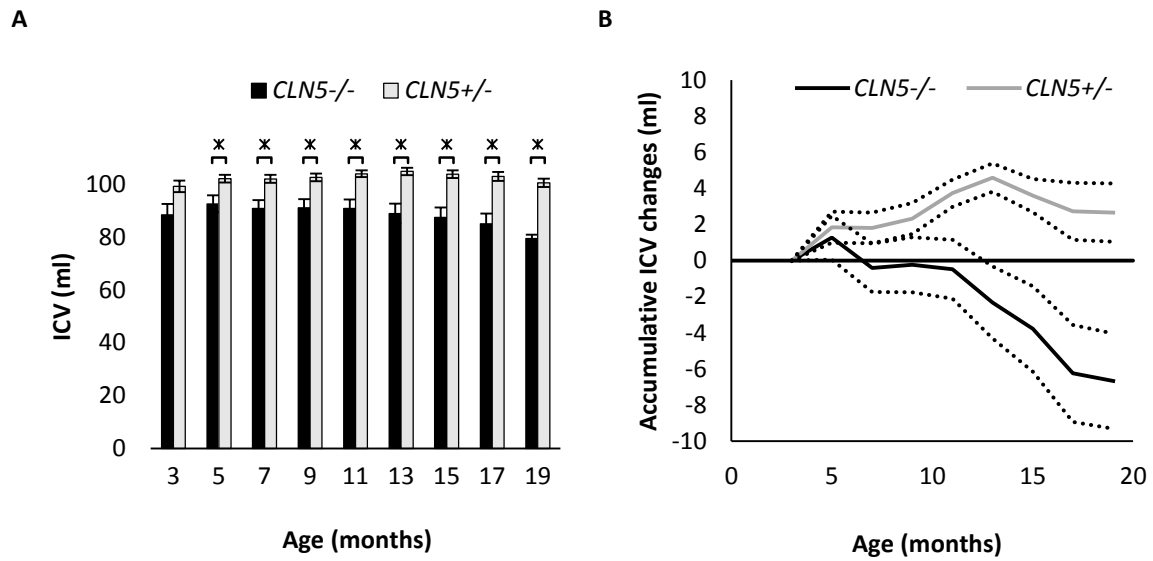

Figure 4.4: ICV development of CLN5 sheep

ICV development of *CLN5*^{-/-} and *CLN5*^{+/-} Borderdale sheep between 3 and 19 months (for *n* see **Table 5.1**).

A) Mean ICV \pm SEM at different ages (* indicating significance at $P \leq 0.05$). **B)** Mean accumulative ICV gain or loss (\pm SEM, dotted lines) from 3 months of age.

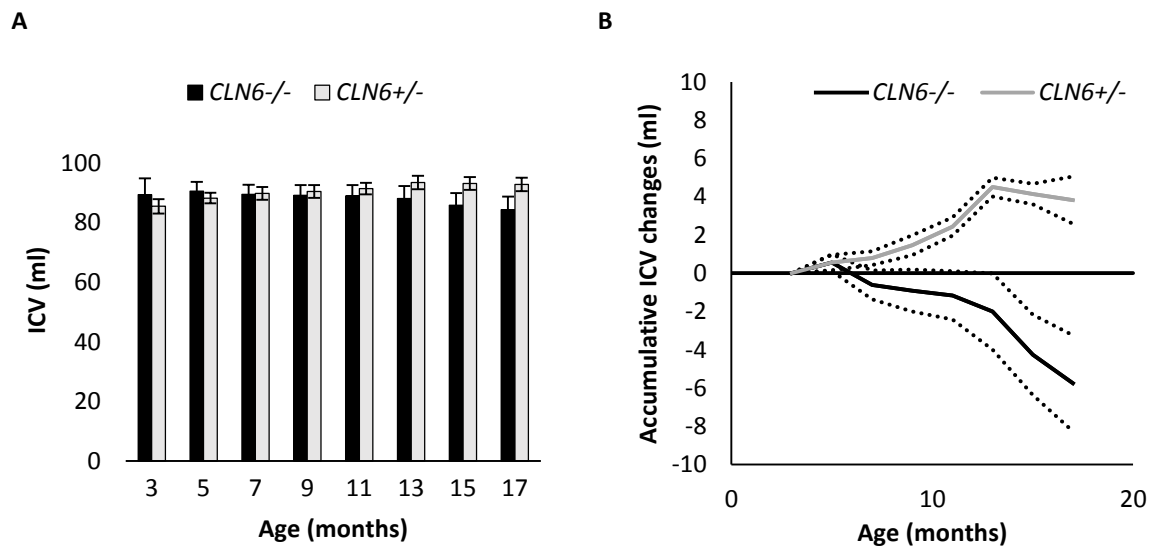

Figure 4.5: ICV development of CLN6 sheep

ICV development of *CLN6*^{-/-} and *CLN6*^{+/-} South Hampshire sheep between 3 and 17 months (for *n* see **Table 5.1**).

A) Mean ICV \pm SEM at different ages. **B)** Mean accumulative ICV gain or loss (\pm SEM, dotted lines) from 3 months of age.

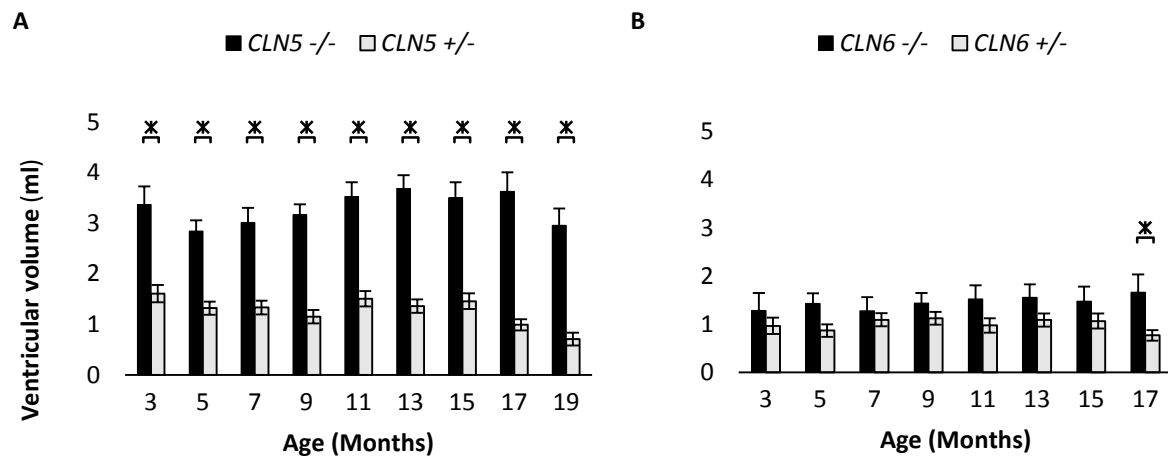

Figure 4.6: Cerebroventricular volumes of CLN5 and CLN6 sheep

Volumes of intracerebral ventricles (lateral and third ventricles combined) of *CLN5*^{-/-} and *CLN6*^{-/-} animals and heterozygous controls (for *n* see **Table 5.1**). A) Mean ventricular volumes (\pm SEM) of *CLN5*^{-/-} and *CLN5*^{+/-} animals. B) Mean ventricular volumes (\pm SEM) of *CLN6*^{-/-} and *CLN6*^{+/-} animals. Significance indicated with * where $P \leq 0.05$.

4.5 DISCUSSION

Neuroimaging has been part of disease monitoring in ovine NCL research for a long time but, until recently, the methods were basic and mainly focused on time-point analysis rather than longitudinal monitoring of individual animals. This study set out to improve and automate methods of image analysis, establish the relationship between the reduction of ICV and brain atrophy and describe the pattern of ICV change in CLN5 affected Borderdale, CLN6 affected South Hampshire, and unaffected control sheep.

The range of the radio-densities of brain tissue and CSF spaces in NCL affected sheep and unaffected controls were identified to improve and partly automate image analysis. Increased radiodensity, measured in HU, of brain tissue was observed in affected animals compared with controls and this has also been described in other models of both ovine and canine NCL (Armstrong et al., 1983; Woods et al., 1993). The specific gravity of brain tissue, however, was not increased in affected animals compared with controls, which stands in contrast to the description of brains at *post mortem* examination, where the brains of NCL affected sheep appear firmer than those of normal sheep (Jolly et al., 1989). The range of HU values representing brain tissue and CSF spaces reported here are in close agreement with findings from similar investigations in humans, where the mean HU value of grey matter was 39, that of white matter 32 and that of CSF ranged between -5 and 20 (Arimitsu et al., 1977; Hacker & Artmann, 1978). These results have enabled semi-automated analyses of CT scans for longitudinal monitoring of treatment trials.

The comparison between CT based volumetric measurements of the cranial vault and brain volume measured by water displacement yielded satisfying results. The ratio of ICV to brain volume in normal sheep was close to 1 in this study. However, the ratio for NCL affected animals was 1.06, which was larger than in normal sheep and the measurements therefore show a gap between the ICV and brain volume. The reduction of ICV in NCL affected animals that was seen in the present study supports the theory of an ongoing ossification of the skull in these animals, however the larger ratio of ICV to brain volume shows that the brain atrophy preceded the ossification and that therefore the ossification was not a causative reason for brain atrophy, but rather a symptom of it. An increased space between the atrophied brain and the cranial vault of NCL affected sheep has been reported earlier (Cook et al., 2002).

The trend of increased accumulative growth of the parietal and frontal bones of NCL affected animals found in the present study is supported by *post mortem* observations and is in line with the decrease of ICV in NCL affected animals presented here. However, the mechanism, molecular background and regionality of the skull thickening are still poorly understood, and the current study

was limited by low image quality and spatial resolution. In human NCLs and other forms of dementia, remodelling of the skull is unusual and is mainly seen as part of diseases that also affect other parts of the skeleton like mucopolysaccharidosis and other skeletal dysplasias (Jelin et al., 2017). More detailed investigation into the molecular mechanism and the regional changes are needed to fully understand the dynamics of ICV changes in ovine NCL or NCL in other species.

Overall, the measurements of ICV, brain volume and specific gravity reported here are similar to those found by others. Previous studies have used a volumetric measurement device to determine the displacement volume of different tissues of the human head and found that the human brain tissue density was $1.08 \pm 0.003 \text{ g/cm}^3$ (Barber et al., 1970). Others have estimated the total brain volume of six domestic sheep based on their fresh brain weight and an assumed brain tissue density of 1.036 g/cm^3 , which resulted in an estimated brain volume range from 96.4 to 120.7 ml (Ebinger, 1974).

It has long been established that both CLN5 and CLN6 affected sheep exhibit a loss of brain size (Jolly & West, 1976; Jolly et al., 1982, 2002), nevertheless longitudinal monitoring is essential to describe the rate of this change. As the brain size is greatly affected by overall body size (Ebinger, 1974; Courchesne et al., 2000; Edland et al., 2002), large individual variations were also expected in the measurements of ICV, which might overshadow disease effects. Assessment of the rate of change instead of actual volumes (**Figure 4.4** and **Figure 4.5**) yield a better understanding of disease mechanisms by eliminating the effects of initial body and brain sizes. This becomes particularly clear when comparing the mean ICV data of CLN5 Borderdale and CLN6 South Hampshire sheep, which are two breeds that differ in both build and size. In this trial, *CLN5*^{-/-} animals could easily be distinguished from *CLN5*^{+/-} animals based on ICV at three months (**Figure 4.4**). This was not possible in CLN6 animals until the very end of the trial period, as the mean ICV of CLN6 affected animals was similar to that of controls for longer (**Figure 4.5**). However, the patterns of ICV change in different genotypes become obvious when analysing the accumulative change instead of the mean volume. With this, it is possible to distinguish affected animals from controls from a young age. For both CLN5 and CLN6 sheep, this trial showed that the ICV of affected animals only changed minimally until the approximate age of 10 months, which can be described as an absence of gain rather than an active loss, while the ICV of control animals steadily increased throughout the same period. After this ICVs were reduced in both *CLN5*^{-/-} and *CLN6*^{-/-} animals, while the ICVs of control animals plateaued.

The volumes of the third and lateral ventricles of all four genotypes stayed relatively stable throughout the entire trial period. The ventricular volumes of *CLN5*^{-/-} animals were larger than those

of controls and a similar trend was observed in *CLN6*^{-/-} animals, however, this was only significant in the very end of the trial period. Overall, ventricular enlargement was more pronounced in *CLN5*^{-/-} animals than in *CLN6*^{-/-} animals, which may indicate a different pattern of brain atrophy in the different types of ovine NCL. Recently, a high-resolution sheep brain MRI atlas has been established based on the brains of 18 sheep and the study found the mean volume of the lateral and third ventricles combined was approximately 4.9 ml (Ella & Keller, 2015; Ella et al., 2017). The results presented here indicate that the resolution of the CT scanner used is not sufficient to accurately discriminate tissue borders for small CSF filled spaces, as the range of measurements was wide and the ventricular volume of individual sheep in this study could change dramatically between study dates.

4.6 CONCLUSION

- The CT based measurement of intracranial volume is a valid surrogate measure for brain size in both normal and NCL affected sheep.
- The ossification of the cranial vault is increased in ovine NCL.
- The pattern of change of intracranial and cerebroventricular volumes of healthy sheep and sheep with ovine NCL have been described.
- These volumetric measures follow the clinical development of ovine NCL and are promising tools to use in the assessment of therapy trials.

5 ELECTRORETINOGRAPHY AND FUNDUS PHOTOGRAPHY IN OVINE NCL

5.1 INTRODUCTION

Since the eye develops as an evagination of the diencephalon in the early development of the nervous system in vertebrates, the retina is essentially an extension of the brain (Chow & Lang, 2001). It is therefore not surprising that blindness is a defining feature of ovine as well as human NCL. In the human disease, blindness is often one of the first presenting clinical signs (Haltia, 2003; Weleber et al., 2004). Blindness in NCL consists of a central and a peripheral component, as both the visual cortex and the retina are affected. The primary visual cortex in sheep shows significant reduction in grey matter thickness that is relatively consistent within all three types of ovine NCL (i.e. Merino CLN6, South Hampshire CLN6 and Borderdale CLN5) (Mayhew et al., 1985; Cook et al., 2002; Oswald et al., 2005; Mitchell, 2016; Chapter 3). In both humans and sheep, retinal involvement leads to an almost complete loss of rods, cones, outer nuclear layer and outer plexiform layer, whereas the inner layers of the retina are spared from the atrophy (Goebel et al., 1974; Jolly et al., 1982; Graydon & Jolly, 1984; Mayhew et al., 1985). Sheep have a mixed retina type similar to humans (Nilsson et al., 1973).

Electroretinography (ERG) is used to measure electrical potentials arising from the retina when subjected to a light stimulus. By using a surface electrode placed on the cornea as well as a reference and an earth electrode placed on the skin around the eye, these potentials can be detected and displayed on an oscilloscope. The reading consists of an a-wave that indicates the stimulation of the photoreceptors, a b-wave that originates from the post-synaptic bipolar cells of the inner retina and a c-wave that arises from the retinal pigment epithelium and photoreceptors (**Figure 5.1**) (Brown & Wiesel, 1961; Brown, 1968). For each wave two measurements can be obtained. One is the latency, which is the duration of time from the stimulus until the peak of the response, and the other is the amplitude that describes the size of the response (**Figure 5.1**). Rod photoreceptors are stimulated in dim light, or in scotopic conditions, whereas cone photoreceptors respond mainly under background illumination, in photopic conditions. Therefore, different states of adaptation (i.e. light or dark adaptation) of the retina (or the patient) can be used to test these two systems individually.

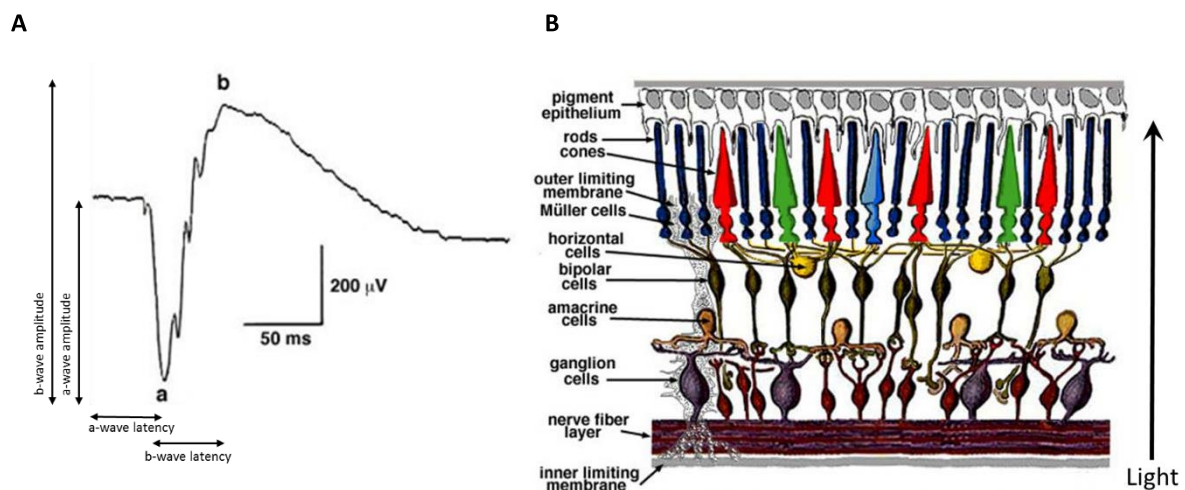

Figure 5.1 The components of the electroretinogram (ERG)

A) Example of a human ERG recording. **B)** Schematic drawing of the human retina (both modified from Webvision, <http://webvision.med.utah.edu/>). The a-wave (**a**) of the ERG originates in the photoreceptor cells (rods and cones), the b-wave (**b**) originates in the postsynaptic cells (e.g. Müller cells, horizontal cells, bipolar cells). Latency (time from flash to peak of the response, measured in milliseconds (ms)) and amplitude (size of the response, measured in micro volts (μV)) can be calculated on the recordings.

Abnormal or abolished ERGs are present in most forms of human NCL (Harden & Pampiglione, 1982; Weleber, 1998; Weleber et al., 2004) and as blindness is a defining feature of NCL in most species, ERGs can be performed in the model species as well. In a canine model of the late infantile form of NCL caused by mutations in the *CLN2* (*TPP1*) gene, affected animals had normal retinal function at 3 months of age, however by 7 months the b-wave amplitudes of the scotopic recording were reduced markedly, the dog was functionally blind and ERG responses continued to decline thereafter (Katz et al., 2008; Whiting et al., 2013). The a-wave amplitudes in *TPP1*^{-/-} dogs were relatively preserved and reductions of these were not seen until end-stage disease in all lighting situations. Mixed rod and cone recordings were reduced but still measurable at end-stage disease (Katz et al., 2008; Whiting et al., 2013). Graydon and Jolly (1984) performed a longitudinal study on *CLN6*^{-/-} sheep and unaffected controls, following these from 5 to 16 months of age. The study found that the b-wave amplitudes from the photopic ERG of *CLN6*^{-/-} animals followed those of normal sheep until an age of approximately 12 months of age, declining thereafter but still measureable in some animals at 16 months, however, the scotopic b-wave amplitudes were reduced earlier and were greatly diminished by 16 months. This was interpreted as a progressive loss of mainly rod photoreceptor cells (Graydon & Jolly, 1984).

Fundus photography is used in ophthalmological investigations to assess the appearance of the posterior segment of the eye and the retina. As the retina degenerates, it requires a smaller blood supply and the retinal blood vessels attenuate. Vessel attenuation is a common feature in human

NCL and has also been described in other species (Katz et al., 2008; Hainsworth et al., 2009). No systematic evaluation of the fundus has been performed in the ovine NCL models however attenuation of the retinal blood vessels was observed on funduscopy carried out in connection with a treatment trial (Mitchell et al., 2017).

5.2 AIM AND OBJECTIVE

The aim of this study is to explore the usefulness of electroretinography and fundus photography for longitudinal monitoring in ovine NCL research and to describe the development of retinal blindness using these techniques in CLN5 and CLN6 affected animals.

5.3 MATERIALS AND METHODS

5.3.1 Animals

All experiments were performed in accordance with the Lincoln University Code of Ethical Conduct for the Use of Animals and the New Zealand Animal Welfare Act 1999, and approved by the Lincoln University Animal Ethics Committee.

A total of 24 animals were included, consisting of two age groups: animals born in 2014 ($n = 12$) and in 2015 ($n = 12$). Each group contained $CLN6^{-/-}$ ($n = 3$) and $CLN6^{+/-}$ ($n = 3$) South Hampshire sheep, and $CLN5^{-/-}$ ($n = 3$) and $CLN5^{+/-}$ ($n = 3$) Borderdale sheep. All affected sheep ($n = 6$) in the 2014 group were rams whereas all unaffected sheep in the 2014 group ($n = 6$) were ewes. All sheep in the 2015 group were ewes. The methods were developed during the year of the study (2015) and the 2014 animals were not enrolled until after 11 months of age. All 2015 animals were studied from 3 months of age. Animal numbers at different ages are summarized in **Table 5.1**. The sheep were kept outdoors within their corresponding mobs on pasture. Prior to each ERG the sheep were brought indoors, fasted for 18-24 h and weighed. The sheep were held in a pen with artificial lighting until the ERGs were performed. On each day of ERG the sheep were anaesthetised by IV injection of a mixture of 0.8 mg/kg LW diazepam (Pamlin injection, Troy Laboratories NZ Pty Ltd, Auckland, NZ) and 17 mg/kg LW of ketamine hydrochloride (Phoenix Ketamine injection, Phoenix Pharm Distributors Ltd, Auckland, NZ). The sheep were intubated and placed on a wooden stretcher. Before the ERG was conducted, the sheep underwent CT scans of the brains described in Chapter 4. After the CT scans were completed, general anaesthesia was maintained by inhalation of isoflurane in oxygen (1.5% - 3% v/v to effect). To dilate the pupils, a drop of 1% tropicamide (Mydriacyl, 10 mg/mL; Alcon NZ Ltd, Auckland, NZ) was administered onto each eye at least 30 minutes before the ERG was conducted. Following recording of the ERGs, photographs of the fundi of both eyes were obtained using a hand-

held 'ClearView' fundus camera (Optibrand Ltd., Fort Collins, CO, USA). After this the sheep were extubated and taken to a padded wake-up area where they remained under observation until they had recovered. Finally, the sheep were returned outdoors to their corresponding mobs.

Table 5.1 Summary of numbers of animals used

Genotype Breed	Disease status	Age			
		3 – 9 months	11 months	13 – 15 months	17 months
<i>CLN5</i> ^{+/−} Borderdale	Unaffected	3	4	6	4
<i>CLN5</i> ^{+/−} Borderdale	Affected	3	6	6	6
<i>CLN6</i> ^{+/−} South Hampshire	Unaffected	3	5	6	5
<i>CLN6</i> ^{+/−} South Hampshire	Affected	3	6	6	5

5.3.2 Electroretinography

Electroretinography was conducted using an Eickemeyer Veterinary ERG system (Eickemeyer - Medizintechnik für Tierärzte KG, Tuttlingen, Germany). The live electrode was an ERG-Jet contact lens electrode (Fabrinal SA, La Chaux-De-Fonds, Switzerland) and the reference and earth electrodes were subdermal 12 mm x 29 gauge needle electrodes (LKC Technologies Inc., Gaithersburg, MD, USA).

A basic clinical protocol described in the Eickemeyer ERG manual was followed. Each eye was assessed separately, starting with the right eye. A 40 mm Barraquer speculum was used to keep the eye open. The ERG-Jet contact lens electrode was filled with sterile saline solution and placed on the eye. The reference electrode was placed approximately 1 cm lateral to the lateral canthus. The earth electrode was placed on the dorsal surface of the skull about 1 cm lateral to the midline towards the eye that was being measured. The skin was clipped and soaked in saline to improve conduction where both needle electrodes were placed. The flash was placed within 1 cm of the eye. Flash intensity was approximately 2-3 candela per square metre (cd/m²) with a white flash colour. Each reading consisted of the average of four consecutive flashes with a flash interval of 0.8 seconds. Following the Eickemeyer ERG handbook protocol, the first recording was performed with the ambient light turned on (referred to as 'light adaptation' from here). This resulted in a cone-dominated reading. Then the light was turned off and the second recording was performed immediately (referred to as 'zero minutes dark adaptation' from here). Finally, following five minutes dark adaptation, the third recording was performed (referred to as 'five minutes dark adaptation' from here). Both the zero minutes dark adaptation and the five minutes dark adaptation resulted in mixed-receptor responses. After this, the light was turned on again, and the left eye was prepared for recordings. A minimum time of 10 minutes was allowed between right and left eye

recordings to allow the left eye to become light adapted before ERGs were conducted. Only the a- and b-waves were assessed in the present study.

5.3.3 Data processing and statistical analysis

For statistical analysis, animals were grouped by breed and genotype (e.g. *CLN5*^{+/+}, *CLN5*^{-/-}, *CLN6*^{+/+}, *CLN6*^{-/-}) and the repeated measurements were allocated into age-groups (3 months, 5 months, 7 months, ..., 17 months). The ERGs were analysed with the provided software (Eickemeyer). The a- and b-wave latencies and amplitudes were measured for each eye for each type of adaptation (i.e. light adaptation, zero minutes dark adaptation, five minutes dark adaptation) and an average measure was calculated from both eyes. Means and corresponding SEM were calculated for each measurement for each genotype for each age. Two-way repeated measures ANOVAs were performed for each set of measurements to investigate the effects of time and disease status on the latencies and amplitudes of a- and b- waves respectively. Differences were regarded significant where $P < 0.05$.

5.4 RESULTS

5.4.1 Fundus photography

Fundus photography revealed obvious thinning of the retinal blood vessels in both *CLN5* and *CLN6* affected animals compared with controls (**Figure 5.2**). In both genotypes thinning could be observed from 11 months of age and was pronounced at the end of the trial period, 17 months.

5.4.2 Electroretinography

Disease status had an effect on the latencies of the b-waves after zero minutes of dark adaptation in *CLN5*^{-/-} and *CLN6*^{-/-} animals, where the latencies were consistently lower than those of controls throughout the entire trial period ($P < 0.05$). The b-waves of *CLN5*^{-/-} animals had a mean latency of 16.6 ± 0.3 ms compared with 18.3 ± 0.5 ms in *CLN5*^{+/+} controls and that of *CLN6*^{-/-} animals was 16.3 ± 0.3 ms compared with 18.3 ± 0.2 ms in *CLN6*^{+/+} controls. Neither disease status nor time had an effect on any of the other measures of latency.

The light adapted ERG showed a trend of a reduction of the b-wave amplitudes in *CLN5*^{-/-} sheep compared with controls and also the a-wave amplitudes tended to be reduced in older sheep (age > 15 months) (**Figure 5.3**). Although these trends were not significant in the repeated measures ANOVA, most affected animals were distinguishable from controls based on visual assessment of their ERG traces from between 9 and 11 months and most animals had near extinguished amplitudes at 17 months (**Figure 5.5**).

The a-wave amplitudes from the zero minutes dark ERGs from *CLN5*^{-/-} animals were significantly reduced from 11 months onward, however the b-wave amplitudes were already distinguishable as lower than those from controls at 9 months (**Figure 5.3**). When comparing the ERGs visually, it was possible to identify affected animals from between 7 and 9 months of age based on the zero minutes dark adaptation ERG, and nearly extinguished amplitudes were seen from 15 to 17 months (**Figure 5.5**).

The five minutes dark adaptation ERG of *CLN5*^{-/-} animals showed similar results to the zero minutes dark adaptation (**Figure 5.3**). The control animals had less stable a-wave amplitude measurements and thus the trend of reduction of amplitude in *CLN5*^{-/-} animals did not become significant until 13 months of age, although the traces from affected sheep were visually distinguishable from those of controls after around 7 months of age (**Figure 5.5**). The amplitudes of b-waves from affected animals after 5 minutes of dark adaptation were visually distinguishable as lower than those from controls at 7 months and were significantly reduced from 9 months and onwards (**Figure 5.3** and **Figure 5.5**).

Overall, *CLN6* animals showed similar changes in their ERGs to those recorded from *CLN5* animals. The a-wave amplitudes of *CLN6*^{-/-} animals were stable throughout most of the trial period but became reduced after 15 months of age and extinguished amplitudes were seen in some animals after this age (**Figure 5.4** and **Figure 5.6**). The b-wave amplitudes of light adapted ERGs showed an ongoing reduction throughout the entire trial period which became significant after 11 months of age. Extinguished amplitudes were seen between 15 and 17 months (**Figure 5.6**). The zero minutes dark adaptation ERGs, taken immediately after the lights were turned off, had reduced amplitudes for both a- and b-waves early in the trial period (**Figure 5.4**) and the amplitudes were nearly extinguished between 13 and 17 months (**Figure 5.6**). The five minutes dark adaptation ERGs showed a similar pattern, with amplitudes from *CLN6*^{-/-} animals tending to be lower than those from *CLN6*^{+/-} animals from 5 months of age. However, a distinct drop in amplitude in ERGs from *CLN6*^{-/-} animals was seen between the measurements at 9 and 11 months (**Figure 5.4**). Extinguished amplitudes became evident in the same timeframe as in the zero minutes dark adaptation ERGs (**Figure 5.6**).

In both *CLN5*^{-/-} and *CLN6*^{-/-} sheep all ERG readings showed great individual variation. Some animals had abolished ERGs by 13 months, others still had recordable ERGs at 17 months of age when the trial ended.

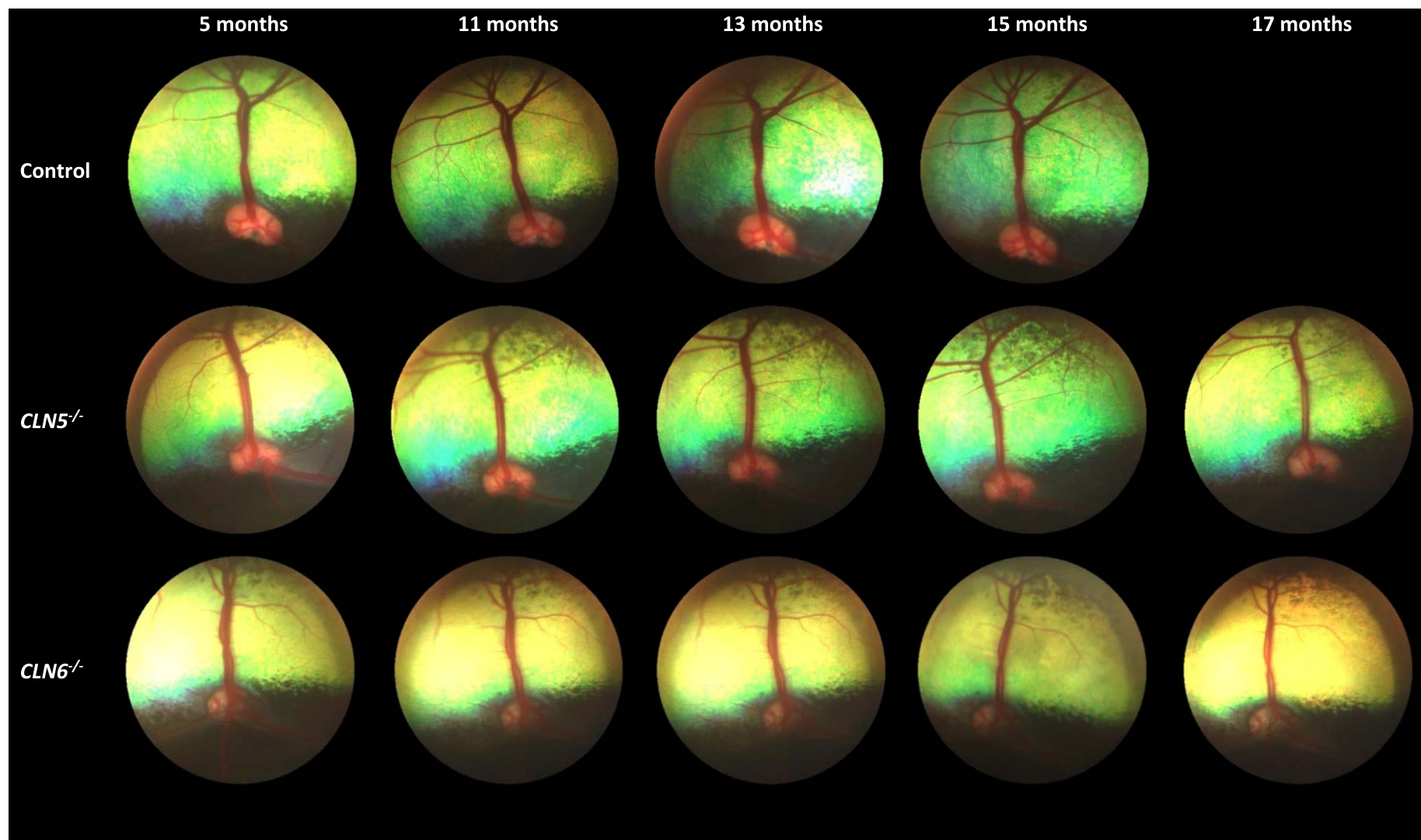

Figure 5.2 Fundus photography in ovine NCL

Fundus photographs were obtained bi-monthly from 3 to 17 months. Displayed here are photographs from 5 months and 11 – 17 months of a representative *CLN5*^{-/-} and a *CLN6*^{-/-} sheep as well as a control sheep (months 5, 11, 13 and 15). Attenuation of the retinal vessels is evident in affected animals of both genotypes from 11 months and pronounced at the end of the trial at 17 months.

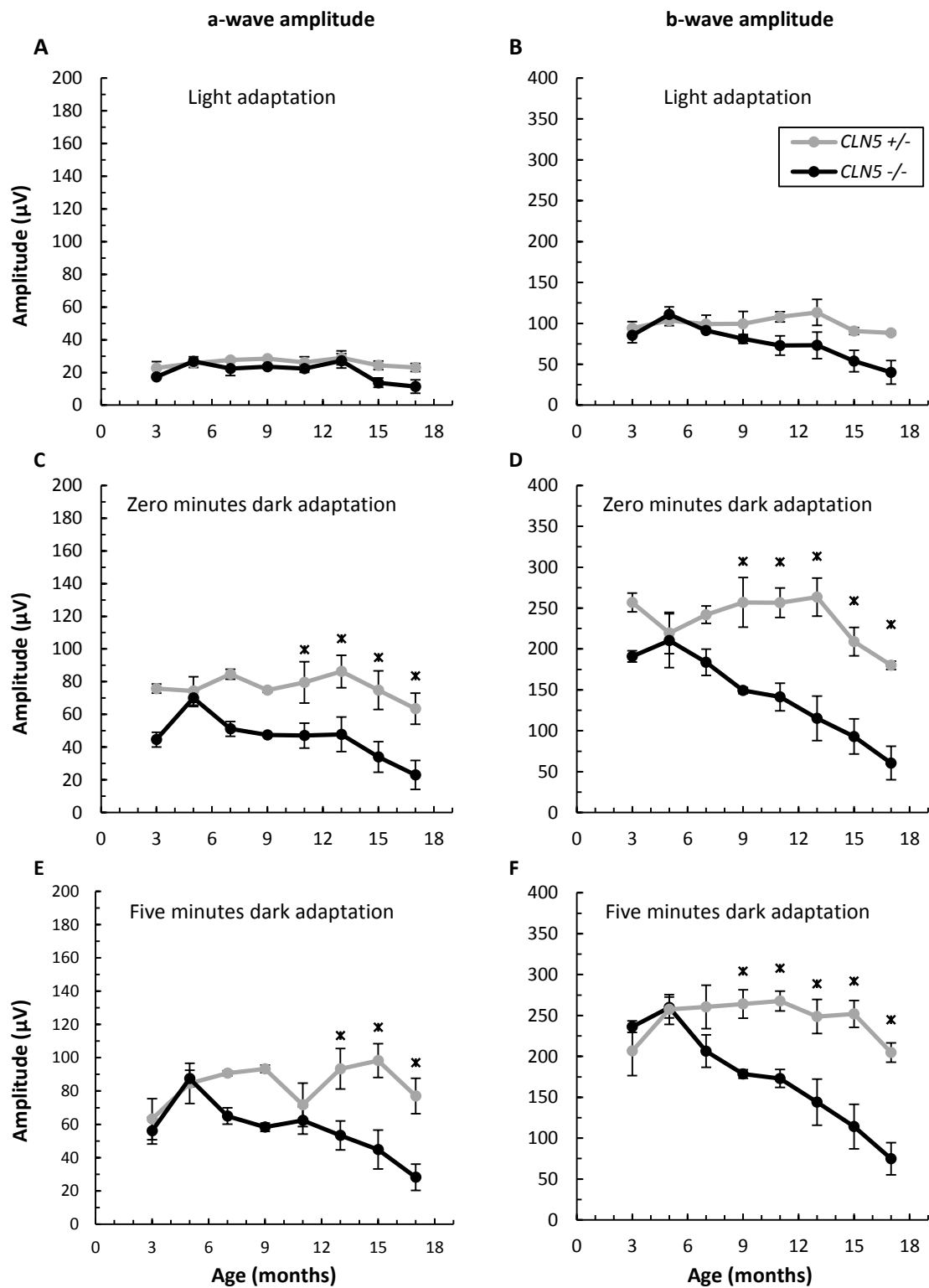

Figure 5.3 Mean amplitudes of electroretinography (ERG) a- and b-waves in CLN5 sheep

Mean amplitudes (\pm SEM) from CLN5 affected ($CLN5^{-/-}$) and unaffected controls ($CLN5^{+/-}$) at different ages. For n see **Table 5.1**. Left column shows a-waves, right column shows b-waves. Light adapted ERGs were obtained first (**A**, **B**), followed by a measurement immediately after the light was turned off (**C**, **D**) and one after five minutes of dark adaptation (**E**, **F**). * indicates where $P < 0.05$ after repeated measures ANOVA.

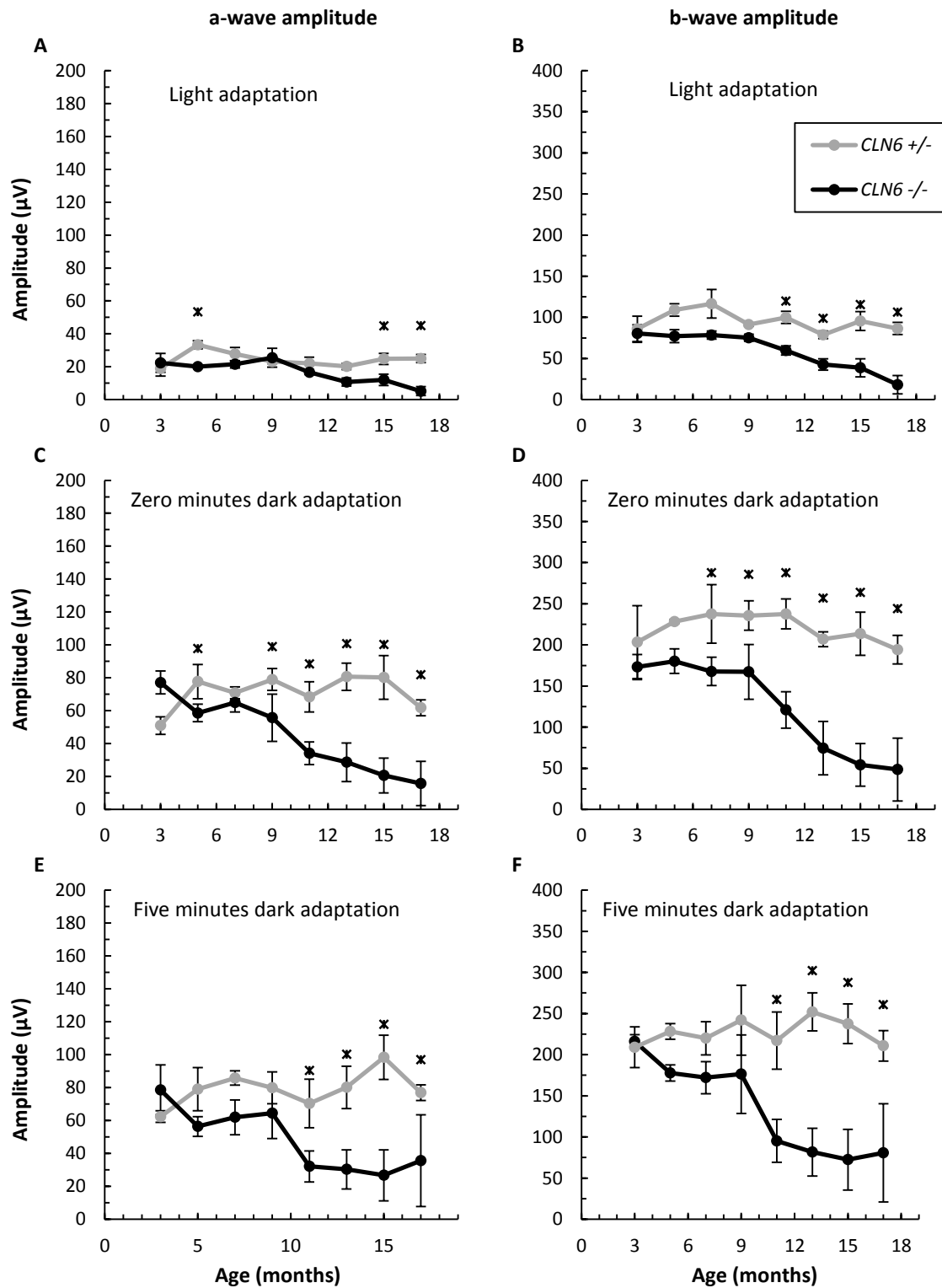

Figure 5.4 Mean amplitudes of electroretinography (ERG) a- and b-waves in CLN6 sheep
Mean amplitudes (\pm SEM) of *CLN6* affected (*CLN6*^{-/-}) and unaffected controls (*CLN6*^{+/-}) at different ages. For *n* see **Table 5.1**. Left column shows a-waves, right column shows b-waves. Light adapted ERGs were obtained first (**A**, **B**), followed by a measurement immediately after the light was turned off (**C**, **D**) and one after five minutes of dark adaptation (**E**, **F**). * indicates where *P* < 0.05 after repeated measures ANOVA.

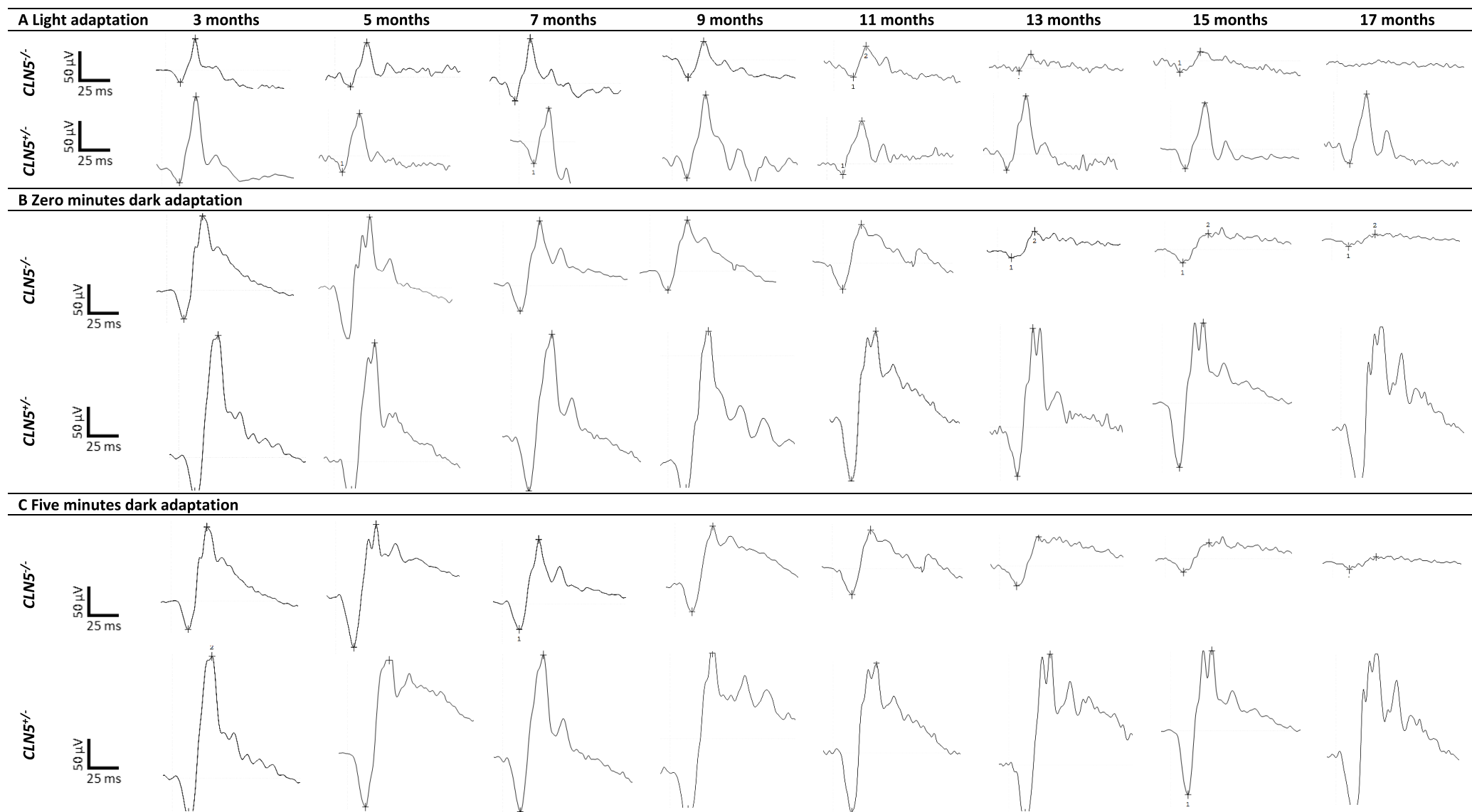

Figure 5.5 Individual electroretinography (ERG) traces from *CLN5* animals at different ages

Representative individual ERG traces from *CLN5^{-/-}* and *CLN5^{+/-}* sheep at different ages in different lighting situations. **A)** ERGs obtained in ambient lighting, **B)** ERGs obtained immediately after light was turned off, **C)** ERGs obtained five minutes after light was turned off.

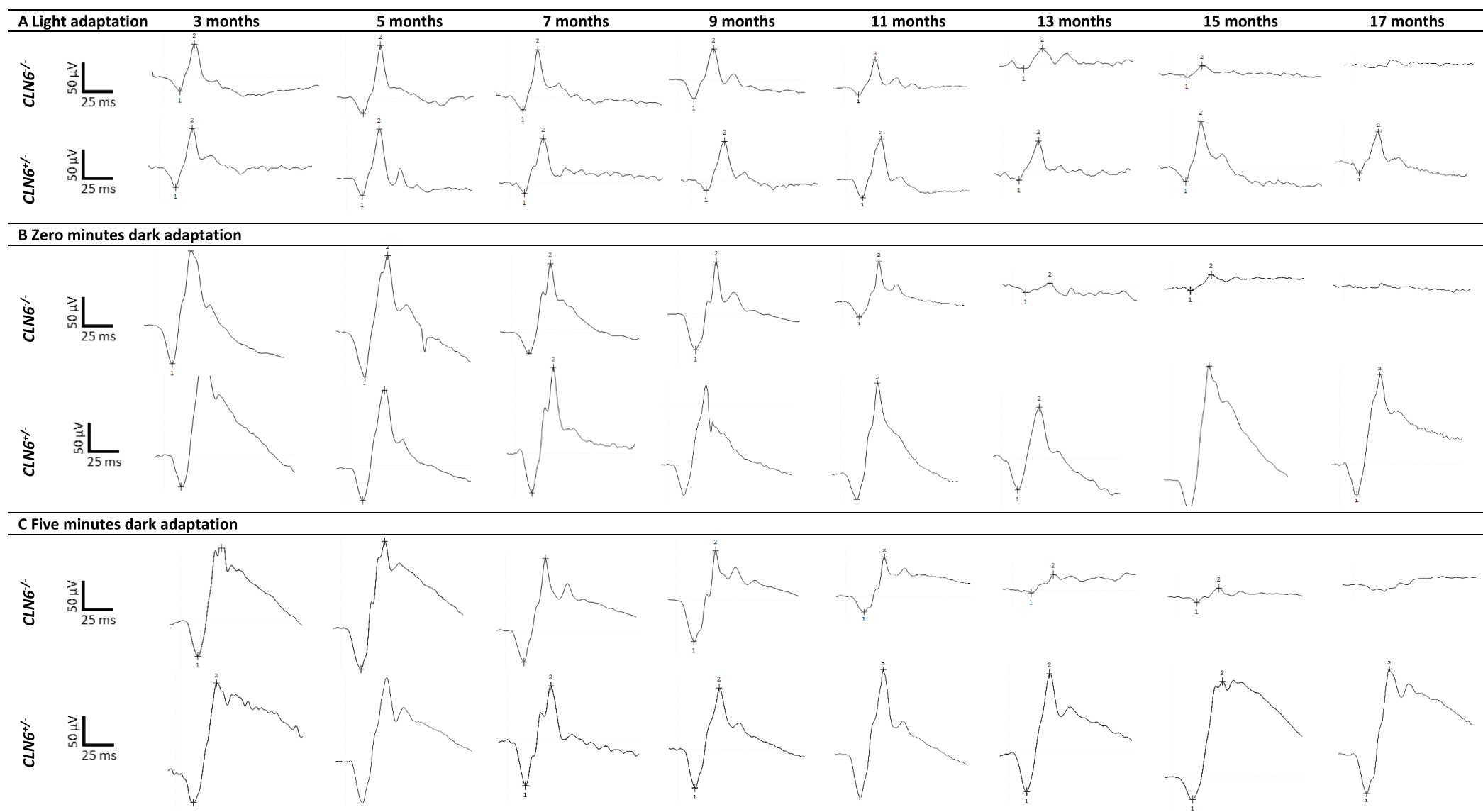

Figure 5.6 Individual electroretinography (ERG) traces from CLN6 animals at different ages

Representative individual ERG traces from *CLN6^{-/-}* and *CLN6^{+/-}* sheep at different ages in different lighting situations. **A)** ERGs obtained in ambient lighting, **B)** ERGs obtained immediately after light was turned off, **C)** ERGs obtained five minutes after light was switched off.

5.5 DISCUSSION

This study has shown electroretinography and fundus photography to be useful quantitative and qualitative measures of progressive retinal degeneration accompanying the onset and progression of ovine NCL.

Blindness is a defining feature of human as well as ovine NCL. Recent and ongoing treatment trials for ovine NCL are yielding promising results for viral mediated gene replacement therapy, preventing or halting brain atrophy, but retinal degeneration leading to blindness continues (Mitchell et al., 2017). Because the retina can be considered as the most distal part of the CNS as far as viral mediated gene therapy is concerned, ocular delivery of gene therapy is likely to be needed to avert retinal atrophy. In the light of future ocular gene injection trials, valid and practical protocols for longitudinal monitoring of disease development and treatment efficacy are going to be required. The results presented here describe gradual and ongoing retinal degeneration in both the ovine CLN5 and CLN6 disease. A previous ERG investigation of the pattern of retinal degeneration in CLN6 sheep revealed a progressive loss of rod photoreceptor function (Graydon & Jolly, 1984). However, the present results provide a comprehensive picture of retinal functional changes occurring in two ovine models of NCL, CLN5 Borderdale and CLN6 South Hampshire, plus the additional information provided by systematic funduscopy.

The only change in appearance of the fundus observed in this study was attenuation of the retinal vasculature, indicating retinal degeneration. This is the first description of retinal vascular attenuation in ovine NCL and contrasts previous descriptions where vascular attenuation was not seen in *CLN6*^{-/-} sheep (Graydon & Jolly, 1984; Mayhew et al., 1985). This differs from reported findings in several forms of canine NCL, where increased granularity in the mid-peripheral and peripheral tapetal fundus has been described (Katz et al., 2008; Whiting et al., 2015). No other changes in overall fundus appearance were observed in the sheep. However, changes in fundus appearance in NCL tend to be highly individual and vary greatly between patients and disease types, with signs ranging from mild to marked vessel attenuation, and from no changes in appearance to both increased and decreased pigmentation, granularity and mottling of the fundus (Goebel et al., 1974; Weleber et al., 2004; Hainsworth et al., 2009). In the light of the very consistent results from the ERG study presented here, along with the inability to develop a quantitative measure for assessing the images, it is questionable whether the fundus photography in these sheep has yielded any significant additional information that would assist in the monitoring of ovine NCL progression and potential treatment efficacy.

The ERG results revealed that in both CLN5 and CLN6 affected animals, light adapted b-wave amplitudes were affected by disease status earlier and to a greater extent than a-wave amplitudes. Nevertheless, completely extinguished light adapted ERGs were recorded from some CLN5 and CLN6 affected animals towards the end of the trial period, indicating that the a-wave also becomes extinct in advanced disease. The two mixed receptor measures (zero minutes and five minutes dark adaptation) provided more conclusive information than the light adaptation measures. Both a- and b-wave amplitudes of affected animals were distinguishable from those of controls relatively early in the trial period when comparing the mixed receptor responses. These results are supported by histological and ultrastructural findings described by Graydon and Jolly (1984), who noted that the loss of rod photoreceptor cells preceded that of cones and was more severe. This suggests that a more rod-driven ERG response (i.e. after dark adaptation) would show the effect of retinal atrophy earlier than a cone driven, light adapted ERG, and this is evident from the present study.

The patterns of change of the ERG responses presented here differed between the CLN5 and CLN6 affected animals and this was particularly obvious in the five minutes dark adapted measures. In *CLN5*^{-/-} animals the amplitudes of both a- and b-waves of these ERG measures followed an almost linear pattern of decline having started already at 5 months of age. On the other hand, the amplitudes of both a- and b-waves in *CLN6*^{-/-} animals resembled those of control animals until approximately 9 months of age followed by a sudden reduction that was observed at 11 months of age and amplitudes stayed reduced for the remainder of the trial period.

Differences in the pattern of changes of vision and cognition between the *CLN6*^{-/-} and the *CLN5*^{-/-} animals have been identified in other studies and therefore a difference in the pattern and time course of retinal degeneration would be expected between the two types of disease in sheep (Mitchell, 2016; Mitchell et al., 2017). In *CLN5*^{-/-} sheep the earliest observations of behavioural changes were made from 5 – 6 months and in *CLN6*^{-/-} sheep from 7 – 8 months (Mitchell, 2016; Mitchell et al., 2017). Initial signs are apprehensive walking, ducking of the head when passing through gateways or narrow races, reduced spatial awareness and struggling when moving between sun and shade areas or areas with different types of flooring (Mitchell, 2016; Mitchell et al., 2017). These signs worsen until the sheep's cognitive and visual capabilities are severely affected from between 12 and 14 months. Visual acuity tests such as menace and dazzle responses and corneal, palpebral and pupillary light reflexes are severely reduced from about one year of age in *CLN5*^{-/-} animals and from 14 months of age in *CLN6*^{-/-} animals (Mitchell, 2016; Mitchell et al., 2017). A maze test has been developed to test cognitive and visual function in ovine NCL (Mitchell, 2016; Mitchell et al., 2017; Martin Wellby, unpublished data). In this maze test, which is based on the sheep's

flocking instinct, the sheep have to negotiate their way through a series of gates to reach their flock-mates. *CLN5*^{-/-} and *CLN6*^{-/-} animals start to fail the maze test at about the same age, on average around 14.6 months (± 0.3 , $n = 7$) and 14.8 months (± 0.7 , $n = 9$) respectively, and are unable to complete the maze at the same age, approximately 16.4 months (± 0.6 , $n = 8$) and 15.7 (± 0.7 , $n = 9$) months respectively (Mitchell, 2016; Mitchell et al., 2017; Martin Wellby, unpublished data). The time course of changes affecting vision and cognition is shown in **Figure 5.7**. Clinical signs of blindness can be seen earlier in *CLN5*^{-/-} animals, yet it appears the development of blindness is shorter and faster in *CLN6*^{-/-} once it becomes detectable. The onset of reduced cognition and impaired vision in both disease types described through clinical assessment and maze testing precedes the complete loss of retinal reactivity measured by ERG. This indicates the importance of other components of vision, such as afferent pathways, the visual cortex and other central regions of the brain, for the development of blindness in ovine NCL.

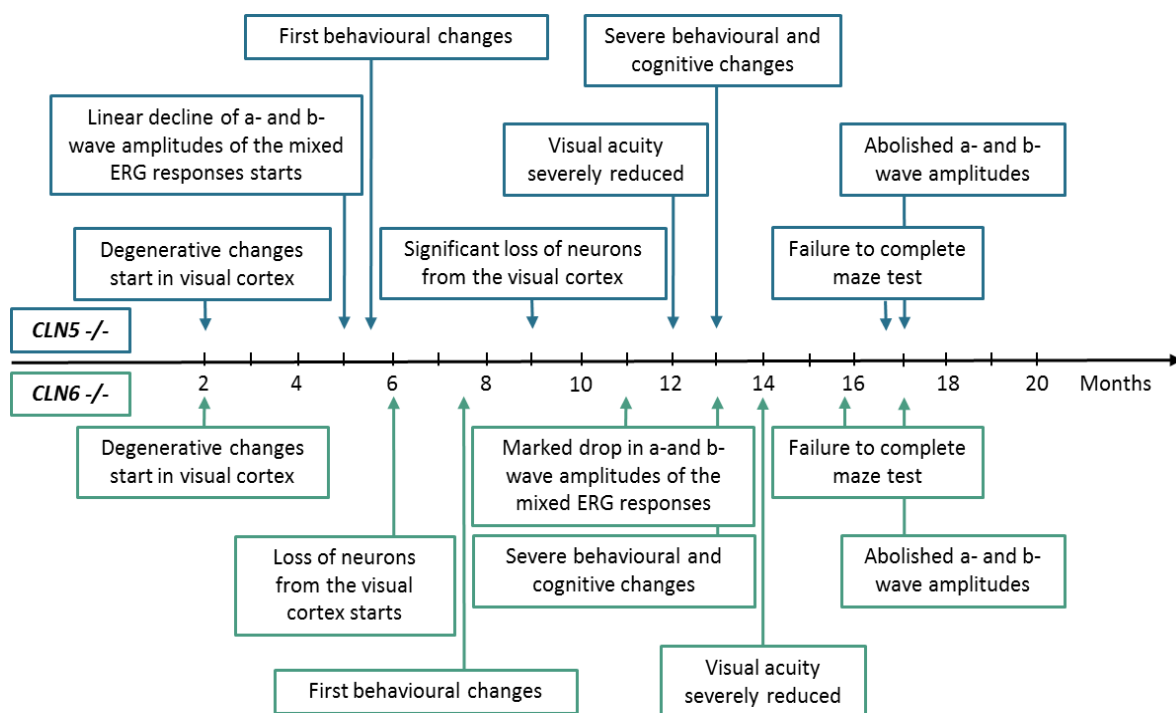

Figure 5.7 Timeline of changes of cognition and vision in *CLN5*^{-/-} and *CLN6*^{-/-} sheep

Collated information from the present study and others on the course of change in cognition and development of blindness in *CLN5*^{-/-} sheep (blue) and *CLN6*^{-/-} sheep (green) over time (Oswald et al., 2005; Mitchell, 2016; Mitchell et al., 2017; Nadia Mitchell, personal communication, Martin Wellby, personal communication)

The primary visual cortex (V1) is one of the regions of the ovine brain that is affected most profoundly and earliest by the neuropathological changes in ovine NCL (Oswald et al., 2005; Mitchell, 2016; Chapter 3). Degenerative changes are already evident in this region at two months of

age in both *CLN5*^{-/-} and *CLN6*^{-/-} sheep and a loss of neurons from the visual cortex is can be detected from 6 months in *CLN6*^{-/-} animals and is significant at 9 months in *CLN5*^{-/-} animals (Oswald et al., 2005; Mitchell, 2016). These histological findings in combination with observations of the animals in the field, cognitive and clinical testing, plus ERG and funduscopy results can be used to differentiate the central blindness caused by cerebrocortical atrophy from the peripheral blindness caused by retinal degeneration. Because the early clinical manifestations of blindness considerably precede the age of non-recordable ERGs in both *CLN5*^{-/-} and *CLN6*^{-/-} animals, it could be argued that the early blindness is caused by atrophy of the visual cortex rather than being attributable to atrophy of the retina. Furthermore, the inability of affected sheep to complete the maze test almost coincides with the time of abolished or at least greatly reduced ERG recordings, indicating complete loss of retinal reactivity at this later stage of disease progression (**Figure 5.7**). In contrast, other authors claim that a different course of events describes the development of central and retinal blindness. von Schantz et al. (2009) have reported neuronal loss in the primary visual cortex of *CLN5* deficient mice that coincides with the onset of blindness in these mice and Leinonen et al. (2017) postulate that this is a symptom of the retinal degeneration rather than a primary cause of blindness in these mice. However, the present results and the development of visual and cognitive changes described above suggest a different pattern, in which atrophy of V1 precedes retinal degeneration. A possible explanation of the pattern of the development of visual loss seen in ovine NCL could be what is termed blindsight in humans. Blindsight refers to a situation where patients with central blindness caused by damage to one or both V1 are able to react unconsciously to visual stimulus presented in the damaged visual field without consciously recalling seeing the visual stimulus (Pöppel et al., 1973; Weiskrantz et al., 1974). Observations have been made on a human patient with bilateral loss of V1 after two strokes, who appeared clinically blind but was still able to negotiate his way through a corridor without hitting obstacles that were placed in the way (de Gelder et al., 2008). Studies in monkeys have shown that after unilateral removal of V1, the monkeys were still noticing a light stimulus, which was indicated by involuntary eye movement towards the stimulus, however they were not performing a learned response to indicate conscious recognition of the stimulus (Cowey & Stoerig, 1997). The explanation of blindsight remains inconclusive and has been reviewed in detail elsewhere (Overgaard, 2012). Nevertheless, some aspects of blindsight could explain the early clinical manifestations of blindness in ovine NCL, where visual acuity is reduced while some awareness of surroundings is still present.

5.6 CONCLUSION

- The current study has shown that ERG is an invaluable tool for monitoring the progression of retinal degeneration in ovine NCL.
- Fundus photography provides corroborative evidence of the retinal degeneration in Batten sheep but does not have sufficient resolution to become useful as an adjunct to ERG for this purpose.
- The course of development of retinal changes differs between ovine CLN5 and CLN6 disease.
- These measurements enable some differentiation to be made between retinal and central causes of blindness in ovine NCL.
- ERG will be useful for monitoring the effectiveness of ocular gene therapy.

6 PILOT STUDY FOR LONGITUDINAL MAGNETIC RESONANCE IMAGING IN OVINE NCL

6.1 INTRODUCTION

Magnetic resonance imaging (MRI) is commonly used in the diagnosis and monitoring of human NCL. Typical findings are diffuse brain atrophy, regional cortical thinning and signal changes in the white matter and thalamus (Autti et al., 1992; Dyke et al., 2013; Jadav et al., 2014). With growing interest in sheep models for translational research (section 1.1), the use of imaging modalities such as CT and MRI has also increased in sheep. For example MRI in sheep has been used to visualize the development of the pituitary gland (Carroll et al., 2007), to study the effects of gonadotrophin-releasing hormone agonist on brain development (Nuruddin et al., 2013) and to study focal epilepsy (Opdam et al., 2002). Furthermore, MRI has been used in sheep for stereotaxic guidance of neurosurgery in a stroke model and during acquisition of brain stem biopsies (Dreyer et al., 2012; Staudacher et al., 2014), and in a dog model of CLN2 disease for stereotaxic placement of intracerebroventricular catheters for the delivery of enzyme replacement therapy (Katz et al., 2008). Recently, an attempt has been made at a longitudinal MRI study of CLN6 disease in South Hampshire sheep to investigate the pattern of brain atrophy and potential regional differences hereof (Sawiak et al., 2015). The animals in this study were aged 17 to 18 months at enrolment and the final scan was performed at 22 to 23 months. Because of the late start of the study, brain atrophy was already pronounced at baseline scanning. The study found that only small numbers of animals were needed for statistical significance, as the differences between affected sheep and controls were large. The study used voxel based morphometry; for which study-specific ovine templates were created based on the animals included in the sample (Sawiak et al., 2015). In recent years, two ovine specific population-averaged MRI brain atlases have been created, facilitating group-wise investigations of ovine MRI. One is based on T1 weighted images from a total of 38 adult Merino sheep acquired on a 1.5 tesla (T) MRI scanner (Nitzsche et al., 2015). The atlas includes tissue probability maps (TPMs) for grey matter (GM), white matter (WM) and cerebrospinal fluid (CSF) of the cerebrum, but not for the cerebellum (Nitzsche et al., 2015). The other atlas is based on both T1 and T2 weighted scans from 18 sheep acquired on a 3 T MRI scanner (Ella & Keller, 2015). TPMs for GM, WM and CSF were created and subsequently a 3-D atlas of 25 external (cortical) and 28 internal (subcortical and ventricle) brain structures were generated, including the cerebellum (Ella & Keller, 2015; Ella et al., 2017).

6.2 AIMS AND OBJECTIVES

The aim of this study was to investigate the usefulness of MRI scanning in longitudinal monitoring of ovine NCL and to establish an image analysis pipeline to facilitate investigation of structural MR images. To achieve this, two pilot studies were performed and the two different ovine specific MRI atlases were applied to the data.

6.3 MATERIALS AND METHODS

All animal procedures were performed in accordance with the respective (NZ and Australia) animal welfare acts. Two MRI studies were included. The first study was performed on Merino CLN6 sheep at the University of Sydney, Australia provided by Dr Imke Tammen. The second was performed in collaboration with Dr Tracy Melzer at the New Zealand Brain Research Institute and University of Otago, Christchurch, NZ.

6.3.1 MRI studies conducted at the University of Sydney

The sheep were born at the University of Sydney farms at the Camden campus (New South Wales) in 2009 and 2010 and raised outdoors on pasture. CLN6 affected Merino sheep and unaffected age- and breed-matched controls were included. Their disease status was identified through direct DNA testing (section 2.1.2) (Tammen et al., 2006). Some sheep underwent three MRI scans, others were enrolled in the study later and received only one or two MRI scans. Sheep numbers and genotypes are summarized in **Figure 6.1**.

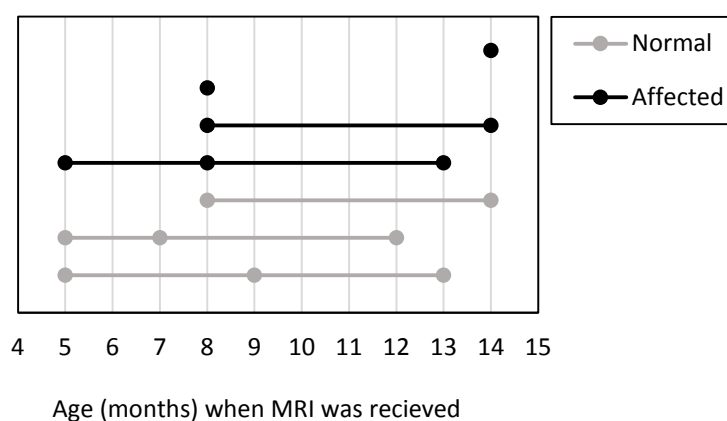

Figure 6.1 Summary of sheep enrolled in the MRI study at the University of Sydney at different ages
Each line represents one animal, each dot indicates the age(s) at which each animal received an MRI scan.

The sheep were transported on the same day or a day before MRI to the imaging facility where they were housed in indoor pens. Prior to MRI scanning they were pre-medicated with an intramuscular injection of diazepam (0.2 mg/kg LW) and morphine (0.3 mg/kg LW). Anaesthesia was induced by IV infusion of propofol (4-6 mg/kg LW to effect) followed by endotracheal intubation and maintenance of anaesthesia through inhalation of isoflurane in 100% oxygen (1.5% - 3% v/v to effect). Structural MR images were acquired with a T1-weighted, 3-D gradient echo acquisition (Echo time/repetition time (TE/TR) = 14/34 ms, flip angle = 65 degrees, acquisition matrix = 256×256×104, FOV= 230 mm, slice thickness = 0.9 mm, voxel size = 0.9×0.9×0.9 mm³, total scan time = 10:21 minutes) on a 0.25 T Esaote Vet-MR Grande scanner (Esaote SpA, Genoa, Italy). Dr Mariano Makara performed the MRI scanning. This study will be referred to as 'the Sydney study'.

6.3.2 MRI study conducted at the New Zealand Brain Research Institute

During the course of this project, a collaboration with the New Zealand Brain Research Institute (NZBRI) was established for the development of suitable protocols and procedures for longitudinal MRI scanning of sheep included in gene therapy trials. A total of 8 sheep of varying genotype and treatment status have received MRI scans on three different occasions. Results from one 15 months old CLN5 affected (*CLN5*^{-/-}) and one unrelated (*CLN5*^{+/+}) age matched control are presented here. The sheep were restricted from food and water for 12 h and transported to the NZBRI immediately before the MRI was conducted. They were anaesthetised by IV injection of a mixture of 0.8 mg/kg LW diazepam (Pamlin injection, Troy Laboratories NZ Pty Ltd, Auckland, NZ) and 17 mg/kg LW of ketamine hydrochloride (Phoenix Ketamine injection, Phoenix Pharm Distributors Ltd, Auckland, NZ) and placed in the MRI scanner in lateral recumbency. Structural MR images were acquired with a 3D T1-weighted, inversion recovery-prepared fast spoiled gradient recalled echo acquisition (BRAVO), tuned to brain tissue (TE/TR/ inversion time (TI) = 5.15/12.44/400 ms, Flip angle = 15 degrees, acquisition matrix = 256 × 256, FOW = 200 mm, slice thickness 0.8 mm, voxel size = 0.78 × 0.78 × 0.8 mm³) on a 3 T G HDxt Signa scanner using a closed-end 8 channel human head coil (General Electric, Fairfield, Connecticut, USA). Dr Tracy Melzer performed the MRI scanning. This study will be referred to as 'the NZBRI study'.

6.3.3 Image analysis

All image analyses were performed by Dr Tracy Melzer at the NZBRI using SPM8 (Statistical Parametric Mapping, Wellcome Department of Imaging Neuroscience Group, UCL, UK; www.fil.ion.ucl.ac.uk/spm) running in Matlab (R2014a, Mathworks, Massachusetts, USA). The images from the Sydney study were processed twice, using the two different ovine brain tissue probability maps (TPMs) and stereotaxic atlases (Ella & Keller, 2015; Nitzsche et al., 2015; Ella et al.,

2017). It has to be noted that the TPM from Nitzsche et al. (2015) does not include the cerebellum. Based on the results from the Sydney study, the images from the NZBRI study were analysed using the TPMs and atlas from Ella and Keller (2015) and Ella et al. (2017) only. Raw T1-weighted images from each sheep were manually reoriented to the template space and then co-registered to the sheep template using default parameters in SPM8. T1-weighted images were then intensity bias corrected, tissue classified into GM, WM, and CSF, and normalised within a unified model (Ashburner & Friston, 2005), utilizing the sheep specific TPMs. Tissue segments were modulated, thereby preserving actual tissue volumes. Modulated, normalized GM, WM, and CSF segments, in the standardized space of the sheep template, were further analysed. First, the total GM, WM, and CSF volumes were extracted and ICV was defined as the sum of the three tissue segments. Additionally, the ovine specific cortical atlas (Ella et al., 2017) was used to extract GM volume from the following regions, based on their relevance in the neuropathological cascade that was determined earlier (Chapter 3): Parietal cortex, occipital cortex, primary visual cortex, frontal association cortex, somatosensory cortex, primary motor cortex and cerebellar cortex.

6.3.4 Statistical analysis

Based on low animal numbers and only partly repeated measures (**Figure 6.1**), limited statistical power of the current study was expected. Based on the small sample size, all ages were pooled. Student's *t*-test was used for cross-sectional comparison between affected and controls and Cohen's *d* was calculated to evaluate effect sizes (section 2.2). Effect sizes were regarded as follows: 0.2 = small; 0.5 = medium, 0.8 = large; 1.3 = very large.

6.4 RESULTS

6.4.1 Sydney study

6.4.1.1 Segmentation

The results from both segmentations (based on Ella and Keller (2015) and based on Nitzsche et al. (2015)) are summarised in **Figure 6.2** and **Table 6.1**. These show a very large significant effect of disease status on total ICV regardless of which segmentation method was used. Both segmentations showed that the biggest loss of tissue occurred in the grey matter, followed by the white matter. The segmentation based on Ella and Keller (2015) showed a very large and significant effect of disease status on CSF volume, (Cohen's $d = 7.2$), which was increased in affected animals compared with controls. However, the segmentation based on Nitzsche et al. (2015) indicated no significant effect of disease status on CSF volume (Cohen's $d = 0.01$). It appeared that the ICV was increasing slightly over time when using the template by Ella and Keller (2015), whereas the measures based on the template by Nitzsche et al. (2015) indicated an initial increase of ICV followed by loss of ICV.

6.4.1.2 Regional measurements

Grey matter volumes from the parietal, occipital, primary visual, frontal associated, somatosensory, primary motor and cerebellar cortices and effect sizes of disease status on grey matter volumes are summarised in **Figure 6.3**. These regional results were consistent with the global results from the segmentation, showing that grey matter was reduced in CLN6 affected sheep compared with controls. Disease status had the largest effect on the parietal and primary visual cortices volumes, followed by the frontal associated, occipital, somatosensory, and the primary motor cortex. The effect of disease status on the volume of the cerebellar cortex was small and this effect was not significant. When assessing the change of grey matter volume in each of the regions of interest, it appeared that grey matter volume increased in both NCL affected and normal CLN6 Merino sheep over time.

Table 6.1 Effect of disease status on segmented brain tissue volumes of CLN6 merino sheep

Segmentation of MR images from CLN6 affected Merino sheep and controls based on TPMs from Ella and Keller (2015) and based on TPMs from Nitsche et al. (2015). Volumes were segmented into grey matter (GM), white matter (WM) and cerebrospinal fluid (CSF). Total intracranial volume (ICV) were calculated as sum of the three. Significance was investigated by Student's t -test and effect sizes were calculated as Cohen's d . $P \leq 0.05$ was regarded as significant. Effect sizes were regarded as: 0.2 = small; 0.5 = medium, 0.8 = large; 1.3 = very large.

	Based on Ella and Keller (2015)		Based on Nitzsche et al. (2015)	
	Effect size	P -value	Effect size	P -value
ICV	-6.5	< 0.001	-7.7	< 0.001
GM	-6.7	< 0.001	-8.7	< 0.001
WM	-6.5	< 0.001	-3.6	0.001
CSF	7.2	< 0.001	0.01	0.5

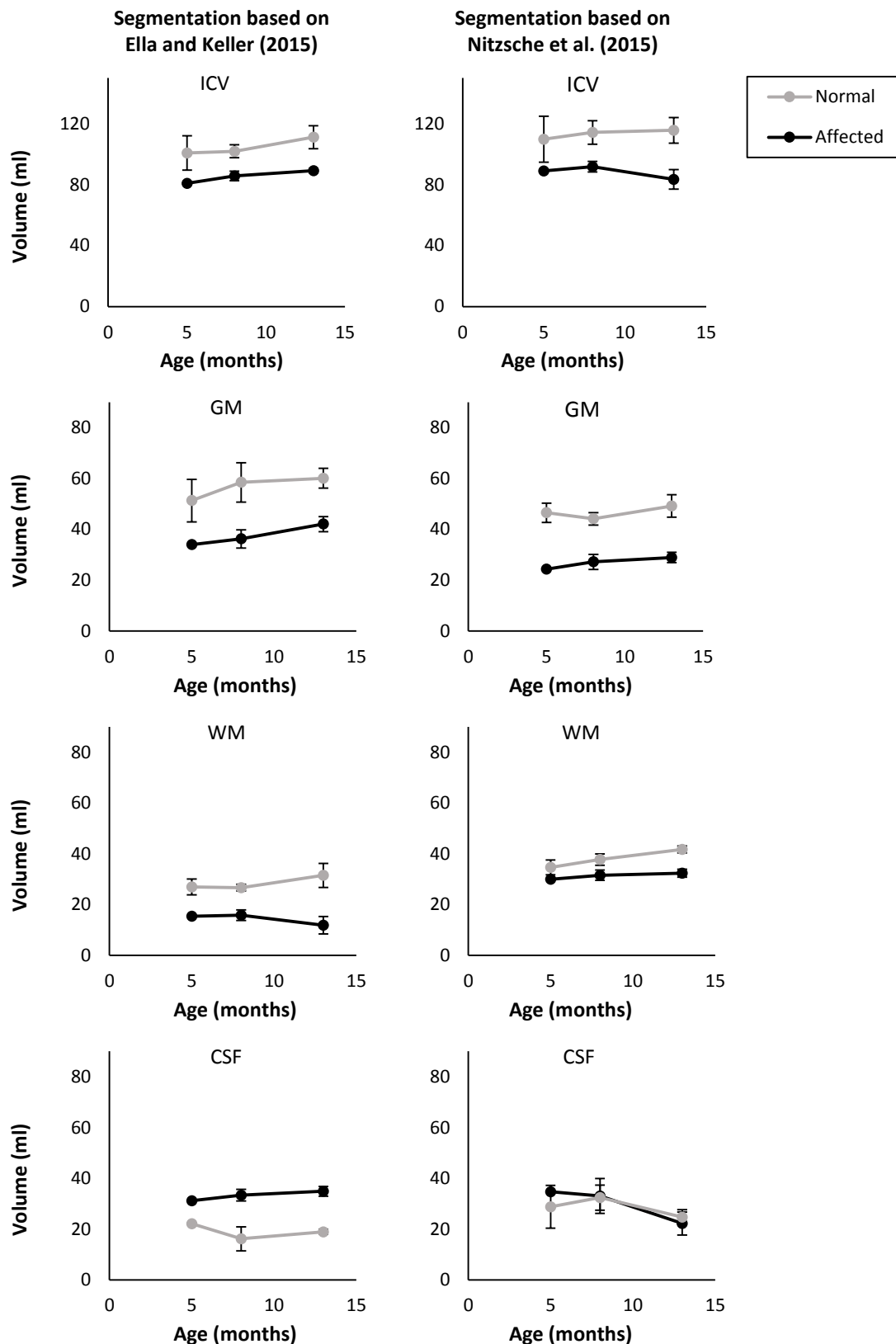

Figure 6.2 Volume changes of segmented brain tissues in CLN6 Merino sheep

Mean (\pm SEM) tissue volumes of grey matter (GM), white matter (WM) and cerebrospinal fluid (CSF) at different ages. Intracranial volumes (ICV) were calculated as sum of all three tissues. MR images were segmented twice, once using a template from Ella and Keller (2015) and once using a template from Nitzsche et al. (2015). See **Figure 6.1** for *n*.

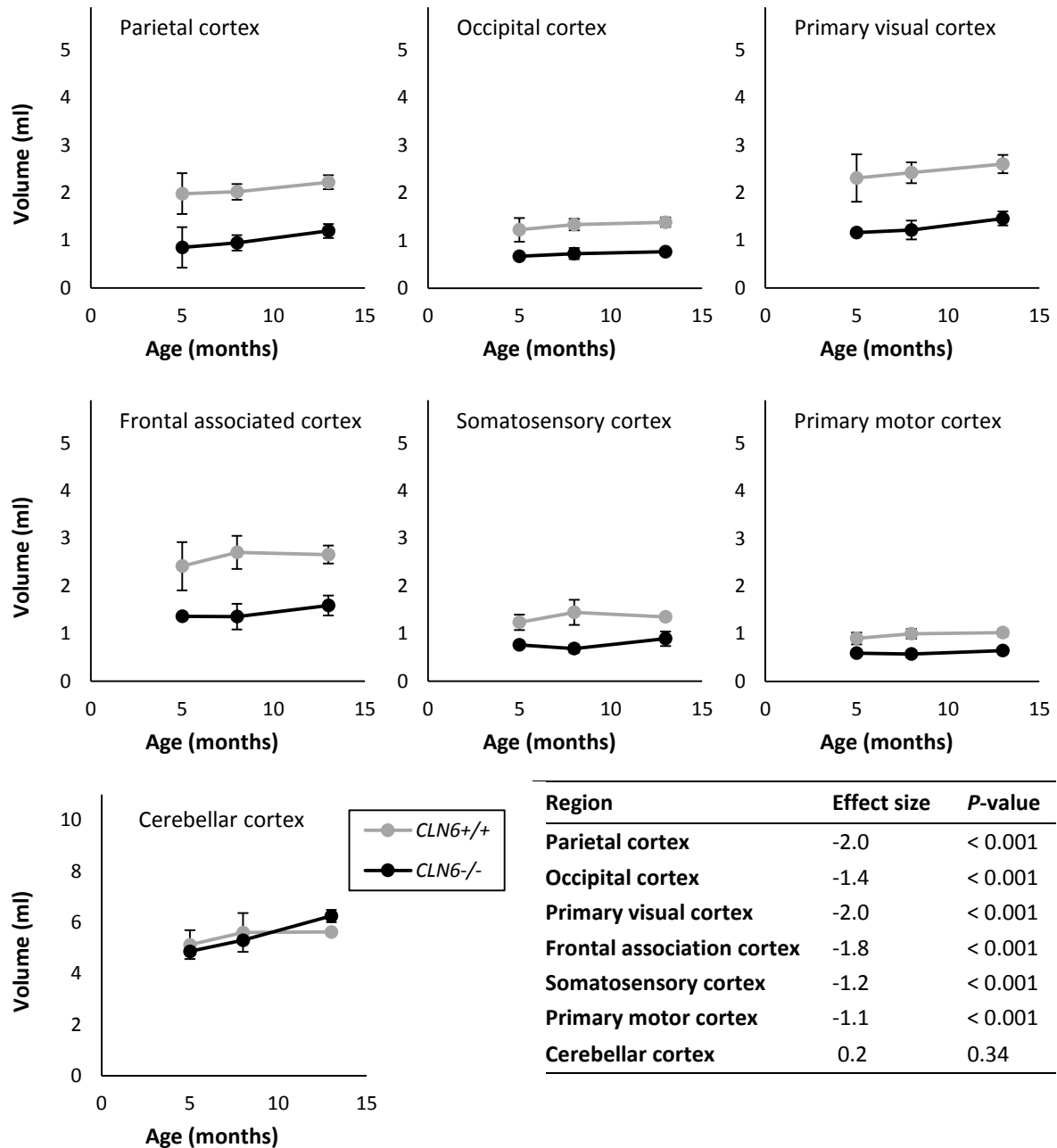

Figure 6.3 Regional volume changes in CLN6 Merino sheep

Grey matter volumes from the parietal, occipital, primary visual, frontal association, somatosensory, primary motor and cerebellar cortices were measured on MRI scans from different ages based on the ovine brain template (Ella et al., 2017). CLN6 affected Merino sheep (**CLN6^{-/-}**) and healthy controls (**CLN6^{+/+}**) were included. See **Figure 6.1** for *n*. Values are presented as means \pm SEM at each age. Significance was investigated using Student's *t*-test. Effect size of disease status was calculated for each region using Cohen's *d*. Effect sizes were regarded as follows: 0.2 = small; 0.5 = medium, 0.8 = large; 1.3 = very large.

6.4.2 NZBRI study

Results from two sheep, one CLN5 affected and a control, that each received a single MRI scan at the NZBRI are presented. Volumetric measures from the segmentation of GM, WM and CSF and regional cortical GM measures are summarized in **Figure 6.4** and example images from the segmentation are shown in **Figure 6.5**. The images in **Figure 6.5** show that the segmentation fitted well for the control sheep, however some incorrect registration occurred in the images from the NCL affected sheep. It appears that some of the grey matter in the cortical segmentation was registered as CSF instead. This became obvious when comparing the volumetric measures from the segmentation of affected and normal (**Figure 6.4**). In the normal sheep the GM segment was measured as 48.3 ml and the CSF was 21 ml. In the affected sheep the CSF segment only measured 8.2 ml and the GM segment measured 43 ml. The regional cortical measurements reflected the global results from the segmentation. All regional measures were reduced in the affected animal compared with the control.

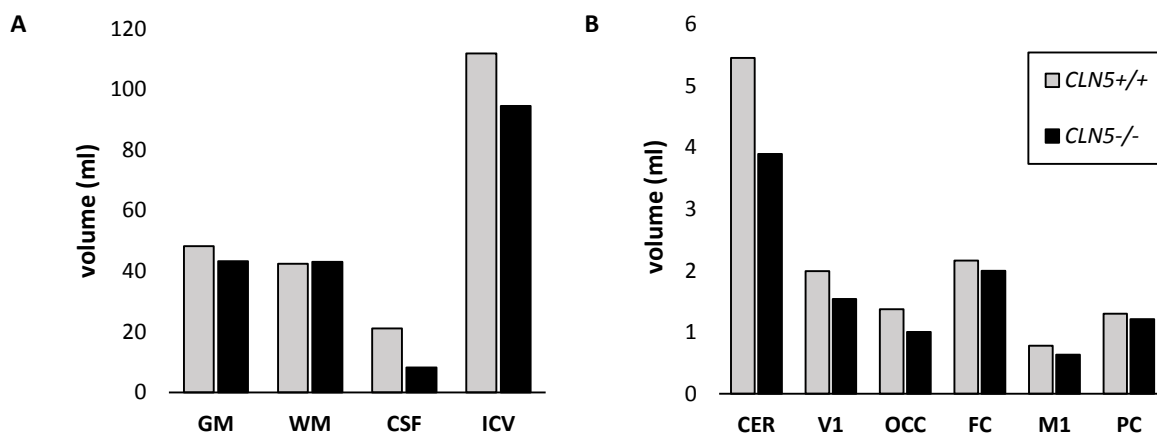

Figure 6.4 Example of segmentation and regional volume measures

Examples of volumetric measurements based on MRI scans of one CLN5 affect (**CLN5-/-**) and one unrelated control (**CLN5+/+**) sheep, both aged 15 months based on ovine specific TPMs and stereotaxic atlas (Ella & Keller, 2015; Ella et al., 2017). **A**) Measures from segmentations of grey matter (**GM**), white matter (**WM**) and cerebrospinal fluid (**CSF**). Intracranial (**ICV**) was calculated as the sum of GM, WM and CSF. **B**) Measures from regional cortical measurements from the cerebellar cortex (**CER**), primary visual cortex (**V1**), occipital cortex (**OCC**), frontal association cortex (**FC**), primary motor cortex (**M1**) and parietal cortex (**PC**).

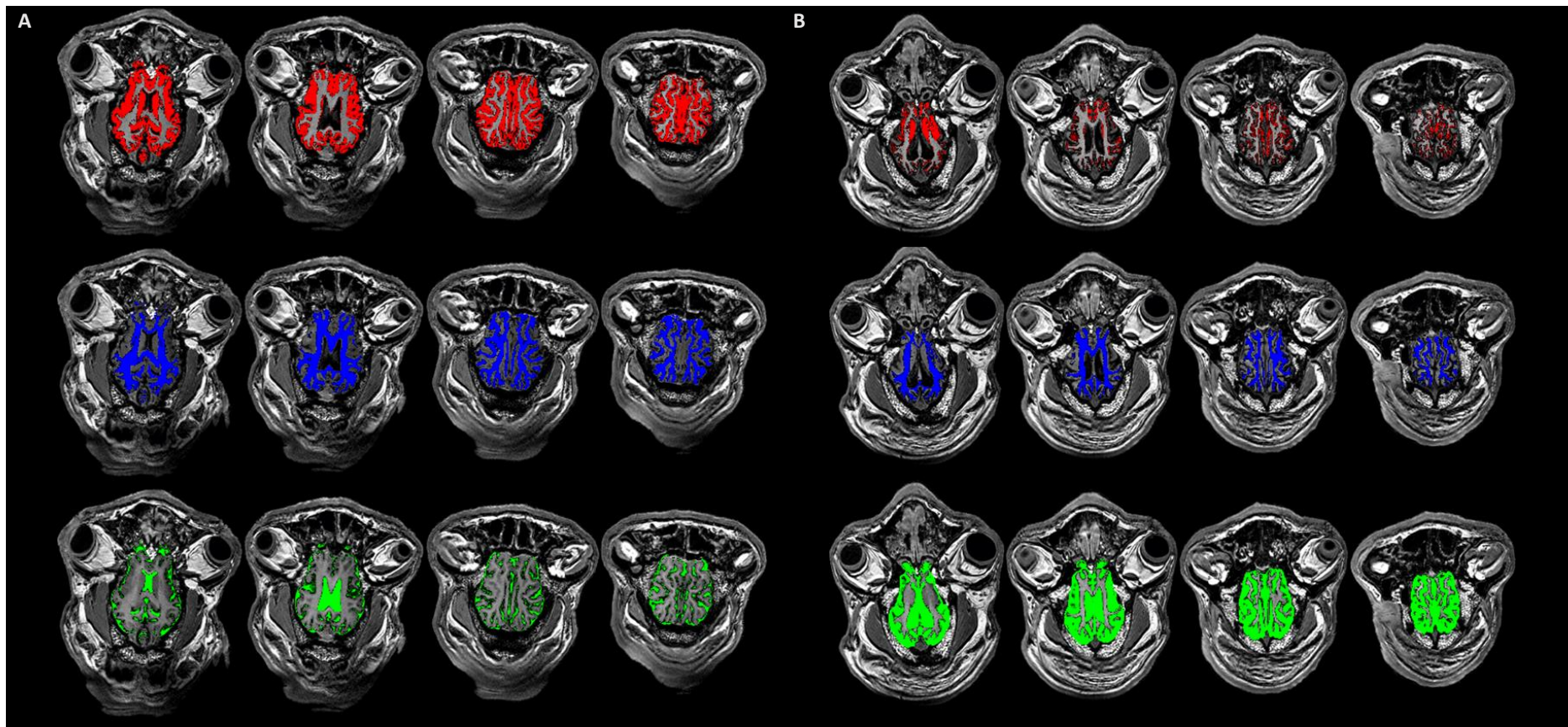

Figure 6.5 Examples of MRI segmentation from CLN5 affected and control sheep

Examples of axial images from MRI scans of **A)** one 15 months old healthy control and **B)** a 15 months old CLN5 affected Borderdale sheep.

Segmentations are based on ovine specific TPMs (Ella & Keller, 2015). **Red** = grey matter, **blue** = white matter, **green** = cerebrospinal fluid (CSF). Note the underrepresentation of GM and overrepresentation of CSF in the affected sheep.

6.5 DISCUSSION

The present study has shown that MRI can be useful to monitor the neuropathological changes in ovine NCL. The results showed that the intracranial volume of CLN6 affected Merino sheep was reduced compared with unaffected controls and that most of the volume loss occurred in the grey matter, with less loss of volume from the white matter. The segmentation based on the template by Ella and Keller (2015) showed an increase of CSF volume in CLN6 affected Merino sheep. Overall, these results mirror what has been described at *post mortem* examination and through CT imaging in *CLN6*^{-/-} Merino sheep and the two other ovine NCL models (Oswald et al., 2008; Mitchell, 2016; Chapters 3 and 4). However, the observed differences were already evident in base-line scanning at approximately 4 to 5 months of age (**Figure 6.2**) and just slight increases of mean ICV and grey matter volumes were seen over time in both affected animals and controls when the images were analysed using the template provided by Ella and Keller (2015). Based on the same template, white matter volumes of affected Merino sheep decreased slightly over time and the CSF volume was increased at all ages. The measures based on the template by Nitzsche et al. (2015) showed a slight decrease of ICV in affected Merino sheep over time. However, both grey and white matter measures from affected Merino sheep increased over time, and only the CSF measures decreased from the first to the last scan. The same was true for control animals, which also had lower CSF volumes on the last scanning date compared with the previous scans (**Figure 6.2**). It is also noteworthy, that measurements based on Nitzsche et al. (2015) indicated that disease status had near to no effect on CSF volume, although the measures based on Ella and Keller (2015) indicated a very high effect size (**Table 6.1**). Possible explanations for this could be the lack of cerebellum in the template by Nitzsche et al. (2015), as through this some amount of CSF is also disregarded, or an error in the segmentation, where most voxels are regarded as either GM or WM and not as CSF. In summary, the current global measures of GM, WM and CSF volumes have failed to display the progressive nature of the brain atrophy that is characteristic in ovine NCL, but were sensitive enough to show that affected animals have reduced overall brain volumes compared with controls.

The present study is the first to apply an ovine specific regional brain atlas to MRI scans from NCL affected sheep. Similar to the global measures, the results failed to portray the progressive development of the cortical thinning that has been described at *post mortem* examination (Oswald et al., 2008; Mitchell, 2016; Chapters 3 and 4). Nevertheless, general trends from the present results follow what was observed at *post mortem* examination, showing that disease status had the largest effect on the parietal and visual cortices, the smallest effect on the motor cortex and that the cerebellum was largely spared from atrophy (**Figure 6.3**). Overall, the templates provided by Ella and

Keller (2015) and Ella et al. (2017) appeared to be more applicable to the data in this study. The cerebellum is largely unaffected in ovine NCL (Oswald et al., 2008; Mitchell, 2016; Chapter 4) and can therefore be regarded as an internal control for volumetric changes of the brain. The lack of the cerebellum in the template by Nitzsche et al. (2015) reduces the usefulness of this template, especially with regard to NCL. Furthermore, the regional atlas from Ella et al. (2017) enabled detailed measurements *in vivo* that can be compared to histology measures performed at *post mortem* examination. Similar measurements have been performed recently on children with CLN2 disease (Dyke et al., 2016). Cortical thickness difference between patients and healthy controls were compared by using the surface based MR image analysis tool FreeSurfer (<http://surfer.nmr.mgh.harvard.edu>). While debate exists on the optimum method to quantify brain degeneration (Clarkson et al., 2011), both surface-based cortical thickness and voxel-based tissue volume estimation methods converge on similar trends observed between findings of the human trial and from the present study. In both cases, the occipital, visual and parietal cortices showed more atrophy than the frontal and or motor cortices (Dyke et al., 2016).

The present study has demonstrated the potential of MRI in ovine NCL research for the longitudinal *in vivo* collection of detailed translational data. However, the results have indicated a range of issues that need to be addressed to reach this goal. Several factors could have contributed to the discrepancy between MRI measures from the Sydney study and *post mortem* observations. Only one of the affected animals underwent MRI scanning three times, one received two scans and the remaining two only underwent one MRI scan (**Figure 6.1**), leading to difficulties describing the pattern of change longitudinally. Future trials should emphasize experimental design to improve statistical power. Furthermore, the image quality of the Sydney study was limited, which was to be expected from a 0.25 T MRI scanner (**Figure 6.6**). Images exhibited low contrast (low definition between GM, WM, and CSF) as well as coarse spatial resolution, making it difficult to detect tissue boundaries and register tissues correctly. The findings from the NZBRI study, which were obtained on a 3 T scanner, showed that improved image quality enables better segmentation (**Figure 6.4**). However, the same figure also shows that a better segmentation was achieved on images from the healthy animal than those from the CLN5 affected sheep. This is to be expected as the brains from NCL affected animals not only shrink in size but also are altered in composition. Neuropathology and CT imaging in ovine NCL have shown regional patterns of grey matter loss and increases in CSF volume (Oswald et al., 2005, 2008; Mitchell, 2016; Chapter 4) and MR imaging studies in human NCL have described signal changes of brain tissue (Autti et al., 1992). The TPMs used here are based on healthy animals; which is an important issue to consider when analysing brain scans from animals with gross neuropathological changes. In this case, segmentation and normalization may be

systematically worse in sheep with gross atrophy or neuropathology. When comparing other aspects of the present studies with those that produced the TPMs, other areas for improvement appear (Ella & Keller, 2015; Ella et al., 2017). Largely improved image quality is achieved by longer acquisition times, and while the present studies both had acquisition times under 15 minutes, the TPMs and the stereotaxic atlas were constructed from scans with total acquisition times of over 3 h per animal (Ella & Keller, 2015; Ella et al., 2017). To achieve this, the sheep were maintained anaesthetised through inhalation of isoflurane in oxygen, for which special MR-comparable anaesthesia equipment is needed (Ella & Keller, 2015; Ella et al., 2017).

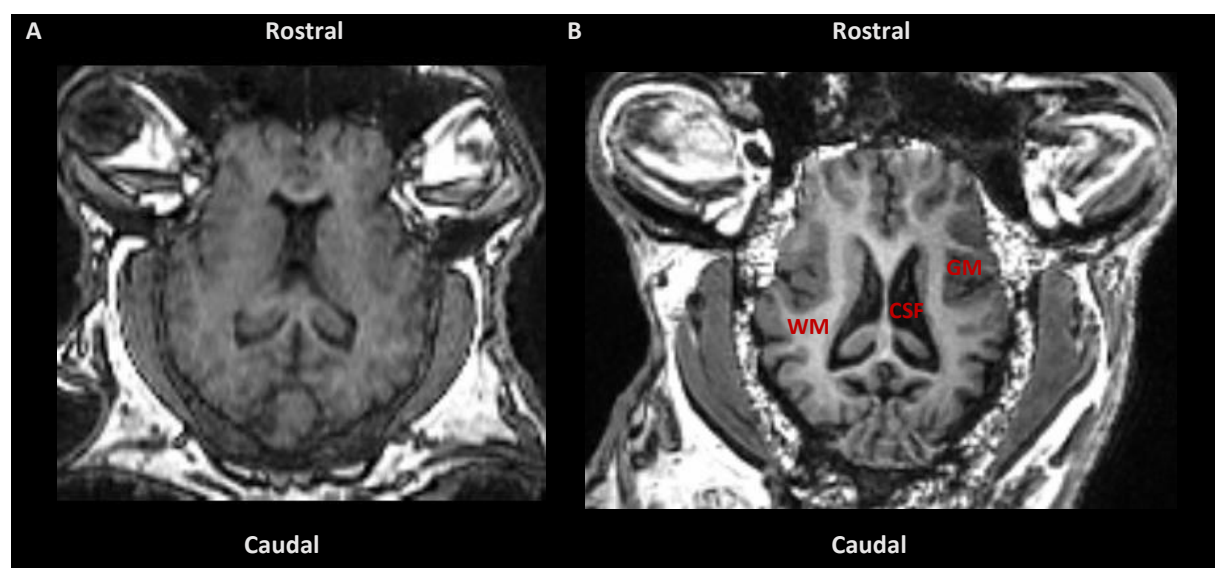

Figure 6.6 Comparison of images acquired on different MRI scanners

Representative axial ovine brain MR images. Image **A**) was acquired on a 0.25 T MRI scanner whereas **B**) was acquired on a 3 T MRI scanner. Note the difference in contrast and spatial resolution between the images. Grey matter (**GM**), (**WM**) and cerebrospinal fluid (**CSF**) are easily distinguishable on image **B**. This is not the case on image **A**.

6.6 CONCLUSION

- MRI is promising to be useful technology for longitudinal *in vivo* monitoring of neuropathology in ovine NCL.
- CLN6 affected Merino sheep have reduced ICVs compared with healthy controls.
- The use of TPMs and stereotaxic atlases derived from healthy cohorts for measurements in affected animals needs to be treated with caution, but provide an opportunity for further study.
- Longer acquisition times should be applied for future MRI studies in ovine NCL research.

7 APPLIED METHODS FOR LONGITUDINAL *IN VIVO* MONITORING OF GENE THERAPY TRIALS

7.1 INTRODUCTION

Over the last few decades ovine NCL research has contributed greatly to the understanding of the NCLs in general, including human forms. Translational knowledge has been accumulated from investigations into the natural history of the disease, such as the identification of the storage material subunit c of the mitochondrial ATP synthase (Palmer et al., 1989, 1992; Fearnley et al., 1990; Palmer, 2015) and description of the neuroinflammatory changes (Oswald et al., 2005, 2008; Mitchell, 2016), leading to a different understanding of the pathological cascade (Palmer et al., 2013; Palmer, 2015). The natural progression of this work is the establishment of therapy trials (Palmer et al., 2015). Functions of the proteins that are coded for by the *CLN5* and *CLN6* genes are still unknown and gene therapy is the most promising treatment option. A significant reduction of storage body accumulation in *in vitro* *CLN5*^{-/-} neuronal cell cultures after gene therapy using a lentiviral vector has been reported (Hughes et al., 2014). Transduction of neurons and neuroblasts could be seen *in vivo* after intra-cortical injection with a vector expressing green fluorescent protein (Linterman et al., 2011). These studies have led to the current programme of gene therapy trials (Mitchell, 2016).

Sheep with naturally-occurring disease have many advantages over other models for these investigations. Their body size is similar to that of humans, lambs weighing 3.5 – 4.5 kg at birth and adult sheep weighing 70 – 110 kg. The gyrencephalic structure of the sheep brain and its spatial organisation is similar to that of humans (Palmer et al., 2011, 2015) and, with an adult sheep brain weight of 100 – 140 g, realistic approximations of dosage and routes of drug delivery can be made. The longer lifespan of sheep compared with small research animals and the similarity of their disease course to that of humans allows investigations of long-term effects and possible downstream consequences (Palmer et al., 2015). These include effects on the CNS and also possible systemic effects of disease that are usually not seen because the CNS symptoms overshadow these or because subjects do not live long enough to develop them. Also, possibilities of repeated treatment or combinations of treatments can be investigated in the large animal models. Having a relatively slow disease progression and long generation intervals (the current breeding programme produces one set of offspring each year), leads to the importance of longitudinal *in vivo* monitoring

of disease parameters that allow assessment without the need to sacrifice animals for *post mortem* investigations.

7.2 AIM AND OBJECTIVES

The data presented in this section are part of the ongoing gene therapy programme at Lincoln University led by Dr Nadia Mitchell and have in parts been presented elsewhere (Mitchell et al., 2017). Here, the emphasis is to demonstrate the development and use of the techniques for longitudinal *in vivo* monitoring and for improved surgical planning and their importance for therapy trials.

7.3 MATERIALS AND METHODS

7.3.1 Animals and viral vectors

All procedures were conducted under the NZ Animal Welfare Act (1999) and approved by the Lincoln University Animal Ethics Committee. Where appropriate, the procedures were also approved by the Lincoln University Biosafety Committee and in compliance with NZ Environmental Protection Authority requirements. The gene therapy trial included four female *CLN5*^{-/-} sheep that received post-symptomatic treatment at approximately seven months of age. The sheep were kept under outdoor pastoral conditions together with age- and breed-matched controls. The vector used for the gene therapy treatment was a self-complementary (sc) AAV9 expressing the ovine *CLN5* (scAAV9-*CLN5*), produced by the University of North Carolina Gene Therapy Centre (Mitchell et al., 2017).

7.3.2 Surgical procedures and CT guided trajectory planning

Vector delivery was performed through stereotaxic injection surgery based on methods described by Linterman et al. (2011) using a Kopf stereotaxic frame (Kopf, model 1630; David Kopf Instruments, Tujunga, CA, USA) to target the lateral cerebral ventricles. A total volume of 400 µl containing 4.0×10^{12} viral genomes in sterile physiological saline solution was injected into each ventricle (Mitchell et al., 2017). To improve the accuracy of injection planning and to be able to adjust this for the different ages of animals, individual CT-based planning was conducted for each animal. Sheep were CT scanned as described earlier (Chapter 4) and the images were realigned in the same way as described for the skull thickness measurements (section 4.3.2.3). After identifying the injection targets within the lateral ventricles and using bregma as a reference point, the rostro-caudal and medio-lateral coordinates for the burr holes in the skull were identified and the depths for the injections established (**Figure 7.1**). This procedure was repeated for animals included in other gene therapy experiments not presented here.

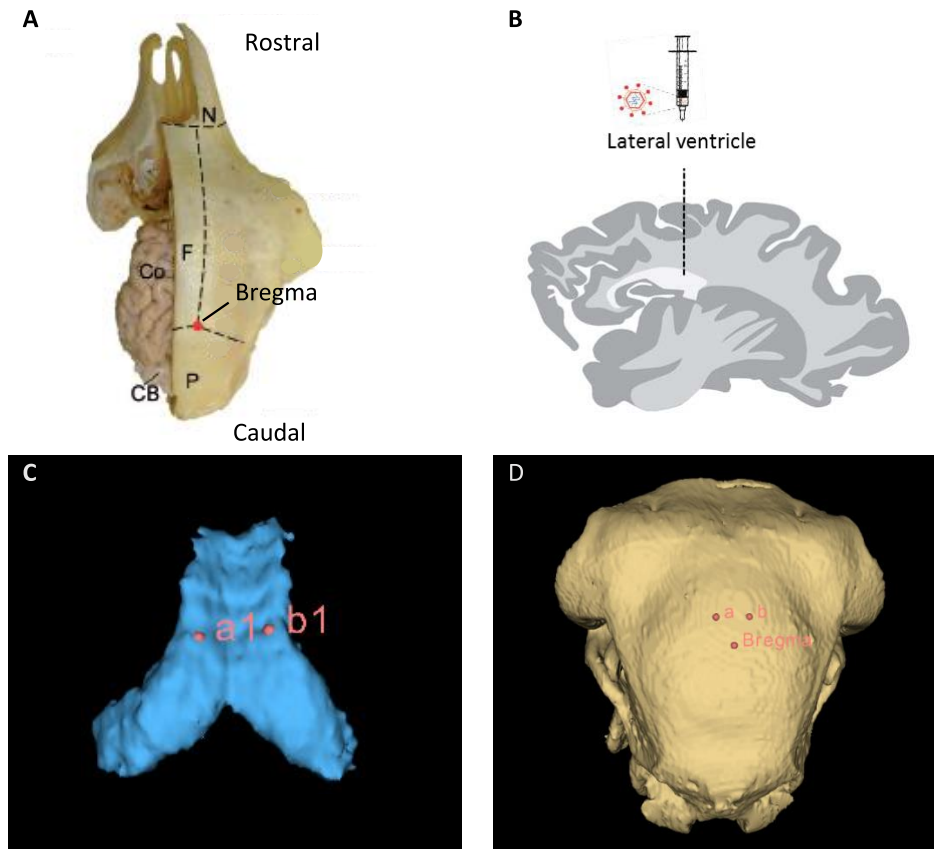

Figure 7.1 CT guided planning of injection sites for gene therapy in the ovine brain
(Adapted from Mitchell 2016)

A) Dorsal view of the ovine skull. Nasal bone (**N**); frontal bone (**F**) and parietal bone (**P**), cerebral cortex (**Co**) and cerebellum (**CB**) are partially visible. Bregma (**red dot**) can be identified at the fusion of the parietal and frontal bones and is used as reference point for stereotaxic injection surgery. **B)** Schematic view of a sagittal section of a sheep brain and the injection target within the ventricle. **C)** A representative 3-dimensional (3-D) model of the lateral cerebral ventricles of a sheep based on computed tomography (CT) scan, **a1** and **b1** representing injection targets within the ventricles for gene therapy surgery. **D)** A representative CT based 3-D model of the skull of a sheep. **Bregma** and projections from the injection-target within the ventricles can be identified on the scan (**a** and **b**) and coordinates for burr hole placements can be determined relative to bregma.

Surgery times for CT guided ($n = 16$) and previous, non-CT guided ($n = 6$) gene therapy surgeries were compared. Beside determination of the complete surgery time, the duration of the period from when the head had been positioned in the stereotaxic frame until the injections were completed was also recorded.

To visualise the effectiveness of the measurements, the same procedure was conducted on the severed head of a sheep that had been sacrificed for other reasons. After identifying the position of the burr holes and the depth to the ventricles, the head was placed in the stereotaxic frame and 1 ml of radio-contrast fluid (Inohexol, Omnipaque 300, GE Healthcare Ltd, Auckland, NZ) was injected into

each ventricle using the same procedure as for the gene therapy surgeries. Then the head was CT scanned again to identify the localisation of the contrast fluid.

7.3.3 Longitudinal monitoring of intracranial volume

As described in Chapter 4, ICV is a valid surrogate measure of brain size in sheep. The sheep included in the gene therapy trial described here received brain CT scans bimonthly and the ICVs were measured following the procedures described earlier (Chapter 4). Additionally, 3-D models of the ICVs were produced to visualise the volumetric changes and to identify possible regional differences within these. In brief, the sheep were starved for 12 h beforehand and anaesthesia was induced by intravenous injection of a mixture of ketamine hydrochloride (17 mg/kg LW; Phoenix Ketamine injection, Phoenix Pharm Distributors Ltd, Auckland, NZ) and diazepam (0.8 mg/kg LW; Pamlin injection, Troy Laboratories NZ Pty Ltd, Auckland, NZ). The sheep were intubated endotracheally and placed in the CT scanner in dorsal recumbency. A series of helical scans was performed with a slice interval and thickness of 1 mm. Scan times were approximately 10 min. Image analysis was performed in 3-D Slicer 4.3.1 (<http://www.slicer.org>) (Fedorov et al., 2012). Threshold-based manual selection of brain tissue and cerebral ventricles was performed, and the volumes were recorded after generating 3-D models from the selected areas.

7.3.4 Electroretinography

Treated sheep underwent ERG bimonthly as described in Chapter 5 to monitor the development of blindness. In brief, following on from the CT procedure, the sheep were placed in sternal recumbency and anaesthesia was maintained by inhalation of isoflurane in oxygen (1.5% - 3% v/v to effect). Each eye was assessed separately, starting with the left eye. A light adaptation, zero minutes dark adaptation and a five minutes dark adaptation recording were performed for each eye. Each recording comprised the average of four consecutive readings obtained with a flash-interval of 0.8 seconds, using a white flash with an intensity approximately 2-3 cd/m². Following ERG, the sheep were extubated and brought to a padded wake-up area where they remained under surveillance until they had recovered full consciousness.

It was established previously (section 5.5) that of the three recordings (light adapted, zero minutes dark adapted, and five minutes dark adapted), the five minutes dark adaptation recordings, which are mixed-receptor responses, give the best differentiation between affected and normal sheep. Therefore, the other two measures were disregarded in this study. Based on the results of Chapter 5, only the amplitudes of the recordings were measured.

7.3.5 Statistical analysis

Repeated measure ANOVA or Student's *t*-test was performed where appropriate and Cohen's *d* was calculated to evaluate effect size (section 2.2). A *P*-value of 0.05 was regarded as significant and effect sizes were regarded as follows: 0.2 = small; 0.5 = medium, 0.8 = large; 1.3 = very large.

7.4 RESULTS

7.4.1 Extension of lifespan

The majority of the untreated affected animals reached their humane endpoint for continued survival between 18 and 20 months of age. At the time of writing, two of the treated sheep are still alive in the field at an age of over 25 months. The other two treated sheep were sacrificed at approximately 22.5 months of age for neuropathological examination to be performed by Dr Nadia Mitchell. The latest data included in this thesis is from measures at 22 months, but monitoring of the animals is continuing.

7.4.2 CT guided trajectory planning

The total surgery time and the time from the correct positioning of the head to completion of the first and the second intra-cerebroventricular injections were compared between gene therapy surgeries where individual CT based surgery planning had been performed and those where it had not. There was a reduction of approximately 20% in the average total surgery time when individual CT based planning was employed ($P < 0.001$, **Figure 7.2**). The injection of radio-contrast fluid after individual CT based injection confirmed that this technique correctly located the lateral ventricles (**Figure 7.2**). The average injection coordinates in the present trial were: 8 mm (± 0.0 mm) rostral of bregma; 8 mm (± 1.6 mm) lateral either side from the midline and 16 mm (± 0.7 mm) depth from the top of the skull.

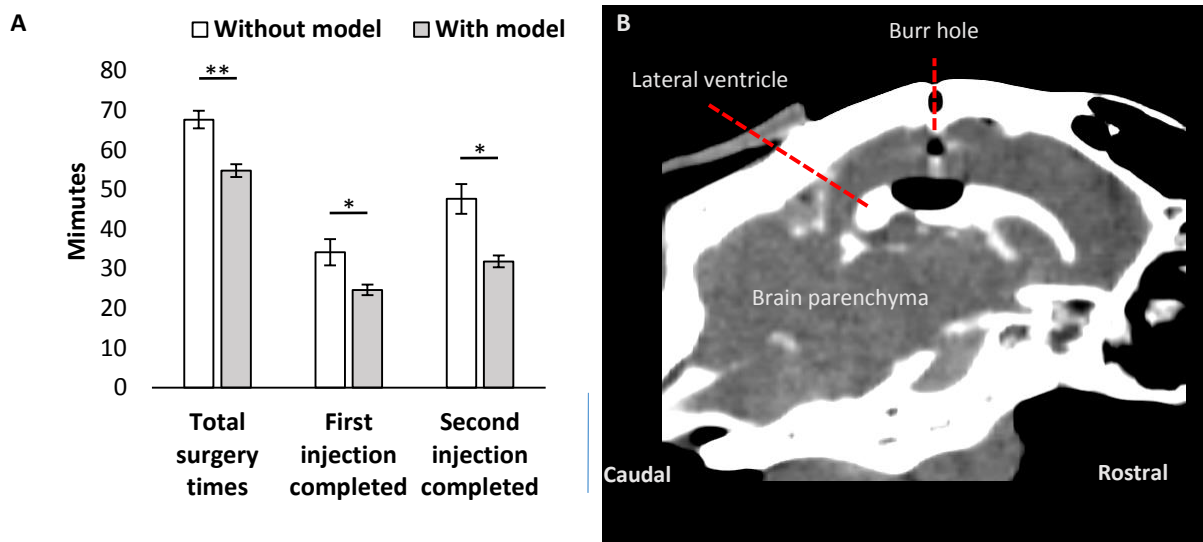

Figure 7.2 CT guided planning of intra-cerebroventricular gene therapy injections

A) Surgery times were measured for gene therapy surgery with individual CT based modelling (**with model**; $n = 16$) and without individual modelling (**without model**; $n = 6$). Times were measured from induction of anaesthesia until the anaesthesia was turned off (**Complete surgery times**), and the time from the positioning of the head in the stereotaxic frame to (**First injection completed**) and (**Second injection completed**). All three times were significantly shorter when individual CT modelling was used ($*P < 0.05$, $**P < 0.001$). Data are mean values and vertical lines represent \pm SEM. **B)** To visualise the accuracy of the CT based modelling used for the gene therapy injections, the same procedure was conducted on a severed head of a sheep. Instead of injecting a viral vector, a radio-contrast fluid was injected and then visualised through a post-injection CT scan. A representative sagittal image is shown. Both the lateral cerebral ventricle and the burr hole contain the radio-contrast fluid (white medium). Air-filled spaces have arisen within the cranial cavity (black areas) where CSF has flowed out after the head was severed.

7.4.3 Intracranial volume in treated animals compared with untreated controls

The mean ICVs of the treated animals were the same as those of untreated affected sheep at 7 months of age (affected: 88.3 ± 4.2 ml; treated: 89.5 ± 1.2 ml; $P = 0.6$). The severe and almost linear volume loss that untreated animals experience after 11 months of age did not occur in treated sheep (**Figure 7.3**). The ICV loss in the treated sheep from 7 months to 22 months was less than a quarter (mean loss: 1.4 ± 1.1 ml) of that in untreated animals between 7 and 17 months (mean loss: 5.8 ± 1.7 ml), showing a large effect of treatment on ICV changes (**Figure 7.3**). The bulk of the volume loss in treated sheep occurred between 16 and 18 months of age, as the ICVs of treated sheep were unchanged until approximately 16 months, thereafter the volumes declined noticeably until approximately 18 months of age, then plateaued (**Figure 7.3**).

The loss of volume was obvious when the 3-D models of the ICVs of treated, affected and normal sheep were compared (**Figure 7.4**). The appearance of the ICVs of the treated animals was similar to those of other affected animals at 7 months, but the noticeable progressive shrinkage of the hemispheres evident in untreated affected animals at end-stage disease was not seen in the treated sheep, as the shape of the ICVs of these animals largely stayed the same after the therapy was

delivered. In affected animals the pronounced cortical atrophy and the sparing of the cerebellum makes the latter appear larger in comparison as the disease progresses (**Figure 7.4**). In the treated animals, as in other affected sheep, this was already partly evident at 7 months of age. In the later 3-D models (18 months and 22 months), the cerebellum appears to be slightly more pronounced compared with the same sheep at 7 months and some degree of volume loss can be seen in the cortical areas of the cerebrum adjacent to the cerebellum, i.e. the occipital and visual cortices (**Figure 7.4**).

A



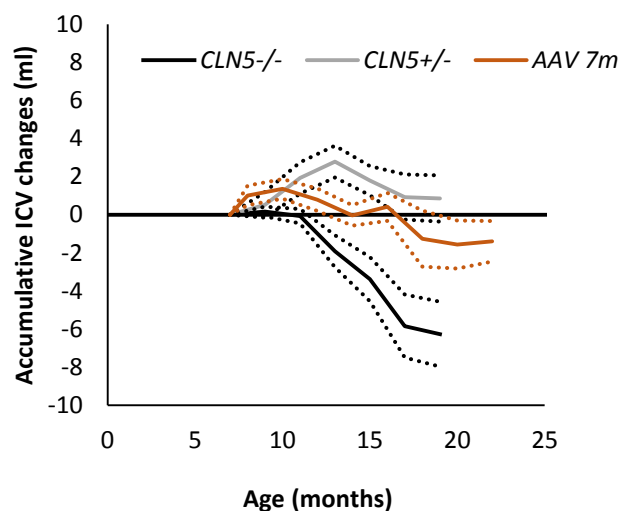

B

	ml change (mean ± SEM)	P-value	Effect size
Affected between 7 and 17 months	-5.8 ± 1.7 ml		
Treated between 7 and 18 months	-1.3 ± 1.5 ml	0.036	1.25
Treated between 7 and 22 months	-1.4 ± 1.1 ml	0.027	1.29

Figure 7.3 The effect of gene therapy on the mean accumulative ICV gain and loss

A) Data are expressed as means (solid lines) ± SEM (dotted lines). The intracranial volume (ICV) was measured in *CLN5*^{-/-} sheep that received scAAV9-*CLN5* (*n* = 4) at 7 months of age, untreated *CLN5*^{-/-} (*n* = 6) and healthy *CLN5*^{+/-} sheep (*n* = 6) and the mean accumulative ICV changes were calculated. **B)** The change of ICV was calculated for the period from 7 to 17 months for affected control animals and for the periods 7 to 18 months and 7 to 22 months for the treated sheep. One-sided Student's *t*-tests were performed to compare differences and effect size was calculated using Cohen's *d*. Effect sizes are regarded as: 0.2 = small, 0.5 = medium, 0.8 = large, 1.3 = very large.

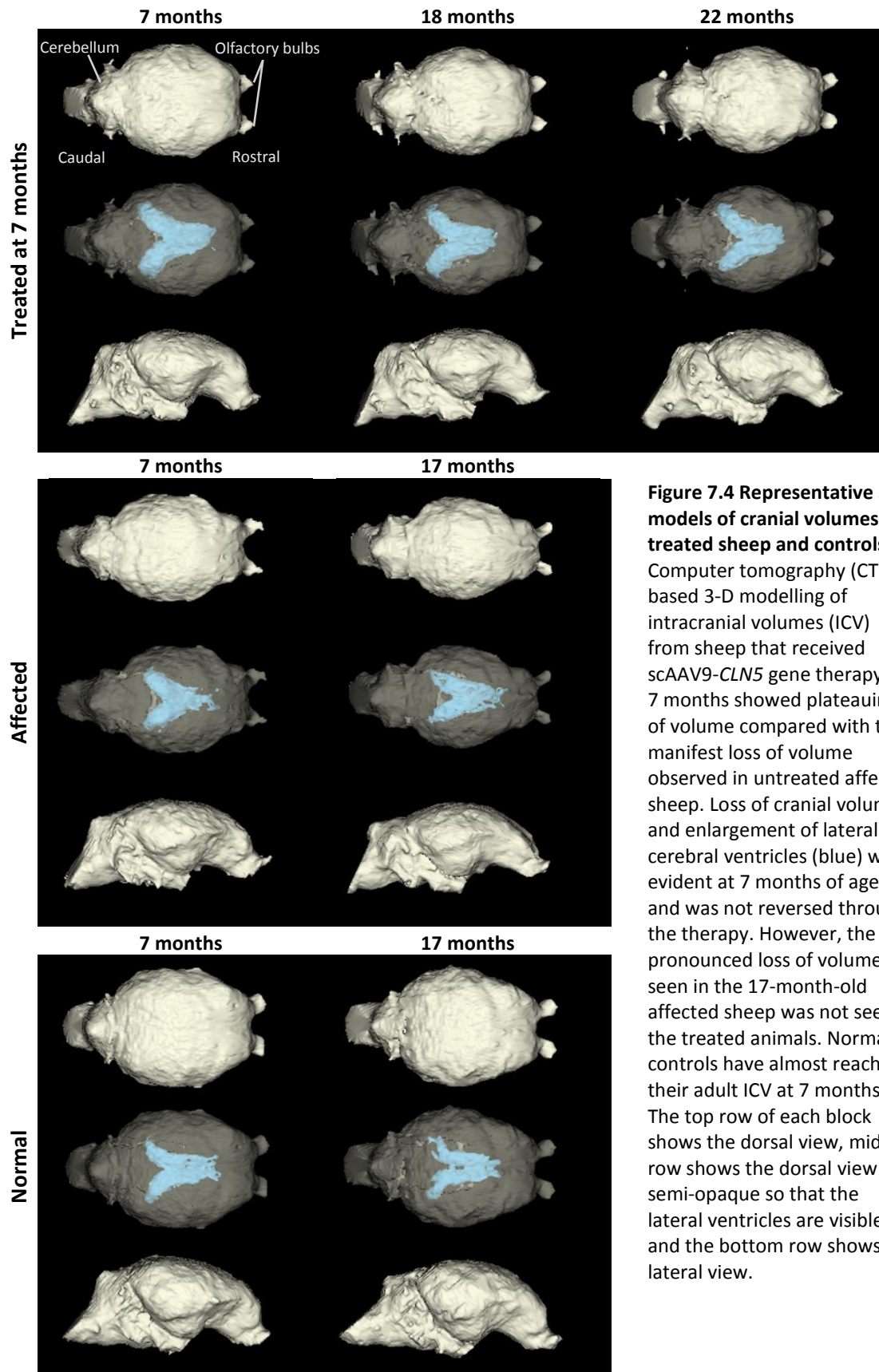

Figure 7.4 Representative 3-D models of cranial volumes of treated sheep and controls Computer tomography (CT) based 3-D modelling of intracranial volumes (ICV) from sheep that received scAAV9-*CLN5* gene therapy at 7 months showed plateauing of volume compared with the manifest loss of volume observed in untreated affected sheep. Loss of cranial volume and enlargement of lateral cerebral ventricles (blue) was evident at 7 months of age and was not reversed through the therapy. However, the pronounced loss of volume seen in the 17-month-old affected sheep was not seen in the treated animals. Normal controls have almost reached their adult ICV at 7 months. The top row of each block shows the dorsal view, middle row shows the dorsal view semi-opaque so that the lateral ventricles are visible, and the bottom row shows the lateral view.

7.4.4 Electroretinography

The assessment of mixed receptor responses after five minutes of dark adaption revealed no improvement of vision in the scAAV9-*CLN5* treated animals compared with untreated controls ($P > 0.05$) (Figure 7.5). The course of the development of blindness in the treated sheep was similar to that in the untreated sheep, with progressive reduction of ERG responses from the beginning of the trial. One sheep had extinguished ERG responses at 14.2 months, while the ERGs of the other three gradually became extinguished and all ERG amplitudes were abolished at 22 months.

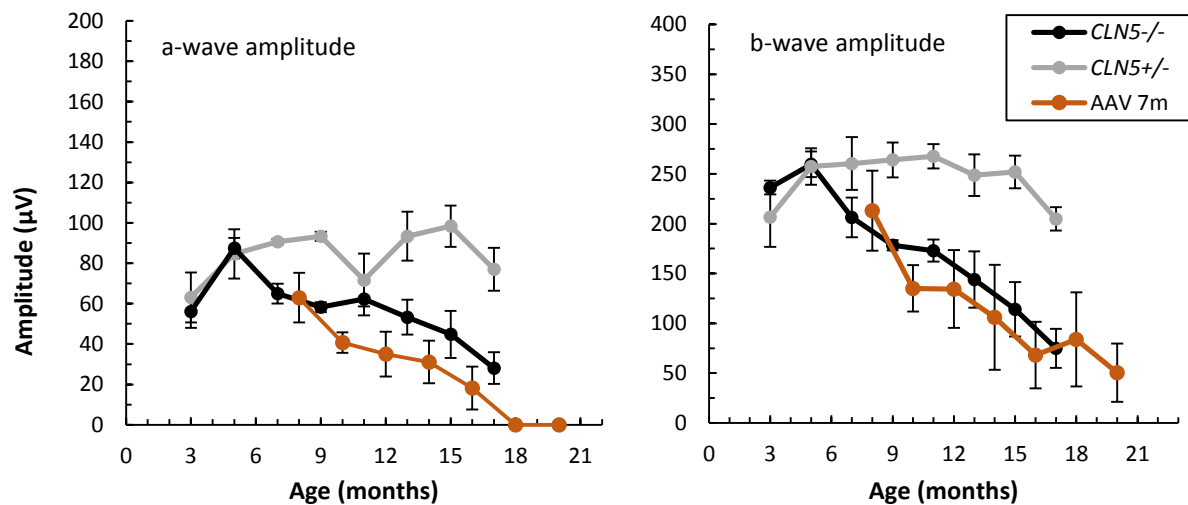

Figure 7.5 Mean amplitudes of a- and b-waves in treated sheep and controls

Mean amplitudes (\pm SEM) of a- and b-waves of mixed receptor responses from sheep that received self-complementary scAAV9-*CLN5* gene therapy at 7 months of age (AAV 7m, $n = 4$), untreated (*CLN5*^{-/-}) and healthy controls (*CLN5*^{+/-}) (for n see Table 5.1). The amplitudes from the treated sheep were not improved compared with controls ($P \geq 0.05$).

7.5 DISCUSSION

These results demonstrate the usefulness of *in vivo* longitudinal monitoring through CT scanning and ERG for the assessment of therapy trials as well as imaging for improved surgical planning and *in vivo* visualisation of anatomical changes. The overall results from the treatment trial indicate a positive result for the attempt at halting clinical disease in NCL affected sheep.

The individualised trajectory planning for intracerebroventricular delivery of gene therapy has shown to be beneficial, as surgery times were reduced by having more precise localisation of the injection targets, also indicated by contrast-agent injection into a severed head (**Figure 7.2**). A similar study of AAV2-mediated transfer of *TPP1* into the lateral cerebral ventricles of dogs with CLN2 NCL used the Brainsight neuronavigation system (Rogue Resolutions Ltd, Cardiff, UK) (Katz et al., 2015). This is an automated, MRI based neuronavigation system, where the head position of the animal is matched with a pre-surgical MRI scan which is then used for real time navigation of neurosurgical procedures. The present results show that intracerebroventricular therapy delivery is relatively uncomplicated and that a stereotaxic frame and generalised coordinates are sufficient for success of the procedures (**Figure 7.2**).

The longitudinal monitoring and 3-D modelling of intracranial volumes are valuable tools for assessing treatment efficacy and disease status of the scAAV9-*CLN5* treated sheep. It was shown that volume loss was largely halted when compared with untreated affected sheep (**Figure 7.3**). This correlates with observations of other clinical measures of disease progression such as maze traverse times and behavioural changes that were halted to a similar extent as the loss of ICV (Mitchell et al., 2017). The 3-D models showed that most of the volume loss concentrated around the occipital lobe of the cerebrum (**Figure 7.4**). This loss could also be seen at the initial neuropathological assessment of the brains of the two sheep that have already been sacrificed, where the visual cortex was obviously thinned, and the remaining cerebral regions less atrophied than those in untreated controls (Dr Nadia Mitchell, personal communication).

Longitudinal ERG measures showed that the intracerebroventricular treatment with scAAV9-*CLN5* did not affect the loss of vision seen in ovine NCL (**Figure 7.5**). All four treated sheep had developed abolished ERG amplitudes between 14 and 22 months of age. The present ERG techniques provide a simple and relatively timely measure of overall retinal function and the results are of a yes/no character which is of value for general assessment of treatment efficacy.

When correlating the time for loss of vision and the total amount of ICV loss, it becomes clear that the same animal that lost its vision early on is also the one that experienced the most pronounced

loss of ICV and the animal that was the last to lose its vision also had the largest ICV at 22 months. This suggests that the early loss of vision might be more related to atrophy of the visual cortex and the later manifestations of blindness might result more from loss of photoreceptor function. Similar findings were recorded in another study, where *CLN5*^{-/-} sheep were treated with scAAV9-*CLN5* at 3 months, before they exhibited clinical signs, and the complete loss of vision was delayed to an average age of approximately 25 months, which is later than in untreated affected sheep as well as in the sheep of the present study (Mitchell, 2016; Mitchell et al., 2017).

Looking ahead, the application of MRI technology would be beneficial for the longitudinal *in vivo* monitoring of trials like the present ones, given the increased tissue contrast that can be achieved from the use of MRI compared with CT. As described in Chapter 6 new methods have recently been developed for segmentation of white matter, grey matter and CSF within images as well as the ability to measure the size of specific brain regions based on these high quality MRI images (Ella & Keller, 2015; Ella et al., 2017). This would enable investigators to monitor regional changes and grey matter volume *in vivo* without having to sacrifice the animals. However, the accessibility and practicality of MRI in the present study was limited by the requirement to use human facilities where the number of animals and the frequency of scans was restricted by costs and logistics.

Nevertheless, there are some benefits of CT over MRI such as speed of image acquisition and robustness of the system (Kemmling et al., 2012). The use of tissue probability maps (TPMs) for segmentation of white matter, grey matter and CSF, that are based on MRI studies but transferred onto CT scan data, has been suggested for use in human brain imaging (Kemmling et al., 2012). Development of similar TPMs for sheep brain studies could enable an easier and faster method of longitudinal *in vivo* monitoring of neurodegeneration and its components in ovine NCL treatment trials. Possible restrictions of this would be the inferior soft tissue contrast that can be obtained from CT compared with MRI, diffuse tissue boundaries, image inhomogeneity and partial volume artifacts (Pham et al., 2000).

7.6 CONCLUSION

- Longitudinal CT based *in vivo* monitoring of intracranial volume is valuable for the assessment of treatment efficacy in gene therapy trials for NCLs and reliably reflects the progressive changes that are recorded in other clinical parameters.
- 3-D modelling of intracranial volumes provides insight into regional changes that are occurring *in vivo* in NCLs and the models reflect what is seen at *post mortem* examination, however in slightly less detail.
- CT based trajectory planning increases reliability and speeds up stereotaxic targeting of the lateral cerebral ventricles for intraventricular delivery of therapeutic agents.
- ERG is useful for assessment of treatment efficacy in the eye. It can help to decipher retinal blindness from cortical blindness.

8 GENERAL DISCUSSION

8.1 SUMMARY OF FINDINGS

The aim of this thesis was to establish techniques for longitudinal *in vivo* monitoring that can be correlated with the progression of neuropathological events in all three ovine NCL models, both in the natural progression of the diseases and in trials of potential therapeutic regimes.

The first objective was to describe the neuropathology of ovine CLN6 disease in Merino sheep to an extent that enabled the comparison of this form of ovine NCL to the two other known forms. In Chapter 3 the gross pathological changes, cortical thinning and changes of cellular architecture, white matter changes, neuroinflammation, neurogenesis, expression of endogenous CLN5 and CLN6 proteins and accumulation of fluorescent storage material were explored in brains from CLN6 affected Merino sheep of different ages. This is the first detailed description of progressive pathological changes in the CLN6 affected Merino sheep and has enabled comparison with the CLN5 Borderdale model and the CLN6 South Hampshire model.

Chapter 4 describes the establishment of CT protocols for the *in vivo* monitoring of atrophic changes in the ovine brain. These were then implemented in a longitudinal study following CLN5 and CLN6 affected animals and healthy controls from 3 months of age and until the animals reached humane endpoints between the ages of 17 and 21 months. An increased radiodensity of the brain tissue of affected animals compared with controls was found. Furthermore, the relationship between brain atrophy and ossification of the cranial vault was established, as it was shown that brain atrophy preceded the growth of the skull into the space the brain had atrophied from, thereby indicating that ossification of the cranial vault in ovine NCL is secondary to brain atrophy and not vice versa. Through this the use of ICV as a surrogate measure for brain volume was validated. The longitudinal measures of ICV and ventricular volume showed that the loss of ICV followed similar patterns in CLN5 and CLN6 sheep (**Figure 4.4**, **Figure 4.5** and **Figure 4.6**). Initially both breeds had slight increases in ICV, followed by a phase of relatively stable ICV, and finally lost volume rapidly after the age of approximately 12 months. The ventricular volumes of CLN5 sheep were increased compared with those of controls throughout the entire trial period and those of CLN6 sheep showed a similar trend. Finally, the usefulness of 3-D modelling was explored for surgical planning and for the visualisation of regional differences in the brain atrophy of ovine NCL.

Simultaneously with the longitudinal investigations of brain atrophy, longitudinal ERG and fundus photography were used to describe the development of retinal pathology in CLN5 Borderdale and

CLN6 South Hampshire sheep (Chapter 5). Funduscopy revealed attenuation of the retinal blood vessels in affected sheep of both breeds. For ERG, three different adaptations were tested and it was found that the b-wave of the longest dark adaptation (5 minutes) yielded the best discrimination between affected and normal animals (**Figure 5.3** and **Figure 5.4**). Affected animals of both breeds had initial ERGs similar to those of controls but started showing reduced b-wave amplitudes at 7 months of age. The recordings from CLN5 Borderdale sheep progressively worsened until b-wave amplitudes were largely extinct between 15 to 19 months of age. In CLN6 South Hampshire sheep, the recordings remained relatively stable between 7 and 11 months of age, when a sudden drop was observed in the b-wave amplitude from the 5 minutes dark adapted ERG. After this, the CLN6 animals also reached near extinct ERGs at an age of 15 to 19 months.

Chapter 6 describes two pilot studies investigating the usefulness of MRI for longitudinal *in vivo* monitoring of ovine NCL. The first was a longitudinal study of affected CLN6 Merino sheep and healthy controls at Sydney University. The second study consisted of the scan of one affected and one control CLN5 Borderdale sheep at the New Zealand Brain Research Institute. The studies were used to explore different image analysis tools and to investigate the longitudinal development of brain atrophy in CLN6 affected Merino sheep. The measurement showed reduced ICV, grey matter and white matter and increased CSF volume in CLN6 affected Merinos compared with controls. Some regional differences of the atrophy became visible, indicating a greater effect of disease status on the parietal, primary visual and frontal association cortices compared with the primary motor cortex. The cerebellar cortex was largely unaffected by the disease. These results showed the importance of scanner power and image quality, as the images from the Sydney University were obtained on a 0.25 tesla MRI and had low definition and spatial resolution, making it difficult to differentiate the tissue types, whereas the other study was conducted on a 3 tesla scanner, which resulted in better definition and spatial resolution.

In Chapter 7 the methods for longitudinal *in vivo* monitoring that were established throughout this thesis were applied on a therapy trial that was conducted by Dr Nadia Mitchell using *CLN5-scAAV9* gene therapy to treat symptomatic CLN5 affected Borderdale sheep. CT based trajectory planning for the stereotaxic intracerebroventricular delivery of gene therapy has proved to reduce surgery times. It could be shown that CT scanning and ERG were useful for the longitudinal *in vivo* monitoring of treatment trials. The CT measures from treated animals revealed that their ICVs were largely stabilised after the treatment was delivered and until they reached an age of approximately 17 months. Hereafter loss of ICV occurred, however the accumulated ICV loss of treated sheep was less than that of untreated affected animals (**Figure 7.3**). Regional differences of atrophy could be

seen on the 3-D reconstructions of ICV, indicating increased volume loss in the occipital and parietal regions of the cerebrum (**Figure 7.4**). ERG revealed no effect of intracerebroventricular gene therapy on retinal function.

8.1.1 Correlation of neuropathology, longitudinal observations and clinical signs in three forms of ovine NCL

The main findings of this thesis together with previous descriptions of the clinical development, *in vivo* monitoring and neuropathological cascades from the other two models are summarised in **Table 8.1**, **Table 8.2** and **Table 8.3**. Overall, the investigations revealed striking similarities between the three ovine models, which is surprising in the light of the differences in the genetic background of the disease. The *CLN5* gene is thought to code for a soluble lysosomal protein and the *CLN6* gene product is likely to be a transmembrane ER resident protein (Isosomppi et al., 2002; Heine et al., 2004, 2007; Mole et al., 2004; Sleat et al., 2007, 2009; Schmiedt et al., 2010). The Merino *CLN6* mutation is a missense mutation leading to a single amino acid change, whereas the South Hampshire *CLN6* mutation is a large deletion of 402 bp and 1 bp insertion (Tammen et al., 2006; Mohd Ismail, 2014). When comparing the three models only minor differences appear. Initial signs that are seen in all three models are low head carriage and baulking at gateways and shadows (Cook et al., 2002; Mitchell, 2016); Dr Nadia Mitchell, personal communication). This can be observed as early as 5 to 7 months of age in *CLN5* Borderdale and *CLN6* Merino sheep and at 7 to 9 months in *CLN6* South Hampshire sheep. From here on the progression of clinical signs follows a similar pattern in all three models, with the *CLN6* Merino sheep exhibiting signs first, followed by the *CLN5* Borderdale sheep and finally the *CLN6* South Hampshire sheep (**Table 8.1**, **Table 8.2** and **Table 8.3**). Nevertheless, sheep from all three models reach humane endpoints from approximately 17 to 22 months of age, only staying alive longer when intensively cared for. In all three models the clinical signs largely reflect the neuropathological changes. The visual cortex is the first brain region to show both neuroinflammation and neuronal loss and the initial clinical signs are behavioural changes that can be attributed to altered vision to some degree. The results from the ERG study presented here, combined with maze-testing and behavioural observations (Dr Nadia Mitchell and Martin Wellby, personal communication), draw a detailed picture of the pathological changes in the visual pathways (**Figure 5.7**). Motor dysfunction occurs later in the disease in all three models, and the primary motor cortex is affected by neuronal loss only at 15 to 16 months in *CLN5* Borderdale and *CLN6* Merino and at 17 to 18 months in *CLN6* South Hampshire sheep. These findings relate to the human *CLN5* disease, where one of the initial signs is visual failure and motor dysfunction is observed later (Santavuori et al., 1982, 1993; Savukoski et al., 1998). Human *CLN6* disease, on the other hand, presents with motor disabilities and seizures which are followed by loss of vision (Teixeira et al.,

2003; Mole et al., 2005). Another discrepancy between human and ovine NCL is the involvement of the cerebellum. Though the cerebellum is largely unaffected by neuronal loss and neuroinflammation in all three ovine NCL models, destruction of Purkinje cells is a defining feature of human CLN5 disease (Autti et al., 1992; Tyynelä et al., 1997). This is interesting in the light of reports of different mutations in the human *CLN5* gene leading to largely similar clinical signs and neuropathology (Holmberg et al., 2000), indicating that the differences in cerebellar involvement might be an inter-species phenomenon rather than resulting from the different mutations involved.

The results from the longitudinal CT and MR imaging largely parallel the neuropathological findings in all three ovine NCL models. The ICV loss commenced earlier and developed faster in the CLN5 Borderdale compared with CLN6 South Hampshire sheep, which reflects the difference in both the neuropathological and clinical development between the two models. The results from the MRI measures of CLN6 Merino sheep did not yield satisfying longitudinal data. Nevertheless, they reflected regional differences of neuropathology to some degree and the superior image quality of the study performed at the New Zealand Brain Research Institute led to better tissue discrimination (**Figure 6.5** and **Figure 6.6**). This is promising for the future use of MRI in longitudinal *in vivo* monitoring in ovine NCL research. Studies on the development of brain size in healthy humans have shown that after the maximum brain size is reached at approximately 15 years, brain size decreases steadily and a loss of approximately 25% of brain volume is to be expected in humans aged 71 to 80 years (Courchesne et al., 2000). Whether a similar age-related loss of brain volume occurs in healthy sheep has not been established. In the light of treatment trials that extend the NCL affected sheep's lives long enough, this is an important question to address as some amount of age-related loss of brain volume in healthy controls could occur and needs to be distinguished from disease related brain atrophy.

Figure legend for Table 8.1, Table 8.2 and Table 8.3:

Information compiled from this thesis and others (Cook et al., 2002; Oswald et al., 2005; Mitchell, 2016)

Abbreviations: **Cer** Cerebellum, **CSF** cerebrospinal fluid, **CT** computed tomography, **Ent** entorhinal cortex, **ERG** electroretinography, **FC** frontal association cortex, **GM** grey matter, **HP** hippocampus, **ICV** intracranial volume, **LGN** lateral geniculate nucleus, **M1** primary motor cortex, **MRI** magnetic resonance imaging, **OWM** occipital white matter, **PC** parietal cortex, **POC** parieto-occipital cortex, **S1** somatosensory cortex, **SVZ** subventricular zone, **V1** primary visual cortex, **WM** white matter.

† No brains from CLN6 Merino sheep were available for neuropathological investigations before the age of 7 months.

* Cross sectional measure of brain weights from CLN6 affected Merino sheep aged 20 months and over.

Table 8.1 Correlation of neuropathological and *in vivo* measures of disease in CLN6 affected Merino sheep

Age (months)	Clinical signs	Vision (Clinical)	Radiology (MRI)	Neuropathology †				
				Brain weight	Neuronal loss	Neuroinflammation	Neurogenesis	Storage
0	Normal							
1								
2								
3								
4	Normal			~73 g				
5								
6	Low head carriage, baulking at gates and shadows, mild behavioural changes	Head tilt	Reduced ICV, GM, WM and increased CSF volumes.					
7								
8	Difficulties on steps, reduced herding instinct, mild stereotypic behaviour	Largely normal, slightly altered PLR and pupillary size in dim light	Largest amount of GM loss in PC, V1, FC. Cerebellar cortex largely spared	~84 g	V1, POC, Ent	Lamina II/III of V1 and POC. Less in laminae II/III of M1 and laminae IV-VI of V1. Some in HP, LGN and OWM	Increased in SVZ. Clusters of newly formed cells in lamina I/II of cortex	Abundant throughout entire brain. More in cerebrum than in cerebellum
9								
10								
11				~69 g				
12	Poor response to auditory stimuli, reduced awareness, somnolence, stereotypic behaviour, sham eating/drinking, intermittent localised tremors	Functionally blind						
13					V1, POC, Ent, FC, S1	As above. Increased in laminae IV-VI of V1, POC		
14								
15								
16	Inducible tremor				V1, POC, Ent, FC, S1, M1	As above. Increased in laminae IV-VI of M1		
17	Humane endpoints from here ↓							
18								
19				~62 g	Few cortical neurons remain	As above. Increased in HP, LGN and WM	Much less prominent	Increased overall, more in cerebrum than in cerebellum
20								
21				~57g *				
22								
23								
24								

Table 8.2 Correlation of neuropathological and *in vivo* measures of disease in CLN6 affected South Hampshire sheep

Age (months)	Clinical signs	Vision (ERG and clinical)	Radiology (CT)	Neuropathology				
				Brain weight	Neuronal loss	Neuroinflammation	Neurogenesis	Storage
0	Normal	Clinically normal		~50 g		Foci in lamina II/III of V1	SVZ, HP and Cer	Sparse, only neuronal cells
1								
2				~70 g	V1, POC	Lamina II/III of V1 and POC		
3		Normal ERG	ICV near normal					
4				~75 g				
5		ERG amplitudes slightly reduced but stable	ICV increase like normal					
6				~70 g			SVZ, cortical lamina II/III	Widespread, mainly neuronal
7	Low head carriage,		ICV loss begins					
8	baulking through gates and shadows, difficulties on steps							
9			Slow ICV loss	~68 g	V1, POC, S1			
10		Sudden drop of ERG amplitudes						
11								
12	Self-segregation, reduced herding instinct	Functionally blind based on visual acuity tests	Rapid ICV loss	~68 g	V1, POC, S1, Ent, FA	Lamina II/III and IV-VI of POC, V1, M1, basal ganglia and thalamus		Neuronal and non-neuronal
13								
14								
15	Proprioceptive deficits, facial tics, reduced mentation, decreased acoustic startle reflex	Near abolished ERG amplitudes						
16								
17			Average ICV loss: 5.8 ± 2.5 ml since 3 months of age					
18	Tetanic seizures,	Humane endpoints from here ↓		~66 g	V1, POC, S1, FA, Ent, M1	Spanning entire cortex		Mostly non-neuronal/ brain macrophages
19	sham eating/drinking, stereotypic behaviour							
20								
21								
22								
23	Spontaneous seizures, terminal				Few cortical neurons remain	Widespread through entire brain	Much less prominent.	Widespread through entire brain
24				~58 g				

Table 8.3 Correlation of neuropathological and *in vivo* measures of disease in CLN5 affected Borderdale sheep

Age (months)	Clinical signs	Vision (ERG and clinical)	Radiology (CT)	Neuropathology				
				Brain weight	Neuronal loss	Neuroinflammation	Neurogenesis	Storage
0	Normal	Clinically normal		~55 g	Initial signs in V1	Foci in lamina II/III of POC and V1	SVZ, HP and Cer	Sparse, only neuronal cells
1								
2								
3		Normal ERG	ICV 90% of normal, small increase of ICV					
4				~82 g	V1, POC, S1	Lamina II/III of POC and V1	Prominent in SVZ, cortical lamina II/III	Widespread, mainly neuronal
5		Normal ERG	Small ICV loss					
6	Low head carriage, baulking through gates and shadows, difficulties on steps		ICV stable, neither growth nor loss	~80 g		Lamina II/III of POC, V1 and M1		
7		Linear decline of ERG amplitudes begins						
8								
9				~79 g	V1, POC, S1, FA	Lamina II/III and IV-VI of POC, V1, M1, basal ganglia and thalamus		
10	Self-segregation, reduced herding instinct	Functionally blind based on visual acuity tests	Linear loss of ICV begins					
11								
12				~78 g	V1, POC, S1, FA, Ent		SVZ, cortical lamina II/III	Neuronal and non-neuronal
13	Increased somnolence, proprioceptive deficits, facial tremors,							
14	stereotypic behaviour, sham eating/drinking	Reduced awareness, unresponsive, loss of body condition		~76 g	V1, POC, S1, FA, Ent, M1	Spanning entire cortex		
15								
16		ERG responses abolished						
17								
18	Humane endpoints from here ↓		Average ICV loss: 6.7 ± 2.6 ml since 3 months of age	~71 g	Entire cortical mantle, few cortical neurons remain	Widespread through entire brain	Prominent in SVZ, cortical lamina II/III	Mostly non-neuronal/ brain macrophages
19								
20								
21								
22								
23								
24	Spontaneous seizures, terminal			~62 g			Much less prominent	Widespread through entire brain

8.1.2 Longitudinal monitoring and treatment trials

Currently gene therapy is the most promising treatment strategy for most of the NCLs, as it enables treatment of disease even when the gene product remains elusive. The methods for longitudinal *in vivo* monitoring developed in this thesis have proven successful in describing treatment efficacy in ovine NCL therapy trials (Chapter 7). The ERG measures showed that the intracerebroventricular delivery of gene therapy had no effect on retinal function and the ICV measures showed some loss of brain volume after the therapy was delivered. The loss of retinal function was expected, as it is unlikely for therapy delivered to the CSF to reach the retina. Similar findings have been described after enzyme replacement therapy in *TPP1*^{-/-} dogs (Whiting et al., 2014). However, a previous gene therapy trial in *CLN5*^{-/-} sheep resulted in a longer preservation of eyesight (up to approximately 24 months of age) (Mitchell, 2016). Two major differences exist between the previous trial and the trial described in Chapter 7. Firstly, the sheep in the previous trial received therapy at 3 months of age, before exhibiting any clinical signs, whereas the sheep in the present trial received therapy at 7 months of age, when pathological changes had already occurred. From the neuropathological studies it is known that the visual cortex is one of the areas affected earliest and strongest by neuronal loss in all three ovine models (Oswald et al., 2005; Mitchell, 2016; Chapter 3). Likewise, the longitudinal ERG observations described in Chapter 5 showed that in *CLN5*^{-/-} Borderdale sheep, a significant reduction of ERG amplitudes was evident at 9 months, and at 7 months this trend was already visible (**Figure 7.4**). Therefore it is to be expected that some visual loss had already occurred in the sheep before treatment at 7 months of age and that this loss would not be able to be recovered. Secondly, and more interestingly, are the differences in therapy delivery between the present trial and the previous gene therapy trial. While in the present trial the entire therapy dose was delivered intracerebroventricularly, the previous trial also included parenchymal injections into the parietal cortex and occipital lobe. It may be that the close proximity of the visual cortex to these areas has led to an improved therapeutic effect in the visual cortex compared with the intracerebroventricular delivery of therapy in the present trial. This would indicate that the initial blindness seen in ovine NCL is mainly due to neuronal loss from the central visual pathways and the later visual impairment is due to the loss of photoreceptor cells.

The ICV reduction seen in the present treatment trial indicates that not all neuropathology can be halted after therapy delivery (**Figure 7.3**), especially in the highly affected areas of the brain such as the occipital lobe and visual cortex, which was visualised through 3-D reconstructions of ICVs (**Figure 7.4**). Several explanations for this are possible. If the disease processes in these areas were already advanced at the time of therapy delivery, as discussed above, the therapy might have slowed the neuropathological changes down rather than fully halting them. Similar observations have been

made in TPP1 deficient dogs that received AAV mediated gene therapy (Katz et al., 2015). Furthermore, it could be suggested that intracerebroventricular delivery of gene therapy is not sufficient for the complete rescue of heavily affected brain areas and that parenchymal injections are needed in these regions. The AAV9 viral vector is mainly neurotrophic and in the light of substantial neuronal loss and astrocytic infiltration occurring early in certain areas of the brain in ovine NCL, the use of astrocytrophic viral vectors such as AAV5, vectors that transduce both neurons and astrocytes such as AAV4, or a combination of vectors could be beneficial when treating post-symptomatic animals (Davidson, 2000; Liu et al., 2005; Cearley & Wolfe, 2006).

Another point that needs critical consideration is the question of repeated delivery of gene therapy, as an attenuation of the vector or loss of function of the protein might arise over time. The results presented in Chapter 7 indicate some delayed ICV loss in treated sheep and a delay rather than complete prevention of clinical signs was also described in the TPP1 AAV9 dog trial (Katz et al., 2015). Careful consideration of serotypes for re-injection strategies is needed to prevent immune responses interfering with the therapy.

8.1.3 Statistical consideration

As in all fields of research statistical issues need to be considered carefully when working with large animal models. In research in general, and in translational research based on rodent models, the traditional goal is to reach results that show significance based on *P*-values. In recent years the controversy around the use of *P*-values has been increasingly discussed and alternatives suggested (Sullivan & Feinn, 2012; Cumming, 2013). Small animal models, with large sample sizes and easily repeatable experiments fit the traditional approach of reaching significance through a large numbers of observations. If the sample size is large enough, most differences will appear to be significant, even if they have no clinical relevance (Sullivan & Feinn, 2012). Numbers in large animal model research, however, are often limited by animal availability, housing capacities, practicality of animal handling and care, and extended generation intervals. This is reflected in the relatively small sample sizes prevailing in the studies described in this thesis, as well as by others conducting trials in large animal models of the NCLs, where experimental group sizes rarely exceed 10 animals (Whiting et al., 2013; Katz et al., 2015; Mitchell, 2016). Effect size offers a valuable addition, or even alternative, to *P*-values to indicate clinical relevance of findings, as large effects can be detected even in small sample sizes (Sullivan & Feinn, 2012; Cumming, 2013). The inclusion of measures of effect size, such as differences between means, means and their confidence intervals or Cohen's *d* in the reporting of translational results should be encouraged.

8.2 FUTURE DIRECTION

The current studies have demonstrated the value of longitudinal *in vivo* monitoring in ovine NCL research as well as the usefulness of large animal models for translational research of neurodegenerative diseases. Furthermore it is important to note that the present findings provide a suite of non-invasive methods for monitoring both the course of the disease and the effectiveness of therapeutic trials that are equally translatable to humans and could not have been derived so well from rodent-based investigations. Nevertheless, room for improvement always exists, and other *in vivo* monitoring tools could, and should, be added.

8.2.1 Imaging

The present studies have demonstrated the importance of *in vivo* neuroimaging for the collection of translational data of disease development and treatment efficacy. Although MRI has superior tissue contrast, CT offers several advantages over MRI. Generally the image acquisition is much faster with CT than MRI, leading to reduced costs, higher throughput of animals and reduced need for anaesthesia and the risks that are correlated with this (Kemmling et al., 2012). Furthermore, the access to MRI is limited by logistics and pricing, leaving CT scanning as the most readily available option for regular monitoring of large numbers of animals.

In the light of the potential availability of a high-resolution CT scanner for the monitoring of future ovine NCL trials, the use of TPMs for CT scanning should be considered. Kemmling et al. (2012) have suggested techniques for human MRI derived TPMs that can be used for segmentation of CT images so individual tissue volumes (GM, WM, CSF) can be measured on these. Similar TPMs could be developed for sheep to enable more detailed *in vivo* monitoring of neuropathology in the NCL sheep models or other ovine models of neuropathological disease.

8.2.2 Vision

The results presented in this thesis show the value of electroretinography for the monitoring of visual impairment in ovine NCL. Furthermore the techniques developed in Chapter 5 could be used for the work described in Chapter 7 to show that intracerebroventricular delivery of gene therapy had no beneficial effect on eyesight in *CLN5*^{-/-} sheep. These and previous results from ovine NCL gene therapy trials (Mitchell, 2016) stress the point that a separate, ocular delivery of gene therapy is needed to correct blindness in ovine NCL. Other retinopathies have been treated successfully by intravitreal or ocular gene therapy in human trials or animal models. For instance, AAV2 mediated subretinal gene therapy for Leber congenital amaurosis has been shown to be effective in human patients (Bainbridge et al., 2008; Cideciyan et al., 2009). Both subretinal and intravitreal AAV mediated gene therapy have been successful in treating different forms of MPS in animal models,

which is promising for the LSDs in general (Ho et al., 2002; Hennig et al., 2004) and intravitreal delivery of AAV2 mediated gene therapy has improved disease phenotype in CLN1 (PPT1) mice (Griffey et al., 2005). Subretinal gene therapy using an AAV5 vector has led to phenotypic correction of achromatopsia in a sheep model (Banin et al., 2015). These results are all promising for the halt of ocular pathology in ovine and human NCLs by either intravitreal or subretinal delivery of gene therapy. Currently a trial of intravitreal delivery of AAV9 mediated gene therapy to NCL affected sheep is underway (Dr Nadia Mitchell, University of Otago). Careful monitoring of ocular pathology is crucial for the collection of translational data. The ERG methods presented in this thesis are of a yes/no character and are a robust and rapid test for determining retinal function. However, for future gene therapy trials, a more in-depth assessment of retinal function might be beneficial. To achieve this, a more detailed ERG protocol could be utilised, such as the protocols described in the 'Guidelines for clinical electroretinography in the dog' that were proposed by the European College of Veterinary Ophthalmology and that largely follow the standardised protocols for ERG in humans suggested by the International Society of Clinical Electrophysiology of Vision (Narfström et al., 2002; Ekesten et al., 2013). Furthermore, for *in vivo* monitoring of the cellular levels of the retina it could be beneficial to include optical coherence tomography (OCT) in the assessment of treatment trials. OCT has been utilised in the human ocular gene therapy trials described above and could yield useful translational data (Bainbridge et al., 2008; Cideciyan et al., 2009). In addition it could be interesting to investigate and decipher the central and peripheral components of blindness in ovine NCL. Visual evoked potentials (VEP) or functional MRI (fMRI) could facilitate some of this, as the capacity of central visual pathways to respond to a visual stimulus can be tested this way.

8.3 LARGE ANIMAL MODELS IN TRANSLATIONAL RESEARCH

This thesis emphasised the importance of large animal models for translational research. In recent years the discussion about issues regarding the use of small animal models has increased and concerns have been raised about the high rate of failures of clinical trials reviewed by Garner (2014). It has been pointed out that between the years 2011 and 2012 only 20% of clinical trials reached phase II clinical trials and 56% of the failures were due to lack of efficacy (Arrowsmith & Miller, 2013). Others have found that only one in nine compounds that enter human clinical trial will reach the market (Garner, 2014). In Alzheimer disease research for example, out of 200 drug candidates that had effect in transgenic mice models, only two showed efficacy in human clinical trials (Zahs & Ashe, 2010). Although a range of factors influences these results, concerns have been expressed as to whether or not the animal models that are used to identify possible drug candidates are truly mimicking human pathology (Phaneuf et al., 1996; Grubb & Boucher, 1999; van der Worp et al.,

2010; Zahs & Ashe, 2010). It should be questioned whether relying on small animal models for the majority of translational research is feasible, not only in a financial but also in an ethical sense, as it appears that both resources and animals are wasted on research that might be intrinsically unsuitable for translation. The ovine NCL research, and this thesis as a part of it, prove the importance of large animal models for human disease research. The development of next generation sequencing technologies and the completion of the full genome sequence of sheep should enable the screening of populations of domesticated sheep for genetic diseases that could be utilised as human disease models (Jiang et al., 2014; Pinnapureddy et al., 2015). Furthermore it is to be expected that the recent and ongoing progresses in gene editing techniques, such as the use of CRISPR/Cas9 genome editing, can be utilised to develop purpose-built large animal models for translational research. In these cases the collection of longitudinal data through *in vivo* monitoring will be crucial for translational success.

8.4 CONCLUSION

Throughout the work described in this thesis, techniques for longitudinal *in vivo* monitoring have been developed that could be correlated with the progression of neuropathological events in all the ovine NCL models. The neuropathology of the CLN6 Merino sheep is largely similar to that of the CLN5 Borderdale and CLN6 South Hampshire models. Standardised techniques for longitudinal *in vivo* monitoring of brain volume changes through CT scanning and eyesight through ERG were developed and have proven useful in the monitoring of treatment efficacy. MR imaging has been explored for the *in vivo* monitoring of regional changes in the brain throughout the natural history on ovine NCL and initial results were promising.

This thesis indicates a range of questions and ideas for future investigations. Can the central vs. the peripheral components of blindness in ovine NCL be deciphered using more advanced ERG techniques combined with other measures of visual function such as OCT, VEP or fMRI? Can CT scanning yield greater detail for the *in vivo* investigation of the regionality of cortical atrophy in ovine NCL? Does an age-related loss of brain volume occur in healthy sheep? Will ocular gene therapy halt the peripheral component of blindness in ovine NCL and are the methods presented here sufficient for the *in vivo* monitoring of this? Would other viral vectors improve the outcome of gene therapy by transducing other cells than only neurons? Does the effect of gene therapy decrease over time and is repeated delivery of therapy needed? These questions indicate the need for further research, but do not take away from the importance of the techniques developed throughout this work and the results presented for the use of large animal models in translational research.

REFERENCES

- Åberg L, Autti T, Cooper JD, Elleder M, Haltia M, Jalanko A, Kitzmüller C, Kopra O, Mole SE, Nuutila A, Peltonen L, Punkari M-L, Rapola J & Tyynelä J (2011). CLN5. The Neuronal Ceroid Lipofuscinoses (Batten Disease). (ed by SE Mole, RE Williams & HH Goebel) 2nd edn. Oxford University Press, New York, pp 140–158.
- Alroy J, Braulke T, Cismondi IA, Cooper JD, Creegran D, Elleder M, Kitzmüller C, Kohan R, Kohlschütter A, Mole SE, Noher de Halac I, Pfannl R & Schulz A (2011). CLN6. The Neuronal Ceroid Lipofuscinoses (Batten Disease). (ed by SE Mole, RE Williams & HH Goebel) 2nd edn. Oxford University Press, New York, pp 159–175.
- Anderson GW, Goebel HH & Simonati A (2013). Human pathology in NCL. *Biochimica et Biophysica Acta* 1832:1807–1826.
- Andrade DM, Paton T, Turnbull J, Marshall CR, Scherer SW & Minassian BA (2012). Mutation of the CLN6 gene in teenage-onset progressive myoclonus epilepsy. *Pediatric Neurology* 47:205–208.
- Arimitsu T, Di Chiro G, Brooks RA & Smith PB (1977). White-gray matter differentiation in computed tomography. *Journal of Computer Assisted Tomography* 1:437–442.
- Armstrong D, Quisling RG, Webb A & Koppang N (1983). Computed tomographic and nuclear magnetic resonance correlation of canine ceroid-lipofuscinosis with aging. *Neurobiology of Aging* 4:297–303.
- Arrowsmith J & Miller P (2013). Trial Watch: Phase II and Phase III attrition rates 2011–2012. *Nature Reviews Drug Discovery* 12:569–569.
- Arsov T, Smith KR, Damiano J, Franceschetti S, Canafoglia L, Bromhead CJ, Andermann E, Vears DF, Cossette P, Rajagopalan S, McDougall A, Sofia V, Farrell M, Aguglia U, Zini A, Meletti S, Morbin M, Mullen S, Andermann F, Mole SE, Bahlo M & Berkovic SF (2011). Kufs disease, the major adult form of neuronal ceroid lipofuscinosis, caused by mutations in CLN6. *American Journal of Human Genetics* 88:566–573.
- Arvidsson A, Collin T, Kirik D, Kokaia Z & Lindvall O (2002). Neuronal replacement from endogenous precursors in the adult brain after stroke. *Nature Medicine* 8:963–970.
- Ashburner J & Friston KJ (2005). Unified segmentation. *NeuroImage* 26:839–851.
- Autti T, Raininko R, Launes J, Nuutila A & Santavuori P (1992). Jansky-Bielschowsky variant disease: CT, MRI, and SPECT findings. *Pediatric Neurology* 8:121–126.
- Bainbridge JWB, Smith AJ, Barker SS, Robbie S, Henderson R, Balaggan K, Viswanathan A, Holder GE, Stockman A, Tyler N, Petersen-Jones S, Bhattacharya SS, Thrasher AJ, Fitzke FW, Carter BJ, Rubin GS, Moore AT & Ali RR (2008). Effect of gene therapy on visual function in Leber's congenital amaurosis. *New England Journal of Medicine* 358:2231–2239.
- Banin E, Gootwine E, Obolensky A, Ezra-Elia R, Ejzenberg A, Zelinger L, Honig H, Rosov A, Yamin E, Sharon D, Averbukh E, Hauswirth WW & Ofri R (2015). Gene augmentation therapy restores retinal function and visual behavior in a sheep model of CNGA3 achromatopsia. *Molecular Therapy* 23:1423–1433.
- Barber TW, Brockway JA & Higgins LS (1970). The density of tissues in and about the head. *Acta neurologica scandinavica* 46:85–92.
- Bell ST, Kay GW, Jay NP & Palmer DN (2005). X-Ray CT cranial cavity volume measurement using a

- non-contiguous scanning protocol to measure brain atrophy in ovine NCL. Proceedings of the 10th International Congress on Neuronal Ceroid Lipofuscinosis.
- Berkovic SF, Carpenter S, Andermann E & Wolfe LS (1988). Kufs Disease: a critical reappraisal. *Brain* 111:27–62.
- Bible E, Gupta P, Hofmann SL & Cooper JD (2004). Regional and cellular neuropathology in the palmitoyl protein thioesterase-1 null mutant mouse model of infantile neuronal ceroid lipofuscinosis. *Neurobiology of Disease* 16:346–359.
- Bras J, Verloes A, Schneider SA, Mole SE & Guerreiro RJ (2012). Mutation of the parkinsonism gene ATP13A2 causes neuronal ceroid-lipofuscinosis. *Human Molecular Genetics* 21:2646–2650.
- Bronson RT, Donahue LR, Johnson KR, Tanner A, Lane PW & Faust JR (1998). Neuronal ceroid lipofuscinosis (nclf), a new disorder of the mouse linked to chromosome 9. *American Journal of Medical Genetics* 77:289–297.
- Bronson RT, Lake BD, Cook S, Taylor S & Davisson MT (1993). Motor neuron degeneration of mice is a model of neuronal ceroid lipofuscinosis (Batten’s disease). *Annals of Neurology* 33:381–385.
- Broom MF, Zhou C, Broom JE, Barwell KJ, Jolly RD & Hill DF (1998). Ovine neuronal ceroid lipofuscinosis: a large animal model syntenic with the human neuronal ceroid lipofuscinosis variant CLN6. *Journal of Medical Genetics* 35:717–721.
- Brown KT (1968). The electroretinogram: Its components and their origins. *Vision Research* 8:633–677.
- Brown KT & Wiesel TN (1961). Localization of origins of electroretinogram components by intraretinal recording in the intact cat eye. *Journal of Physiology* 158:257–280.
- Brus M, Meurisse M, Franceschini I, Keller M & Lévy F (2010). Evidence for cell proliferation in the sheep brain and its down-regulation by parturition and interactions with the young. *Hormones and Behavior* 58:737–746.
- Brus M, Meurisse M, Gheusi G, Keller M, Lledo PM & Lévy F (2013). Dynamics of olfactory and hippocampal neurogenesis in adult sheep. *Journal of Comparative Neurology* 521:169–188.
- Butt MT (2011). Morphologic changes associated with intrathecal catheters for direct delivery to the central nervous system in preclinical studies. *Toxicologic Pathology* 39:213–219.
- Carroll JA, Walker MA, Hartsfield SM, McArthur NH & Welsh TH (2007). Visual documentation of ovine pituitary gland development with magnetic resonance imaging following zeranol treatment. *Laboratory Animals* 41:120–127.
- Casal M & Haskins M (2006). Large animal models and gene therapy. *European Journal of Human Genetics* 14:266–272.
- Cearley CN & Wolfe JH (2006). Transduction characteristics of adeno-associated virus vectors expressing cap serotypes 7, 8, 9, and Rh10 in the mouse brain. *Molecular Therapy* 13:528–537.
- Chang M, Cooper JD, Davidson BL & Mole SE (2011). Therapeutic strategies. *The Neuronal Ceroid Lipofuscinoses (Batten Disease)*. (ed by SE Mole, RE Williams & HH Goebel) 2nd edn. Oxford University Press, pp 343–357.
- Chen JZ (2016). A molecular dissection of neuroinflammation in ovine Batten disease. PhD thesis, Lincoln University, Lincoln, New Zealand.
- Chow RL & Lang RA (2001). Early Eye Development in Vertebrates. *Annual Review of Cell and*

Developmental Biology 17:255–296.

- Cideciyan A V, Hauswirth WW, Aleman TS, Kaushal S, Schwartz SB, Boye SL, Windsor EAM, Conlon TJ, Sumaroka A, Pang J-J, Roman AJ, Byrne BJ & Jacobson SG (2009). Human RPE65 gene therapy for Leber congenital amaurosis: persistence of early visual improvements and safety at 1 year. *Human gene therapy* 20:999–1004.
- Clarkson MJ, Cardoso MJ, Ridgway GR, Modat M, Leung KK, Rohrer JD, Fox NC & Ourselin S (2011). A comparison of voxel and surface based cortical thickness estimation methods. *NeuroImage* 57:856–865.
- Cook RW, Jolly RD, Palmer DN, Tammen I, Broom MF & McKinnon R (2002). Neuronal ceroid lipofuscinosis in Merino sheep. *Australian Veterinary Journal* 80:292–297.
- Cooper JD, Messer A, Feng AK, Chua-Couzens J & Mobley WC (1999). Apparent loss and hypertrophy of interneurons in a mouse model of neuronal ceroid lipofuscinosis: evidence for partial response to insulin-like growth factor-1 treatment. *The Journal of Neuroscience* 19:2556–2567.
- Cooper JD, Russell C & Mitchison HM (2006). Progress towards understanding disease mechanisms in small vertebrate models of neuronal ceroid lipofuscinosis. *Biochimica et Biophysica Acta - Molecular Basis of Disease* 1762:873–889.
- Cooper JD, Tarczyluk MA & Nelvagal HR (2015). Towards a new understanding of NCL pathogenesis. *Biochimica et Biophysica Acta - Molecular Basis of Disease* 1852:2256–2261.
- Cotman SL, Karaa A, Staropoli JF & Sims KB (2013). Neuronal ceroid lipofuscinosis: Impact of recent genetic advances and expansion of the clinicopathologic spectrum topical collection on genetics. *Current Neurology and Neuroscience Reports* 13:366.
- Courchesne E, Chisum HJ, Townsend J, Cowles A, Covington J, Egaas B, Harwood M, Hinds S & Press GA (2000). Normal brain development and aging: Quantitative analysis at in vivo MR imaging in healthy volunteers. *Radiology* 216:672–682.
- Cowey A & Stoerig P (1997). Visual detection in monkeys with blindsight. *Neuropsychologia* 35:929–939.
- Cumming G (2013). The new statistics: a how-to guide. *Australian Psychologist* 48:161–170.
- Davidson BL (2000). From the Cover: Recombinant adeno-associated virus type 2, 4, and 5 vectors: Transduction of variant cell types and regions in the mammalian central nervous system. *Proceedings of the National Academy of Sciences of the United States of America* 97:3428–3432.
- Dihanich S, Palmer DN, Oswald MJ, Williams BP, Schwartz H, Kay G & Cooper JD (2009). In vivo and in vitro evidence for adult neurogenesis in CLN6 sheep. *Proceedings of the 27th International Australasian Winter Conference on Brain Research*. Queenstown, p 64.
- Dihanich S, Rowlands D, Valero J, Wong AM, Parviainen L, Mitchison HM, Williams BP, Thuret S & Cooper JD (2012). Evidence for altered neurogenesis in mouse models of NCL - an attempt of self-repair? 13th International Conference on Neuronal Ceroid Lipofuscinoses (Batten Disease) & Parent Organisation Meeting. London, p O17.
- Dreyer A, Stroh A, Pösel C, Findeisen M, von Geymüller T, Lobsien D, Nitzsche B & Boltze J (2012). Frameless stereotaxy in sheep neurosurgical and imaging techniques for translational stroke research. *Advances in the Preclinical Study of Ischemic Stroke*. (ed by M Balestrino) InTech, Available from: <http://www.intechopen.com/books/advances-in-the-preclinical-study-of-ischemic-stroke/frameless-stereotaxy-in-sheep-neurosurgical-and-imaging-techniques-for->

translational-stroke-research, pp 21–46.

- Dyke J, Sondhi D, Voss H, Shungu D, Mao X, Yohay K, Worgall S, Hackett N, Hollmann C, Yeotsas M, Jeong AL, Van de Graaf B, Cao I, Kaminsky S, Heier LA, Rudser KD, Souweidane MM, Kaplitt MG, Kosofsky B, Crystal R & Ballon D (2013). Assessment of disease severity in late infantile neuronal ceroid lipofuscinosis using whole brain multiparametric MR imaging. *American Journal of Neuroradiology* 34:884–889.
- Dyke JP, Sondhi D, Voss HU, Yohay K, Hollmann C, Mancenido D, Kaminsky SM, Heier LA, Rudser KD, Kosofsky B, Casey BJ, Crystal RG & Ballon D (2016). Brain region-specific degeneration with disease progression in late infantile neuronal ceroid lipofuscinosis (CLN2 disease). *American Journal of Neuroradiology* 37:1160–1169.
- Eaton SL & Wishart TM (2017). Bridging the gap: large animal models in neurodegenerative research. *Mammalian Genome* 28:324–337.
- Ebinger P (1974). A cytoarchitectonic volumetric comparison of brains in wild and domestic sheep. *Zeitschrift für Anatomie und Entwicklungsgeschichte* 144:267–302.
- Edland SD, Xu Y, Plevak M, O’Brien P, Tangalos EG, Petersen RC & Jack CR (2002). Total intracranial volume: Normative values and lack of association with Alzheimer’s disease. *Neurology* 59:272–274.
- Ekesten B, Komáromy AM, Ofri R, Petersen-Jones SM & Narfström K (2013). Guidelines for clinical electroretinography in the dog: 2012 update. *Documenta ophthalmologica. Advances in ophthalmology* 127:79–87.
- Ella A, Delgadillo JA, Chemineau P & Keller M (2017). Computation of a high-resolution MRI 3D stereotaxic atlas of the sheep brain. *Journal of Comparative Neurology* 525:676–692.
- Ella A & Keller M (2015). Construction of an MRI 3D high resolution sheep brain template. *Magnetic Resonance Imaging* 33:1329–1337.
- Elleder M, Kousi M, Lehesjoki A-E, Mole SE, Siintola E & Topcu M (2011). CLN7. The Neuronal Ceroid Lipofuscinoses (Batten Disease). (ed by SE Mole, RE Williams & HH Goebel) 2nd edn. Oxford University Press, pp 176–188.
- Ericsson AC, Crim MJ & Franklin CL (2013). A brief history of animal modeling. *Missouri Medicine Journal* 110:201–205.
- Farias ST, Mungas D, Reed B, Carmichael O, Beckett L, Harvey D, Olichney J, Simmons A & DeCarli C (2012). Maximal brain size remains an important predictor of cognition in old age, independent of current brain pathology. *Neurobiology of Aging* 33:1758–1768.
- Faust JR, Rodman JS, Daniel PF, Dice JF & Bronson RT (1994). Two related proteolipids and dolichol-linked oligosaccharides accumulate in motor neuron degeneration mice (mnd/mnd), a model for neuronal ceroid lipofuscinosis. *Journal of Biological Chemistry* 269:10150–10155.
- Fearnley IM, Walker JE, Martinus RD, Jolly RD, Kirkland KB, Shaw GJ & Palmer DN (1990). The sequence of the major protein stored in ovine ceroid lipofuscinosis is identical with that of the dicyclohexylcarbodiimide-reactive proteolipid of mitochondrial ATP synthase. *Biochemical Journal* 268:751–758.
- Fedorov A, Beichel R, Kalpathy-Cramer J, Finet J, Fillion-Robin J-C, Pujol S, Bauer C, Jennings D, Fennessy F, Sonka M, Buatti J, Aylward S, Miller J V, Pieper S & Kikinis R (2012). 3D Slicer as an image computing platform for the Quantitative Imaging Network. *Magnetic Resonance Imaging* 30:1323–1341.

- Fratantoni JC, Hall CW & Neufeld EF (1968). Hurler and Hunter syndromes: Mutual correction of the defect in cultured fibroblasts. *Science* 162:570–572.
- Frugier T, Mitchell NL, Tammen I, Houweling PJ, Arthur DG, Kay GW, van Diggelen OP, Jolly RD & Palmer DN (2008). A new large animal model of CLN5 neuronal ceroid lipofuscinosis in Borderdale sheep is caused by a nucleotide substitution at a consensus splice site (c.571+1G>A) leading to excision of exon 3. *Neurobiology of Disease* 29:306–315.
- Gao H, Boustany R-MN, Espinola JA, Cotman SL, Srinidhi L, Antonellis KA, Gillis T, Qin X, Liu S, Donahue LR, Bronson RT, Faust JR, Stout D, Haines JL, Lerner TJ & MacDonald ME (2002). Mutations in a novel CLN6-encoded transmembrane protein cause variant neuronal ceroid lipofuscinosis in man and mouse. *American Journal of Human Genetics* 70:324–335.
- Garner JP (2014). The significance of meaning: Why do over 90% of behavioral neuroscience results fail to translate to humans, and what can we do to fix it? *Institute of Laboratory Animal Resources Journal* 55:438–456.
- de Gelder B, Tamietto M, van Boxtel G, Goebel R, Sahraie A, van den Stock J, Stienen BMC, Weiskrantz L & Pegna A (2008). Intact navigation skills after bilateral loss of striate cortex. *Current Biology* 18:R1128–R1129.
- Goebel HH (1992). Retina in various animal-models of neuronal ceroid-lipofuscinosis. *American Journal of Medical Genetics* 42:605–608.
- Goebel HH, Fix JD & Zeman W (1974). The fine structure of the retina in neuronal ceroid-lipofuscinosis. *American Journal of Ophthalmology* 77:25–39.
- Good CD, Johnsrude I, Ashburner J, Henson RN, Friston KJ & Frackowiak RS (2001). Cerebral asymmetry and the effects of sex and handedness on brain structure: a voxel-based morphometric analysis of 465 normal adult human brains. *NeuroImage* 14:685–700.
- Graydon RJ & Jolly RD (1984). Ceroid-lipofuscinosis (Batten’s disease). Sequential electrophysiologic and pathologic changes in the retina of the ovine model. *Investigative Ophthalmology & Visual Science* 25:294–301.
- Griffey M, Bible E, Vogler C, Levy B, Gupta P, Cooper J & Sands MS (2004). Adeno-associated virus 2-mediated gene therapy decreases autofluorescent storage material and increases brain mass in a murine model of infantile neuronal ceroid lipofuscinosis. *Neurobiology of Disease* 16:360–369.
- Griffey M, Macauley SL, Ogilvie JM & Sands MS (2005). AAV2-mediated ocular gene therapy for infantile neuronal ceroid lipofuscinosis. *Molecular Therapy* 12:413–421.
- Griffey MA, Wozniak D, Wong M, Bible E, Johnson K, Rothman SM, Wentz AE, Cooper JD & Sands MS (2006). CNS-directed AAV2-mediated gene therapy ameliorates functional deficits in a murine model of infantile neuronal ceroid lipofuscinosis. *Molecular Therapy* 13:538–547.
- Grubb BR & Boucher RC (1999). Pathophysiology of gene-targeted mouse models for cystic fibrosis. *Physiological Reviews* 79:S193–S214.
- Gur RC, Mozley PD, Resnick SM, Gottlieb GL, Kohn M, Zimmerman R, Herman G, Atlas S, Grossman R & Berretta D (1991). Gender differences in age effect on brain atrophy measured by magnetic resonance imaging. *Proceedings of the National Academy of Sciences of the United States of America* 88:2845–2849.
- Hacker H & Artmann H (1978). The calculation of CSF spaces in CT. *Neuroradiology* 16:190–192.

- Hainsworth DP, Liu GT, Hamm CW & Katz ML (2009). Funduscopy and angiographic appearance in the neuronal ceroid lipofuscinoses. *Retina* 29:657–668.
- Hall NA, Lake BD, Dewjit NN & Patrick AD (1991). Lysosomal storage of subunit c of mitochondrial ATP synthase in Batten's disease (ceroid-lipofuscinosis). *Biochemical Journal* 275:269–272.
- Haltia M (2003). The neuronal ceroid-lipofuscinoses. *Journal of Neuropathology and Experimental Neurology* 62:1–13.
- Haltia M (2006). The neuronal ceroid-lipofuscinoses: From past to present. *Biochimica et Biophysica Acta* 1762:850–856.
- Harden A & Pampiglione G (1982). Neurophysiological studies (EEG/ERG/VEP/SEP) in 88 children with so-called neuronal ceroid lipofuscinosis. *Ceroid-Lipofuscinosis (Batten's Disease)*. (ed by D Armstrong, N Koppang & JA Rider) Elsevier Biomedical Press, Amsterdam, pp 61–70.
- Haskell RE, Hughes SM, Chiorini JA, Alisky JM & Davidson BL (2003). Viral-mediated delivery of the late-infantile neuronal ceroid lipofuscinosis gene, TPP-I to the mouse central nervous system. *Gene Therapy* 10:34–42.
- Heine C, Koch B, Storch S, Kohlschütter A, Palmer DN & Braulke T (2004). Defective endoplasmic reticulum-resident membrane protein CLN6 affects lysosomal degradation of endocytosed arylsulfatase A. *Journal of Biological Chemistry* 279:22347–22352.
- Heine C, Quitsch A, Storch S, Martin Y, Lonka L, Lehesjoki AE, Mole SE & Braulke T (2007). Topology and endoplasmic reticulum retention signals of the lysosomal storage disease-related membrane protein CLN6. *Molecular Membrane Biology* 24:74–87.
- Hennig AK, Ogilvie JM, Ohlemiller KK, Timmers AM, Hauswirth WW & Sands MS (2004). AAV-mediated intravitreal gene therapy reduces lysosomal storage in the retinal pigmented epithelium and improves retinal function in adult MPS VII mice. *Molecular Therapy* 10:106–116.
- Ho TT, Maguire AM, Aguirre GD, Surace EM, Anand V, Zeng Y, Salvetti A, Hopwood JJ, Haskins ME & Bennett J (2002). Phenotypic rescue after adeno-associated virus-mediated delivery of 4-sulfatase to the retinal pigment epithelium of feline mucopolysaccharidosis VI. *Journal of Gene Medicine* 4:613–621.
- Holm IE, Alstrup AKO & Luo Y (2016). Genetically modified pig models for neurodegenerative disorders. *Journal of Pathology* 238:267–287.
- Holmberg V, Jalanko A, Isosomppi J, Fabritius A-L, Peltonen L & Kopra O (2004). The mouse ortholog of the neuronal ceroid lipofuscinosis CLN5 gene encodes a soluble lysosomal glycoprotein expressed in the developing brain. *Neurobiology of Disease* 16:29–40.
- Holmberg V, Lauronen L, Autti T, Santavuori P, Savukoski M, Uvebrant P, Hofman I, Peltonen L & Järvelä I (2000). Phenotype-genotype correlation in eight patients with Finnish variant late infantile NCL (CLN5). *Neurology* 55:579–581.
- Hounsfield GN (1980). Computed medical imaging. *Science* 210:22–28.
- Houweling PJ, Cavanagh JAL, Palmer DN, Frugier T, Mitchell NL, Windsor PA, Raadsma HW & Tammen I (2006). Neuronal ceroid lipofuscinosis in Devon cattle is caused by a single base duplication (c.662dupG) in the bovine CLN5 gene. *Biochimica et Biophysica Acta* 1762:890–897.
- Hughes SM, Hope KM, Xu JB, Mitchell NL & Palmer DN (2014). Inhibition of storage pathology in prenatal CLN5-deficient sheep neural cultures by lentiviral gene therapy. *Neurobiology of*

Disease 62:543–550.

- Isosomppi J, Vesa J, Jalanko A & Peltonen L (2002). Lysosomal localization of the neuronal ceroid lipofuscinosis CLN5 protein. *Human Molecular Genetics* 11:885–891.
- Jacobsen JC, Bawden CS, Rudiger SR, McLaughlan CJ, Reid SJ, Waldvogel HJ, MacDonald ME, Gusella JF, Walker SK, Kelly JM, Webb GC, Faull RLM, Rees MI & Snell RG (2010). An ovine transgenic Huntington's disease model. *Human Molecular Genetics* 19:1873–1882.
- Jadav RH, Sinha S, Yasha TC, Aravinda H, Gayathri N, Rao S, Bindu PS & Satishchandra P (2014). Clinical, electrophysiological, imaging, and ultrastructural description in 68 patients with neuronal ceroid lipofuscinoses and its subtypes. *Pediatric Neurology* 50:85–95.
- Jelin AC, O'Hare E, Blakemore K, Jelin EB, Valle D & Hoover-Fong J (2017). Skeletal dysplasias: Growing therapy for growing bones. *Frontiers in Pharmacology* 8:79.
- Jessberger S & Parent JM (2015). Epilepsy and adult neurogenesis. *Cold Spring Harbor Perspectives in Biology* 7:a010277.
- Jeyakumar M, Thomas R, Elliot-Smith E, Smith DA, Van der Spoel AC, D'Azzo A, Perry VH, Butters TD, Dwek RA & Platt FM (2003). Central nervous system inflammation is a hallmark of pathogenesis in mouse models of GM1 and GM2 gangliosidosis. *Brain* 126:974–987.
- Jiang Y, Xie M, Chen W, Talbot R, Maddox JF, Faraut T, Wu C, Muzny DM, Li Y, Zhang W, Stanton J-A, Brauning R, Barris WC, Hourlier T, Aken BL, Searle SMJ, Adelson DL, Bian C, Cam GR, Chen Y, Cheng S, DeSilva U, Dixon K, Dong Y, Fan G, Franklin IR, Fu S, Fuentes-Utrilla P, Guan R, Highland MA, Holder ME, Huang G, Ingham AB, Jhangiani SN, Kalra D, Kovar CL, Lee SL, Liu W, Liu X, Lu C, Lv T, Mathew T, McWilliam S, Menzies M, Pan S, Robelin D, Servin B, Townley D, Wang W, Wei B, White SN, Yang X, Ye C, Yue Y, Zeng P, Zhou Q, Hansen JB, Kristiansen K, Gibbs RA, Flicek P, Warkup CC, Jones HE, Oddy VH, Nicholas FW, McEwan JC, Kijas JW, Wang J, Worley KC, Archibald AL, Cockett N, Xu X, Wang W & Dalrymple BP (2014). The sheep genome illuminates biology of the rumen and lipid metabolism. *Science* 344:1168–1173.
- Jolly RD, Arthur DG, Kay GW & Palmer DN (2002). Neuronal ceroid-lipofuscinosis in Borderdale sheep. *New Zealand Veterinary Journal* 50:199–202.
- Jolly RD, Janmaat A, Graydon RJ & Clemett RS (1982). Ceroid-Lipofuscinosis: The ovine model. *Ceroid-Lipofuscinosis (Batten's Disease)*. (ed by D Armstrong, N Koppang & JA Rider) Elsevier Biomedical Press, Amsterdam, pp 218–228.
- Jolly RD, Janmaat A, West DM & Morrison I (1980). Ovine ceroid-lipofuscinosis: a model of Batten's disease. *Neuropathology and Applied Neurobiology* 6:195–209.
- Jolly D, Palmer DN, Koppang N, Hartley WJ, Patterson JS & Riis RC (1994). Canine ceroid-lipofuscinoses: A review and classification. *Journal of Small Animal Practice* 35:299–306.
- Jolly RD, Shimada A, Dopfmer I, Slack PM, Birtles MJ & Palmer DN (1989). Ceroid-lipofuscinosis (Batten's disease): pathogenesis and sequential neuropathological changes in the ovine model. *Neuropathology and Applied Neurobiology* 15:371–383.
- Jolly RD & West DM (1976). Blindness in South Hampshire sheep: a neuronal ceroidlipofuscinosis. *New Zealand Veterinary Journal* 24:123.
- Karageorgos L, Lancaster MJ, Nimmo JS & Hopwood JJ (2011). Gaucher disease in sheep. *Journal of Inherited Metabolic Disease* 34:209–215.
- Katz ML, Coates JR, Cooper JJ, O'Brien DP, Jeong M & Narfström K (2008). Retinal pathology in a

- canine model of late infantile neuronal ceroid lipofuscinosis. *Investigative Ophthalmology & Visual Science* 49:2686–2695.
- Katz ML, Coates JR, Sibigtroth CM, Taylor JD, Carpentier M, Young WM, Wininger FA, Kennedy D, Vuilleminot BR & O'Neill CA (2014). Enzyme replacement therapy attenuates disease progression in a canine model of late-infantile neuronal ceroid lipofuscinosis (CLN2 disease). *Journal of Neuroscience Research* 92:1591–1598.
- Katz ML, Tecedor L, Chen Y, Williamson BG, Lysenko E, Wininger FA, Young WM, Johnson GC, Whiting REH, Coates JR & Davidson BL (2015). AAV gene transfer delays disease onset in a TPP1-deficient canine model of the late infantile form of Batten disease. *Science Translational Medicine* 7:313ra180.
- Kay GW, Palmer DN, Rezaie P & Cooper JD (2006). Activation of non-neuronal cells within the prenatal developing brain of sheep with neuronal ceroid lipofuscinosis. *Brain Pathology* 16:110–116.
- Kemmling A, Wersching H, Berger K, Knecht S, Groden C & Nölte I (2012). Decomposing the Hounsfield unit: Probabilistic segmentation of brain tissue in computed tomography. *Clinical Neuroradiology* 22:79–91.
- Kielar C, Maddox L, Bible E, Pontikis CC, Macauley SL, Griffey MA, Wong M, Sands MS & Cooper JD (2007). Successive neuron loss in the thalamus and cortex in a mouse model of infantile neuronal ceroid lipofuscinosis. *Neurobiology of Disease* 25:150–162.
- Knolle F, Goncalves RP & Morton AJ (2017). Sheep recognize familiar and unfamiliar human faces from two-dimensional images. *Royal Society Open Science* 4:171228.
- Koike M, Nakanishi H, Saftig P, Ezaki J, Isahara K, Ohsawa Y, Schulz-Schaeffer W, Watanabe T, Waguri S, Kametaka S, Shibata M, Yamamoto K, Kominami E, Peters C, von Figura K & Uchiyama Y (2000). Cathepsin D deficiency induces lysosomal storage with ceroid lipofuscin in mouse CNS neurons. *Journal of Neuroscience* 20:6898–6906.
- Kollmann K, Uusi-Rauva K, Scifo E, Tyynelä J, Jalanko A & Bräulke T (2013). Cell biology and function of neuronal ceroid lipofuscinosis-related proteins. *Biochimica et Biophysica Acta* 1832:1866–81.
- Koppang N (1962). Lipodystrophia cerebri hos engelsksettere - en sykdom hos hund av lingnende art som juvenil amaurotisk idioti hos mennesket (Lipodystrophia Cerebri in the English Steer). *Seperatum - 9. Nordiske Veterinærmøde (9th Nordic Veterinary Congress)*. Copenhagen, p 1.3. 1-6.
- Koppang N (1966). Familiäre Glykosphingolipidose des Hundes (juvenile amaurotische Idiotie). *Ergebnisse der allgemeinen Pathologie und pathologischen Anatomie* 47:1–43.
- Kopra O, Vesa J, von Schantz C, Manninen T, Minye H, Fabritius A-L, Rapola J, van Diggelen OP, Saarela J, Jalanko A & Peltonen L (2004). A mouse model for Finnish variant late infantile neuronal ceroid lipofuscinosis, CLN5, reveals neuropathology associated with early aging. *Human Molecular Genetics* 13:2893–2906.
- Kornfeld S (1987). Trafficking of lysosomal enzymes. *Experimental Biology Journal* 77:462–468.
- Kousi M, Lehesjoki A-E & Mole SE (2012). Update of the mutation spectrum and clinical correlations of over 360 mutations in eight genes that underlie the neuronal ceroid lipofuscinoses. *Human Mutation* 33:42–63.
- Kuronen M, Lehesjoki AE, Jalanko A, Cooper JD & Kopra O (2012). Selective spatiotemporal patterns of glial activation and neuron loss in the sensory thalamocortical pathways of neuronal ceroid

- lipofuscinosis 8 mice. *Neurobiology of Disease* 47:444–457.
- Lake BD & Cavanagh NP (1978). Early-juvenile Batten's disease - a recognisable sub-group distinct from other forms of Batten's disease. Analysis of 5 patients. *Journal of the Neurological Sciences* 36:265–271.
- Leinonen H, Keksa-Goldsteine V, Ragauskas S, Kohlmann P, Singh Y, Savchenko E, Puranen J, Malm T, Kalesnykas G, Koistinaho J, Tanila H & Kanninen KM (2017). Retinal degeneration in a mouse model of CLN5 disease is associated with compromised autophagy. *Nature Scientific Reports* 7:1–12.
- Lenroot RK & Giedd JN (2010). Sex differences in the adolescent brain. *Brain and Cognition* 72:46–55.
- Linterman KS, Palmer DN, Kay GW, Barry LA, Mitchell NL, McFarlane RG, Black MA, Sands MS & Hughes SM (2011). Lentiviral-mediated mgene transfer to the sheep brain: implications for gene therapy in Batten disease. *Human Gene Therapy* 22:1011–1020.
- Liu G, Martins IH, Chiorini JA & Davidson BL (2005). Adeno-associated virus type 4 (AAV4) targets ependyma and astrocytes in the subventricular zone and RMS. *Gene Therapy* 12:1503–1508.
- Lobel U, Nickel M, Nestrail I, Sedlacik J, Kohlschutter A & Schulz A (2013). Brain volumetry and clinical scoring in patients with CLN2 disease: A diagnostic tool to monitor disease progression. *European Journal of Paediatric Neurology* 17:S22–S22.
- Low VF, Faull RLM, Bennet L, Gunn AJ & Curtis MA (2013). Neurogenesis and progenitor cell distribution in the subgranular zone and subventricular zone of the adult sheep brain. *Neuroscience* 244:173–187.
- Lyly A, von Schantz C, Heine C, Schmiedt M-L, Sipilä T, Jalanko A & Kytälä A (2009). Novel interactions of CLN5 support molecular networking between Neuronal Ceroid Lipofuscinosis proteins. *BMC Cell Biology* 10:83.
- Martin SB, Dowling ALS & Head E (2011). Therapeutic interventions targeting beta amyloid pathogenesis in an aging dog model. *Current Neuropharmacology* 9:651–661.
- Mayhew IG, Jolly RD, Pickett BT & Slack PM (1985). Ceroid-lipofuscinosis (Batten's disease): Pathogenesis of blindness in the ovine model. *Neuropathology and Applied Neurobiology* 11:273–290.
- Ming G li & Song H (2011). Adult neurogenesis in the mammalian brain: Significant answers and significant questions. *Neuron* 70:687–702.
- Mitchell NL (2016). Longitudinal studies and the development of gene therapy for ovine neuronal ceroid lipofuscinoses. PhD thesis, Lincoln University, Lincoln, New Zealand.
- Mitchell NL, Russell KN, Wellby MP, Wicky HE, Schoderböck L, Barrell GK, Melzer TR, Gray SJ, Hughes SM & Palmer DN (2017). Longitudinal In vivo monitoring demonstrates the efficacy of gene therapy in a sheep model of CLN5 Batten disease. Manuscript in preparation.
- Mitchison HM, Lim MJ & Cooper JD (2004). Selectivity and types of cell death in the neuronal ceroid lipofuscinoses. *Brain Pathology* 14:86–96.
- Mohd Ismail IF (2014). Identification of a novel mutation in the CLN6 gene causing neuronal ceroid lipofuscinosis in South Hampshire sheep. PhD thesis, University of Sydney, Sydney, Australia.
- Mole SE, Michaux G, Codlin S, Wheeler RB, Sharp JD & Cutler DF (2004). CLN6, which is associated with a lysosomal storage disease, is an endoplasmic reticulum protein. *Experimental Cell*

Research 298:399–406.

Mole SE, Williams RE & Goebel HH (2005). Correlations between genotype, ultrastructural morphology and clinical phenotype in the neuronal ceroid lipofuscinoses. *Neurogenetics* 6:107–126.

Mole SE, Williams RE & Goebel HH (Ed by) (2011). *The neuronal ceroid lipofuscinoses (Batten disease)*. Oxford University Press.

Morton AJ & Avanzo L (2011). Executive decision-making in the domestic sheep. *PLoS ONE* 6:e15752.

Morton AJ & Howland DS (2013). Large genetic animal models of Huntington's disease. *Journal of Huntington's Disease* 2:3–19.

Narfström K, Ekesten B, Rosolen SG, Spiess BM, Percicot CL & Ofri R (2002). Guidelines for clinical electroretinography in the dog. *Documenta Ophthalmologica* 105:83–92.

Naso MF, Tomkowicz B, Perry III WL & Strohl WR (2017). Adeno-associated virus (AAV) as a vector for gene therapy. *BioDrugs* 31:317–334.

Nicholas FW (2003). Online Mendelian Inheritance in Animals (OMIA): A comparative knowledgebase of genetic disorders and other familial traits in non-laboratory animals. *Nucleic Acids Research* 31:275–277.

Nijssen PCG, Ceuterick C, van Diggelen OP, Elleder M, Martin J-J, Teepeen JJM, Tyynelä J & Roos RAC (2003). Autosomal dominant adult neuronal ceroid lipofuscinosis: a novel form of NCL with granular osmiophilic deposits without palmitoyl protein thioesterase 1 deficiency. *Brain Pathology* 13:574–581.

Nilsson SE, Knave BG, Persson HE & Lunt T (1973). The morphology of the sheep retina. I. The receptor cells and the pigment epithelium. *Acta Ophthalmologica* 51:599–611.

Nitzsche B, Frey S, Collins LD, Seeger J, Lobsien D, Dreyer A, Kirsten H, Stoffel MH, Fonov VS & Boltze J (2015). A stereotaxic, population-averaged T1w ovine brain atlas including cerebral morphology and tissue volumes. *Frontiers in Neuroanatomy* 9:1–14.

Nosková L, Stránecký V, Hartmannová H, Přistoupilová A, Barešová V, Ivánek R, Hlková H, Jahnová H, Van Der Zee J, Staropoli JF, Sims KB, Tyynelä J, Van Broeckhoven C, Nijssen PCG, Mole SE, Elleder M & Kmoch S (2011). Mutations in DNAJC5, encoding cysteine-string protein alpha, cause autosomal-dominant adult-onset neuronal ceroid lipofuscinosis. *American Journal of Human Genetics* 89:241–252.

Nowak R, Keller M & Lévy F (2011). Mother-young relationships in sheep: A model for a multidisciplinary approach of the study of attachment in mammals. *Journal of Neuroendocrinology* 23:1042–1053.

Nuruddin S, Bruchhage M, Ropstad E, Krogenæs A, Evans NP, Robinson JE, Endestad T, Westlye LT, Madison C & Haraldsen IRH (2013). Effects of peripubertal gonadotropin-releasing hormone agonist on brain development in sheep - a magnetic resonance imaging study. *Psychoneuroendocrinology* 38:1994–2002.

Ohmi K, Greenberg DS, Rajavel KS, Ryazantsev S, Li HH & Neufeld EF (2003). Activated microglia in cortex of mouse models of mucopolysaccharidoses I and IIIB. *Proceedings of the National Academy of Sciences of the United States of America* 100:1902–1907.

Opdam HI, Federico P, Jackson GD, Buchanan J, Abbott DF, Fabinyi GCA, Syngieniotis A, Vosmansky M, Archer JS, Wellard RM & Bellomo R (2002). A sheep model for the study of focal epilepsy

- with concurrent intracranial EEG and functional MRI. *Epilepsia* 43:779–787.
- Ortolano S, Vieitez I, Navarro C & Spuch C (2014). Treatment of lysosomal storage diseases: Recent patents and future strategies. *Recent Patents on Endocrine, Metabolic & Immune Drug Discovery* 8:9–25.
- Oswald MJ (2004). Neuropathogenesis of ovine neuronal ceroid lipofuscinosis. PhD thesis, Lincoln University, Lincoln, New Zealand.
- Oswald MJ, Kay GW & Palmer DN (2001). Changes in GABAergic neuron distribution in situ and in neuron cultures in ovine (OCL6) Batten disease. *European Journal of Paediatric Neurology* 5:135–142.
- Oswald MJ, Palmer DN, Kay GW, Barwell KJ & Cooper JD (2008). Location and connectivity determine GABAergic interneuron survival in the brains of South Hampshire sheep with CLN6 neuronal ceroid lipofuscinosis. *Neurobiology of Disease* 32:50–65.
- Oswald MJ, Palmer DN, Kay GW, Shemilt SJA, Rezaie P & Cooper JD (2005). Glial activation spreads from specific cerebral foci and precedes neurodegeneration in presymptomatic ovine neuronal ceroid lipofuscinosis (CLN6). *Neurobiology of Disease* 20:49–63.
- Overgaard M (2012). Blindsight: Recent and historical controversies on the blindness of blindsight. *Wiley Interdisciplinary Reviews: Cognitive Science* 3:607–614.
- Palmer DN (2015). The relevance of the storage of subunit c of ATP synthase in different forms and models of Batten disease (NCLs). *Biochimica et Biophysica Acta - Molecular Basis of Disease* 1852:2287–2291.
- Palmer DN, Barry LA, Tyynelä J & Cooper JD (2013). NCL disease mechanisms. *Biochimica et Biophysica Acta* 1832:1882–1893.
- Palmer DN, Chen JZ & Mitchell NL (2017). Cross-regulation of CLN5 and CLN6 gene expression in ovine Batten disease models. 21st ESGLD Workshop 14-17 September 2017, Ecully (Lyon), France. Lyon, p 71.
- Palmer DN, Fearnley IM, Walker JE, Hall NA, Lake BD, Wolfe LS, Haltia M, Martinus RD & Jolly RD (1992). Mitochondrial ATP synthase subunit c storage in the ceroid-lipofuscinoses (Batten disease). *American Journal of Medical Genetics* 42:561–567.
- Palmer DN, Martinus D, Cooper SM, Midwinter GG, Reid JC & Jolly RD (1989). Ovine ceroid lipofuscinosis. *The Journal of Biological Chemistry* 264:5736–5740.
- Palmer DN, Neverman NJ, Chen JZ, Chang CT, Houweling PJ, Barry LA, Tammen I, Hughes SM & Mitchell NL (2015). Recent studies of ovine neuronal ceroid lipofuscinoses from BARN, the Batten Animal Research Network. *Biochimica et Biophysica Acta - Molecular Basis of Disease* 1852:2279–2286.
- Palmer DN, Tammen I, Drögemüller C, Johnson GS, Katz ML & Lingaas F (2011). Large animal models. *The Neuronal Ceroid Lipofuscinoses (Batten Disease)*. (ed by SE Mole, RE Williams & HH Goebel) 2nd edn. Oxford University Press, New York, pp 284–320.
- Pardo CA, Rabin BA, Palmer DN & Price DL (1994). Accumulation of the adenosine triphosphate synthase subunit C in the mnd mutant mouse. A model for neuronal ceroid lipofuscinosis. *American Journal of Pathology* 144:829–835.
- Partanen S, Haapanen A, Kielar C, Pontikis C, Alexander N, Inkinen T, Saftig P, Gillingwater TH, Cooper JD & Tyynelä J (2008). Synaptic changes in the thalamocortical system of cathepsin D-

- deficient mice: a model of human congenital neuronal ceroid-lipofuscinosis. *Journal of Neuropathology and Experimental Neurology* 67:16–29.
- Pham DL, Xu C & Prince JL (2000). Current methods in medical image segmentation. *Annual Review of Biomedical Engineering* 2:315–337.
- Phaneuf D, Wakamatsu N, Huang JQ, Borowski A, Peterson AC, Fortunato SR, Ritter G, Igdoura SA, Morales CR, Benoit G, Akerman BR, Leclerc D, Hanai N, Marth JD, Trasler JM & Gravel RA (1996). Dramatically different phenotypes in mouse models of human Tay-Sachs and Sandhoff diseases. *Human Molecular Genetics* 5:1–14.
- Pinnapureddy AR, Stayner C, McEwan J, Baddeley O, Forman J & Eccles MR (2015). Large animal models of rare genetic disorders: sheep as phenotypically relevant models of human genetic disease. *Orphanet Journal of Rare Diseases* 10:107.
- Pontikis CC, Cella C V, Parihar N, Lim MJ, Chakrabarti S, Mitchison HM, Mobley WC, Rezaie P, Pearce DA & Cooper JD (2004). Late onset neurodegeneration in the *Cln3*^{-/-} mouse model of juvenile neuronal ceroid lipofuscinosis is preceded by low level glial activation. *Brain Research* 1023:231–242.
- Pöppel E, Held R & Frost D (1973). Residual visual function after brain wounds involving the central visual pathways in man. *Nature* 243:295–296.
- Rider JA & Rider DL (1988). Batten disease: Past, present, and future. *American Journal of Medical Genetics Supplement* 5:21–26.
- Roth JA & Tuggle CK (2015). Livestock models in translational medicine. *Institute for Laboratory Animal Research Journal* 56:1–6.
- Sands MS & Davidson BL (2006). Gene therapy for lysosomal storage diseases. *Molecular Therapy* 13:839–849.
- Santavuori P, Rapola J, Raininko R, Autti T, Lappi M, Nuutila A, Launes J & Sainio K (1993). Early juvenile neuronal ceroid-lipofuscinosis or variant Jansky-Bielschowsky disease: Diagnostic criteria and nomenclature. *Journal of Inherited Metabolic Disease* 16:230–232.
- Santavuori P, Rapola J, Sainio K & Raitta C (1982). A variant of Jansky-Bielschowsky disease. *Neuropediatrics* 13:135–141.
- Savukoski M, Kestilä M, Williams R, Järvelä I, Sharp J, Harris J, Santavuori P, Gardiner M & Peltonen L (1994). Defined chromosomal assignment of *CLN5* demonstrates that at least four genetic loci are involved in the pathogenesis of human ceroid lipofuscinoses. *American Journal of Human Genetics* 55:695–701.
- Savukoski M, Klockars T, Holmberg V, Santavuori P, Lander ES & Peltonen L (1998). *CLN5*, a novel gene encoding a putative transmembrane protein mutated in Finnish variant late infantile neuronal ceroid lipofuscinosis. *Nature Genetics* 19:286–288.
- Sawiak SJ, Perumal SR, Rudiger SR, Matthews L, Mitchell NL, McLaughlan CJ, Bawden CS, Palmer DN, Kuchel T & Morton AJ (2015). Rapid and progressive regional brain atrophy in *CLN6* Batten disease affected sheep measured with longitudinal magnetic resonance imaging. *PLoS ONE* 10:e0132331.
- von Schantz C, Kielar C, Hansen SN, Pontikis CC, Alexander NA, Kopra O, Jalanko A & Cooper JD (2009). Progressive thalamocortical neuron loss in *Cln5* deficient mice: distinct effects in Finnish variant late infantile NCL. *Neurobiology of Aging* 34:308–319.

- Scheerlinck JPY, Snibson KJ, Bowles VM & Sutton P (2008). Biomedical applications of sheep models: from asthma to vaccines. *Trends in Biotechnology* 26:259–266.
- Schmiedt M-L, Bessa C, Heine C, Ribeiro MG, Jalanko A & Kyttälä A (2010). The neuronal ceroid lipofuscinosis protein CLN5: new insights into cellular maturation, transport, and consequences of mutations. *Human Mutation* 31:356–365.
- Schmiedt M-L, Blom T, Blom T, Kopra O, Wong A, von Schantz-Fant C, Ikonen E, Kuronen M, Jauhainen M, Cooper JD & Jalanko A (2012). Cln5-deficiency in mice leads to microglial activation, defective myelination and changes in lipid metabolism. *Neurobiology of Disease* 46:19–29.
- Schochet SS, Font RL & Morris HH (1980). Jansky-Bielschowsky form of neuronal ceroid lipofuscinosis. Ocular pathology of the Batten-Vogt syndrome. *Clinicopathologic Case Reports* 98:1083–1088.
- Schulz A, Specchio N, Gissen P, De los Reyes E, Williams RE, Cahan H, Slasor P & Jacoby D (2016). Intracerebroventricular cerliponase alfa (BMN 190) in children with CLN2 disease: results from a phase 1/2, open-label, dose-escalation study. *Journal of Inherited Metabolic Disease* 39:s51.
- Seigel GM, Lotery A, Kummer A, Bernard DJ, Greene NDE, Turmaine M, Derksen T, Nussbaum RL, Davidson B, Wagner J & Mitchison HM (2002). Retinal pathology and function in a Cln3 knockout mouse model of juvenile neuronal ceroid lipofuscinosis (Batten disease). *Molecular and Cellular Neuroscience* 19:515–527.
- Sgouros S, Hockley AD, Goldin JH, Wake MJ & Natarajan K (1999). Intracranial volume change in childhood. *Journal of Neurosurgery* 91:610–616.
- Sharp JD, Wheeler RB, Lake BD, Savukoski M, Järvelä IE, Peltonen L, Gardiner RM & Williams RE (1997). Loci for classical and a variant late infantile neuronal ceroid lipofuscinosis map to chromosomes 11p15 and 15q21-23. *Human Molecular Genetics* 6:591–595.
- Sharp JD, Wheeler RB, Parker KA, Gardiner RM, Williams RE & Mole SE (2003). Spectrum of CLN6 mutations in variant late infantile neuronal ceroid lipofuscinosis. *Human Mutation* 22:35–42.
- Siintola E, Partanen S, Strömme P, Haapanen A, Haltia M, Maehlen J, Lehesjoki A-E & Tyynelä J (2006). Cathepsin D deficiency underlies congenital human neuronal ceroid-lipofuscinosis. *Brain* 129:1438–1445.
- Sleat DE, Ding L, Wang S, Zhao C, Wang Y, Xin W, Zheng H, Moore DF, Sims KB & Lobel P (2009). Mass spectrometry-based protein profiling to determine the cause of lysosomal storage diseases of unknown etiology. *Molecular & Cellular Proteomics* 8:1708–1718.
- Sleat DE, Zheng H & Lobel P (2007). The human urine mannose 6-phosphate glycoproteome. *Biochimica et Biophysica Acta - Proteins and Proteomics* 1774:368–372.
- Smith KR, Dahl H-HM, Canafoglia L, Andermann E, Damiano J, Morbin M, Bruni AC, Giaccone G, Cossette P, Saftig P, Grötzinger J, Schwake M, Andermann F, Staropoli JF, Sims KB, Mole SE, Franceschetti S, Alexander NA, Cooper JD, Chapman HA, Carpenter S, Berkovic SF & Bahlo M (2013). Cathepsin F mutations cause Type B Kufs disease, an adult-onset neuronal ceroid lipofuscinosis. *Human Molecular Genetics* 22:1417–1423.
- Smith KR, Damiano J, Franceschetti S, Carpenter S, Canafoglia L, Morbin M, Rossi G, Pareyson D, Mole SE, Staropoli JF, Sims KB, Lewis J, Lin W-L, Dickson DW, Dahl H-H, Bahlo M & Berkovic SF (2012). Strikingly different clinicopathological phenotypes determined by progranulin-mutation dosage. *American Journal of Human Genetics* 90:1102–1107.

- Sofroniew M V (2005). Reactive astrocytes in neural repair and protection. *The Neuroscientist* 11:400–407.
- Sofroniew M V & Vinters H V (2010). Astrocytes: biology and pathology. *Acta Neuropathologica* 119:7–35.
- Sondhi D, Scott EC, Chen A, Hackett NR, Wong AMS, Kubiak A, Nelvagal HR, Pearse Y, Cotman SL, Cooper JD & Crystal RG (2014). Partial correction of the CNS lysosomal storage defect in a mouse model of juvenile neuronal ceroid lipofuscinosis by neonatal CNS administration of an adeno-associated virus serotype rh.10 vector expressing the human CLN3 gene. *Human Gene Therapy* 25:223–239.
- Staropoli JF, Karaa A, Lim ET, Kirby A, Elbalalesy N, Romansky SG, Leydiker KB, Coppel SH, Barone R, Xin W, MacDonald ME, Abdenur JE, Daly MJ, Sims KB & Cotman SL (2012). A homozygous mutation in KCTD7 links neuronal ceroid lipofuscinosis to the ubiquitin-proteasome system. *American Journal of Human Genetics* 91:202–208.
- Staudacher A, Oevermann A, Stoffel MH & Gorgas D (2014). Validation of a magnetic resonance imaging guided stereotactic access to the ovine brainstem. *BMC Veterinary Research*.
- Sullivan GM & Feinn R (2012). Using effect size—or why the P value is not enough. *Journal of Graduate Medical Education* 4:279–282.
- Tammen I, Cook RW, Nicholas FW & Raadsma HW (2001). Neuronal ceroid lipofuscinosis in Australian Merino sheep: a new animal model. *European Journal of Paediatric Neurology* 5 Suppl. A:37–41.
- Tammen I, Houweling PJ, Frugier T, Mitchell NL, Kay GW, Cavanagh JAL, Cook RW, Raadsma HW & Palmer DN (2006). A missense mutation (c.184C>T) in ovine CLN6 causes neuronal ceroid lipofuscinosis in Merino sheep whereas affected South Hampshire sheep have reduced levels of CLN6 mRNA. *Biochimica et Biophysica Acta* 1762:898–905.
- Tate AJ, Fischer H, Leigh AE & Kendrick KM (2006). Behavioural and neurophysiological evidence for face identity and face emotion processing in animals. *Philosophical Transactions of the Royal Society B: Biological Sciences* 361:2155–2172.
- Teixeira CA, Espinola J, Huo L, Kohlschütter J, Persaud Sawin D-A, Minassian B, Bessa CJP, Guimarães A, Stephan DA, Sá Miranda MC, MacDonald ME, Ribeiro MG & Boustany R-MN (2003). Novel mutations in the CLN6 gene causing a variant late infantile neuronal ceroid lipofuscinosis. *Human Mutation* 21:502–508.
- Thelen M, Fehr S, Schweizer M, Bräulke T & Galliciotti G (2012). High expression of disease-related Cln6 in the cerebral cortex, purkinje cells, dentate gyrus, and hippocampal ca1 neurons. *Journal of Neuroscience Research* 90:568–574.
- Torres PA, Zeng BJ, Porter BF, Alroy J, Horak F, Horak J & Kolodny EH (2010). Tay-Sachs disease in Jacob sheep. *Molecular Genetics and Metabolism* 101:357–363.
- Tu Z, Yang W, Yan S, Guo X & Li X-J (2015). CRISPR/Cas9: a powerful genetic engineering tool for establishing large animal models of neurodegenerative diseases. *Molecular Neurodegeneration* 10:35.
- Tyynelä J, Cooper JD, Khan MN, Shemilt SJA & Haltia M (2004). Hippocampal pathology in the human neuronal ceroid-lipofuscinoses: distinct patterns of storage deposition, neurodegeneration and glial activation. *Brain Pathology* 14:349–357.
- Tyynelä J, Palmer DN, Baumann M & Haltia M (1993). Storage of saposins A and D in infantile

- neuronal ceroid-lipofuscinosis. *Federation of European Biochemical Societies Letters* 330:8–12.
- Tyynelä J, Suopanki J, Santavuori P, Baumann M & Haltia M (1997). Variant late infantile neuronal ceroid-lipofuscinosis: Pathology and biochemistry. *Journal of Neuropathology and Experimental Neurology* 56:369–375.
- Valavanis A, Friede RL, Schubinger O & Hayek J (1980). Computed tomography in neuronal ceroid lipofuscinosis. *Neoradiology* 19:35–38.
- Vesa J, Chin MH, Oelgeschläger K, Isosomppi J, DellAngelica EC, Jalanko A & Peltonen L (2002). Neuronal ceroid lipofuscinoses are connected at molecular level: interaction of CLN5 protein with CLN2 and CLN3. *Molecular Biology of the Cell* 13:2410–2420.
- Vuilleminot BR, Katz ML, Coates JR, Kennedy D, Tiger P, Kanazono S, Lobel P, Sohar I, Xu S, Cahayag R, Keve S, Koren E, Bunting S, Tsuruda LS & O'Neill CA (2011). Intrathecal tripeptidyl-peptidase 1 reduces lysosomal storage in a canine model of late infantile neuronal ceroid lipofuscinosis. *Molecular Genetics and Metabolism* 104:325–337.
- Wada R, Tiffet CJ & Proia RL (2000). Microglial activation precedes acute neurodegeneration in Sandhoff disease and is suppressed by bone marrow transplantation. *Proceedings of the National Academy of Sciences of the United States of America* 97:10954–10959.
- Warrier V, Vieira M & Mole SE (2013). Genetic basis and phenotypic correlations of the neuronal ceroid lipofuscinoses. *Biochimica et Biophysica Acta* 1832:1827–1830.
- Weimer JM, Custer AW, Benedict JW, Alexander NA, Kingsley E, Federoff HJ, Cooper JD & Pearce DA (2006). Visual deficits in a mouse model of Batten disease are the result of optic nerve degeneration and loss of dorsal lateral geniculate thalamic neurons. *Neurobiology of Disease* 22:284–293.
- Weiskrantz BL, Warrington EK, Sanders MD & Marshall J (1974). Visual capacity in the hemianopic field following a restricted occipital ablation. *Brain* 97:709–728.
- Weleber RG (1998). The dystrophic retina in multisystem disorders: the electroretinogram in neuronal ceroid lipofuscinoses. *Eye* 12:580–590.
- Weleber RG, Gupta N, Trzuppek KM, Wepner MS, Kurz DE & Milam AH (2004). Electroretinographic and clinicopathologic correlations of retinal dysfunction in infantile neuronal ceroid lipofuscinosis (infantile Batten disease). *Molecular Genetics and Metabolism* 83:128–137.
- Wheeler RB, Sharp JD, Schultz RA, Joslin JM, Williams RE & Mole SE (2002). The gene mutated in variant late-infantile neuronal ceroid lipofuscinosis (CLN6) and in *nclf* mutant mice encodes a novel predicted transmembrane protein. *American Journal of Human Genetics* 70:537–542.
- Whitelaw CBA, Sheets TP, Lillico SG & Telugu BP (2016). Engineering large animal models of human disease. *Journal of Pathology* 238:247–256.
- Whiting REH, Narfström K, Yao G, Pearce JW, Coates JR, Castaner LJ, Jensen C a, Dougherty BN, Vuilleminot BR, Kennedy D, O'Neill C a & Katz ML (2014). Enzyme replacement therapy delays pupillary light reflex deficits in a canine model of late infantile neuronal ceroid lipofuscinosis. *Experimental Eye Research* 125:164–172.
- Whiting REH, Narfström K, Yao G, Pearce JW, Coates JR, Castaner LJ & Katz ML (2013). Pupillary light reflex deficits in a canine model of late infantile neuronal ceroid lipofuscinosis. *Experimental Eye Research* 116:402–410.
- Whiting REH, Pearce JW, Castaner LJ, Jensen C a, Katz RJ, Gilliam DH & Katz ML (2015). Multifocal

- retinopathy in Dachshunds with CLN2 neuronal ceroid lipofuscinosis. *Experimental Eye Research* 134:123–132.
- Williams RE, Goebel HH, Mole SE, Boustany R-M, Elleder M, Kohlschütter A, Mink JW, Niezen-de Boer R & Simonati A (2011). NCL nomenclature and classification. *The neuronal ceroid lipofuscinoses (Batten disease)*. (ed by SE Mole, RE Williams & HH Goebel) 2nd edn. Oxford University Press, New York, pp 20–23.
- Williams RS, Lott IT, Ferrante RJ & Caviness VS (1977). The cellular pathology of neuronal ceroid-lipofuscinosis. A golgi-electronmicroscopic study. *Archives of Neurology* 34:298–305.
- Williams RE & Mole SE (2012). New nomenclature and classification scheme for the neuronal ceroid lipofuscinoses. *Neurology* 79:183–191.
- Winner B, Kohl Z & Gage FH (2011). Neurodegenerative disease and adult neurogenesis. *European Journal of Neuroscience* 33:1139–1151.
- Woods PR, Walker MA, Weir VA, Storts RW, Menzies C & Shelton M (1993). Computed tomography of rambouillet sheep affected with neuronal ceroid lipofuscinoses. *Veterinary Radiology & Ultrasound* 34:259–262.
- Worgall S, Sondhi D, Hackett NR, Kosofsky B, Kekatpure M V, Neyzi N, Dyke JP, Ballon D, Heier L, Greenwald BM, Christos P, Mazumdar M, Souweidane MM, Kaplitt MG & Crystal RG (2008). Treatment of late infantile neuronal ceroid lipofuscinosis by CNS administration of a serotype 2 adeno-associated virus expressing CLN2 cDNA. *Human Gene Therapy* 19:463–474.
- van der Worp HB, Howells DW, Sena ES, Porritt MJ, Rewell S, O’Collins V & Macleod MR (2010). Can animal models of disease reliably inform human studies. *PLoS Medicine* 7:e1000245.
- Zahs KR & Ashe KH (2010). “Too much good news” - are Alzheimer mouse models trying to tell us how to prevent, not cure, Alzheimer’s disease? *Trends in Neurosciences* 33:381–389.